

Technical Support Center: Optimizing Patient Positioning in Cardio-SPECT

Author: BenchChem Technical Support Team. **Date:** December 2025

Compound of Interest

Compound Name: *Cardio-Spect*

Cat. No.: *B570751*

[Get Quote](#)

This technical support center provides troubleshooting guides and frequently asked questions (FAQs) to assist researchers, scientists, and drug development professionals in minimizing **Cardio-SPECT** artifacts through best practices in patient positioning.

Frequently Asked Questions (FAQs)

Q1: What are the most common types of artifacts in **Cardio-SPECT** imaging related to patient positioning?

A1: The most prevalent patient-positioning-related artifacts in SPECT myocardial perfusion imaging are soft tissue attenuation and patient motion.^{[1][2][3]} Soft tissue attenuation occurs when photons from the radiotracer are blocked or scattered by overlying tissues like the breast or diaphragm, which can mimic perfusion defects.^[3] Patient motion during image acquisition, including gradual movement, respiratory motion, or sudden shifts, can lead to misregistration of data and result in blurry images or artificial defects.^{[1][4]}

Q2: How does patient comfort influence image quality?

A2: Patient comfort is a critical factor in preventing motion artifacts.^{[1][5]} An uncomfortable patient is more likely to move during the lengthy scan, leading to significant image degradation.^[5] Ensuring the patient is in a stable and comfortable position, with adequate support, is a primary step in acquiring high-quality, motion-free images.^{[1][5]}

Q3: What is the correct arm positioning for a **Cardio-SPECT** scan?

A3: The standard and recommended position for the patient's arms during a **Cardio-SPECT** scan is above their head.[1][5] This positioning helps to move arm tissue away from the chest, reducing its potential for causing attenuation artifacts.[1] It is crucial that this arm position is consistent for both rest and stress imaging to ensure accurate comparison.[1] Imaging with the left arm down by the patient's side can lead to artifacts in the lateral myocardial wall.[1]

Q4: When should different patient positions like supine, prone, or upright be used?

A4: While supine is the traditional imaging position, utilizing alternative positions can be a powerful strategy to mitigate artifacts.[1][2] Prone imaging is particularly effective for reducing attenuation artifacts from the diaphragm and breast tissue, especially in the inferior and anterior walls.[2][6] Upright imaging, available on some systems, can enhance patient comfort, thereby reducing motion artifacts, and may also help in mitigating shifting breast artifacts.[1] The choice of position may also depend on the specific SPECT camera technology being used. [7]

Q5: Can patient positioning affect quantitative SPECT results?

A5: Yes, patient positioning can have a significant impact on quantitative SPECT analysis. Studies have shown that imaging in an upright or sitting position can result in smaller left ventricular volumes compared to the supine position.[8] Furthermore, using a normal database created from supine scans for interpreting images acquired in a different position (e.g., sitting) can lead to inaccuracies in perfusion defect scores.[7][8] Therefore, it is crucial to use position-specific normal databases for quantitative analysis.[8]

Troubleshooting Guide

This guide addresses specific issues that may arise during **Cardio-SPECT** experiments due to patient positioning.

| Issue/Artifact | Potential Cause (Patient Positioning-Related) | Recommended Action(s) |
|----------------------------------------|-----------------------------------------------------------------|-------------------------------------------------------------------------------------------------------------------------------------------------------------------------------------------------------------------------------------------------------------------------------------------------------------------------------------------------------------|
| Inferior Wall Defect | Attenuation from the diaphragm (subdiaphragmatic tissue).[2][6] | <ol style="list-style-type: none">1. Repeat the scan with the patient in the prone position.[2][6] 2. If pharmacologic stress was used, consider waiting longer for radiotracer clearance from the liver and gut.[3]3. Review raw data for significant extracardiac activity. [5][6] |
| Anterior Wall Defect | Attenuation from breast tissue (in female patients).[6] | <ol style="list-style-type: none">1. Repeat the scan with the patient in the prone position to alter the breast-to-heart positioning.[6]2. Ensure consistent breast positioning between rest and stress scans. [5] |
| Lateral Wall Defect | Attenuation from the patient's left arm. | <ol style="list-style-type: none">1. Confirm that the patient's arms were positioned above their head during the scan.[1]2. If not, re-acquire the images with correct arm positioning. |
| Blurry Images or Opposing Wall Defects | Patient motion during the acquisition.[1][4] | <ol style="list-style-type: none">1. Review the raw cinematic data to visually detect motion.[6] 2. If motion is detected, consider using motion correction software.[1]3. If motion is severe, it is best to re-acquire the scan after ensuring the patient is comfortable and understands the need to remain still.[1][9] |
| Misalignment on SPECT/CT | Patient movement between the CT (attenuation correction) and | <ol style="list-style-type: none">1. Instruct the patient to remain as still as possible between the |

| | | |
|----------------------------|-----------------------------------------------------------------------------|------------------------------------------------------------------------------------------------------------------------------------------------------------------|
| | SPECT scans. | two acquisitions.[10] 2. Use software to re-register the emission and transmission data before reconstruction.[10] |
| Artifacts with CZT Cameras | Heart not positioned in the center of the quality field of view (QFOV).[11] | 1. Carefully position the patient to ensure their heart is centered in the QFOV.[11] 2. Even minor off-center positioning (5-20 mm) can introduce artifacts.[11] |

Experimental Protocols

Protocol 1: Prone Imaging for Artifact Mitigation

This protocol describes the steps for acquiring an additional scan in the prone position to clarify suspected attenuation artifacts.

Objective: To differentiate true perfusion defects from attenuation artifacts, particularly in the inferior and anterior myocardial walls.

Methodology:

- **Initial Acquisition:** Perform the standard stress and/or rest SPECT acquisition with the patient in the supine position.
- **Image Review:** Review the reconstructed supine images. If a fixed defect is observed in a region prone to attenuation (e.g., inferior, anterior wall), proceed with prone imaging.
- **Patient Repositioning:** Carefully assist the patient in moving from the supine to the prone position on the imaging table. Ensure the patient is as comfortable as possible to minimize motion. Use pillows or supports as needed.
- **Prone Acquisition:** Re-acquire the scan (stress or rest, corresponding to the scan with the suspected artifact) without reinjecting the radiotracer. The acquisition parameters should be identical to the supine scan.

- Image Analysis: Process the prone images and compare them with the supine images. An artifact is likely if the defect observed in the supine images is resolved or significantly reduced in the prone images.[3][6]

Protocol 2: Visual and Software-Based Motion Detection and Correction

This protocol outlines the procedure for identifying and addressing patient motion.

Objective: To detect and correct for artifacts caused by patient motion during image acquisition.

Methodology:

- Cinematic Review: After each acquisition (before the patient leaves the imaging lab), review the raw projection data in a cinematic display.[6] Watch for any sudden jumps or gradual drifts in the position of the heart, which indicate patient motion.[4]
- Sinogram/Linogram Analysis: Display the sinogram or linogram of the acquisition data. Vertical discontinuities or "breaks" in the sinogram are indicative of axial (up-and-down) patient motion.
- Motion Correction Software: If motion is detected, process the data using the available motion correction software.[1] Most commercial systems have algorithms that can re-align the projection images.
- Evaluate Corrected Images: Review the images reconstructed after motion correction. Compare them to the uncorrected images to determine if the artifact has been adequately resolved. Note that motion correction can sometimes degrade image quality.[1]
- Re-acquisition: If the motion is severe and cannot be adequately corrected by software, the best course of action is to re-acquire the scan.[1][9] Ensure the patient is comfortable and reiterate the importance of remaining still before beginning the new scan.[1]

Visual Guides

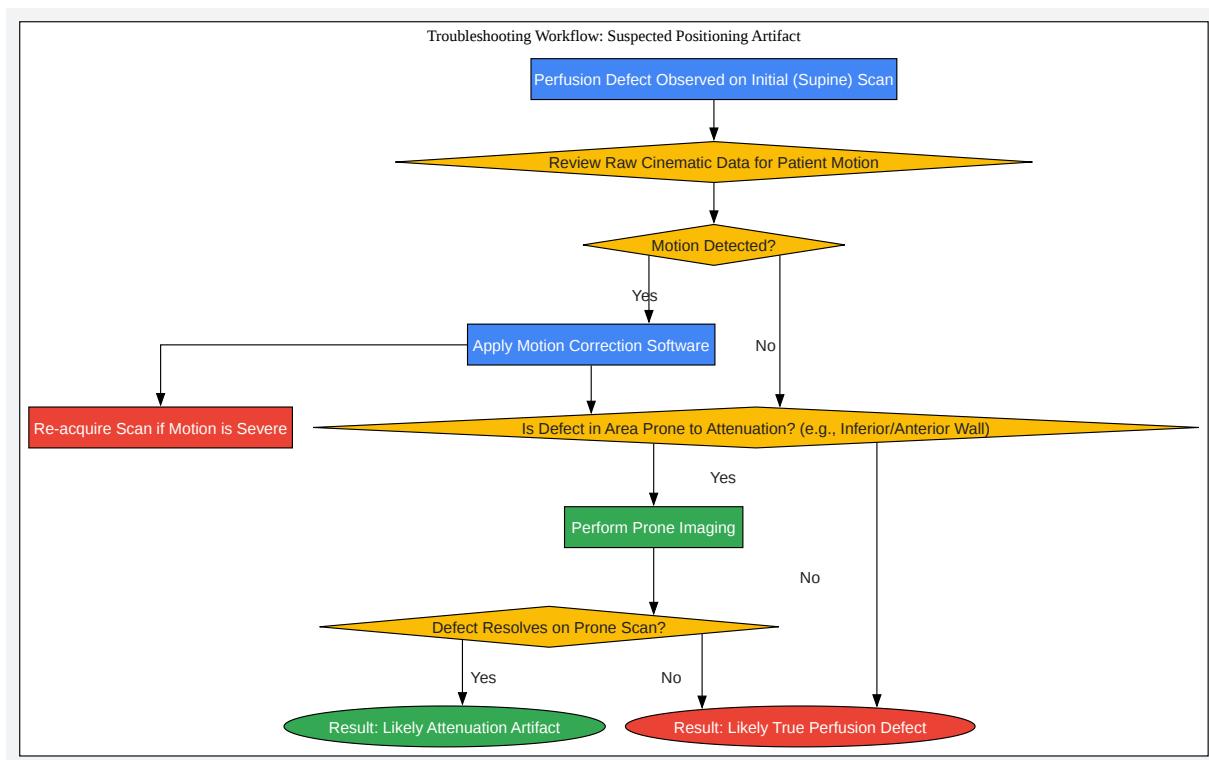

[Click to download full resolution via product page](#)

Caption: Troubleshooting workflow for positioning artifacts.



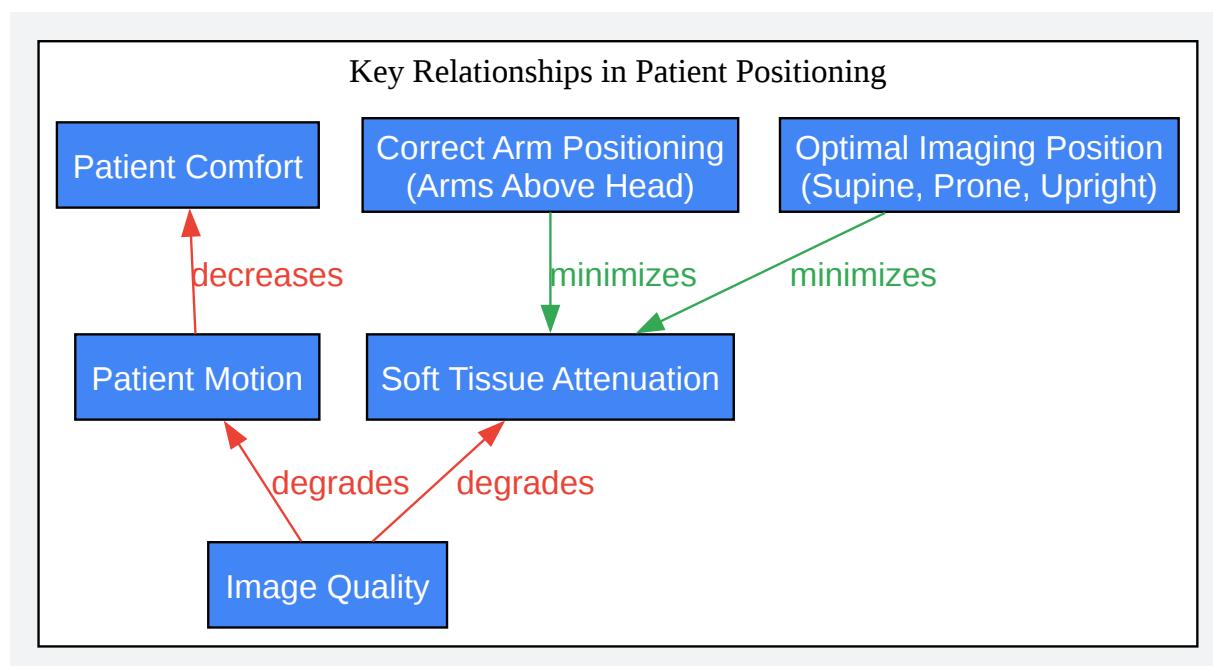

[Click to download full resolution via product page](#)

Caption: Factors influencing **Cardio-SPECT** image quality.

Need Custom Synthesis?

BenchChem offers custom synthesis for rare earth carbides and specific isotopic labeling.

Email: info@benchchem.com or [Request Quote Online](#).

References

- 1. Recognizing and preventing artifacts with SPECT and PET imaging | Radiology Key [radiologykey.com]
- 2. How to detect and avoid myocardial perfusion SPECT artifacts - PubMed [pubmed.ncbi.nlm.nih.gov]
- 3. UpToDate 2018 [sniv3r2.github.io]
- 4. A quantitative assessment of patient motion and its effect on myocardial perfusion SPECT images - PubMed [pubmed.ncbi.nlm.nih.gov]
- 5. google.com [google.com]

- 6. med.emory.edu [med.emory.edu]
- 7. researchgate.net [researchgate.net]
- 8. Effect of patient positioning on the evaluation of myocardial perfusion SPECT - PubMed [pubmed.ncbi.nlm.nih.gov]
- 9. m.youtube.com [m.youtube.com]
- 10. asnc.org [asnc.org]
- 11. Importance of correct patient positioning in myocardial perfusion SPECT when using a CZT camera - PubMed [pubmed.ncbi.nlm.nih.gov]
- To cite this document: BenchChem. [Technical Support Center: Optimizing Patient Positioning in Cardio-SPECT]. BenchChem, [2025]. [Online PDF]. Available at: [<https://www.benchchem.com/product/b570751#best-practices-for-patient-positioning-to-avoid-cardio-spect-artifacts>]

Disclaimer & Data Validity:

The information provided in this document is for Research Use Only (RUO) and is strictly not intended for diagnostic or therapeutic procedures. While BenchChem strives to provide accurate protocols, we make no warranties, express or implied, regarding the fitness of this product for every specific experimental setup.

Technical Support: The protocols provided are for reference purposes. Unsure if this reagent suits your experiment? [[Contact our Ph.D. Support Team for a compatibility check](#)]

Need Industrial/Bulk Grade? [Request Custom Synthesis Quote](#)

BenchChem

Our mission is to be the trusted global source of essential and advanced chemicals, empowering scientists and researchers to drive progress in science and industry.

Contact

Address: 3281 E Guasti Rd
Ontario, CA 91761, United States
Phone: (601) 213-4426
Email: info@benchchem.com