

# Assessing Tumor Vascularity: A Comparative Guide to Levovist-Enhanced Ultrasound

**Author:** BenchChem Technical Support Team. **Date:** December 2025

## Compound of Interest

Compound Name: *Levovist*

Cat. No.: B238291

[Get Quote](#)

For researchers, scientists, and drug development professionals, the accurate assessment of tumor vascularity is a critical component of preclinical and clinical research. It provides insights into tumor angiogenesis, a key hallmark of cancer, and serves as a valuable biomarker for evaluating the efficacy of anti-angiogenic therapies. This guide offers a comprehensive comparison of **Levovist**-enhanced ultrasound with other imaging modalities for the assessment of tumor vascularity, supported by experimental data and detailed protocols.

**Levovist®** (SH U 508A), a first-generation ultrasound contrast agent, enhances the backscatter of ultrasound waves, enabling the visualization and quantification of blood flow in tissues. Its use in contrast-enhanced ultrasound (CEUS) has been validated in numerous studies for the assessment of tumor vascularity. This guide will delve into the performance of **Levovist**-enhanced ultrasound and compare it with alternative methods, including other contrast agents and non-contrast Doppler techniques.

## Quantitative Performance Comparison

The following tables summarize the quantitative data from various studies, comparing the performance of **Levovist**-enhanced ultrasound with other techniques in assessing tumor vascularity.

Technique	Tumor Type	Key Performance Metric	Levovist Result	Comparator Result	Reference
Levovist-enhanced Ultrasound vs. Color/Power Doppler US (CDUS)	Hepatocellular Carcinoma (HCC) - hypo/isoechoic nodules	Detection Rate of Tumor Vessels	97%	Lower than Levovist	[1]
Levovist-enhanced Ultrasound vs. Color/Power Doppler US (CDUS)	Hepatocellular Carcinoma (HCC) - hyperechoic nodules	Detection Rate of Tumor Vessels	70%	Similar to Levovist	[1]
Levovist-enhanced Ultrasound vs. Dynamic CT	Hepatocellular Carcinoma (HCC) - hypo/isoechoic nodules	Assessment of Tumor Vessels	Equal to Dynamic CT	Equal to Levovist	[1]
Levovist-enhanced Ultrasound vs. SonoVue-enhanced Ultrasound	Hepatocellular Carcinoma (HCC)	Demarcation in Late Phase (Sensitivity)	98%	89% (p < 0.05)	[2][3]
Levovist-enhanced Ultrasound vs. SonoVue-enhanced Ultrasound	Hepatocellular Carcinoma (HCC)	Technical Sufficiency	92%	98% (n.s.)	[2][3]

---

Levodist-enhanced Power	Arthritic Rabbit Knee (Synovial Vascularity)	Mean Color Pixel Area (mm <sup>2</sup> )	16.42	4.37 (p < 0.05)	[4]
Levodist-enhanced Color Doppler vs. Unenhanced Color Doppler	Liver Neoplasms	Visualization of Tumor Vascularity	Enhanced visualization, revealing patterns not seen in non-contrast imaging	Limited visualization of tumor vascularity	[5]

---

## Experimental Protocols

Detailed methodologies are crucial for the replication and validation of experimental findings. Below are summaries of experimental protocols employed in studies evaluating **Levodist**-enhanced ultrasound.

### Protocol 1: Assessment of Hepatocellular Carcinoma (HCC) Vascularity

- Objective: To compare the detection rate of tumor vessels and vascularity in HCC using **Levodist**-enhanced ultrasound, conventional color/power Doppler ultrasound (CDUS), and dynamic CT.[1]
- Patient Cohort: 61 patients with 90 HCC nodules (72 hypo/isoechoic, 18 hyperechoic).[1]
- **Levodist** Administration: Intravenous administration of **Levodist**.
- Ultrasound Imaging:
  - Early Vascular Phase (up to 40 seconds post-injection): Continuous transmission to observe tumor vessels.[1]

- Late Vascular Phase (40 to ~120 seconds post-injection): Intermittent transmission (intervals of 2-3 seconds) to assess vascularity.[\[1\]](#)
- Data Analysis: The detection rate of tumor vessels and the enhancement patterns (hyper-enhancement, iso-enhancement, hypo-enhancement) were evaluated and compared across the different imaging modalities.[\[1\]](#)

## Protocol 2: Comparison of Levovist and SonoVue in HCC Characterization

- Objective: To compare the capability of **Levovist** and SonoVue in diagnosing HCC.[\[2\]](#)[\[3\]](#)
- Patient Cohort: 65 patients with histologically proven HCC.[\[2\]](#)[\[3\]](#)
- **Levovist** Protocol:
  - Administration: 2.5 g **Levovist** injected intravenously.[\[2\]](#)[\[3\]](#)
  - Imaging: After a delay of at least 2.5 minutes without scanning, the liver was examined with three different scans using "high-MI" pulse-inversion sonography.[\[2\]](#)[\[3\]](#)
- SonoVue Protocol:
  - Administration: 2.4 ml SonoVue injected intravenously.[\[2\]](#)[\[3\]](#)
  - Imaging: The liver was examined continuously for up to three minutes using "low MI"-pulse inversion sonography.[\[2\]](#)[\[3\]](#)
- Data Analysis: Technical sufficiency, contrast-enhancement in the arterial phase, and demarcation of the lesion in the late phase were compared between the two contrast agents.[\[2\]](#)[\[3\]](#)

## Visualizing Methodologies

To further clarify the experimental workflows, the following diagrams are provided.



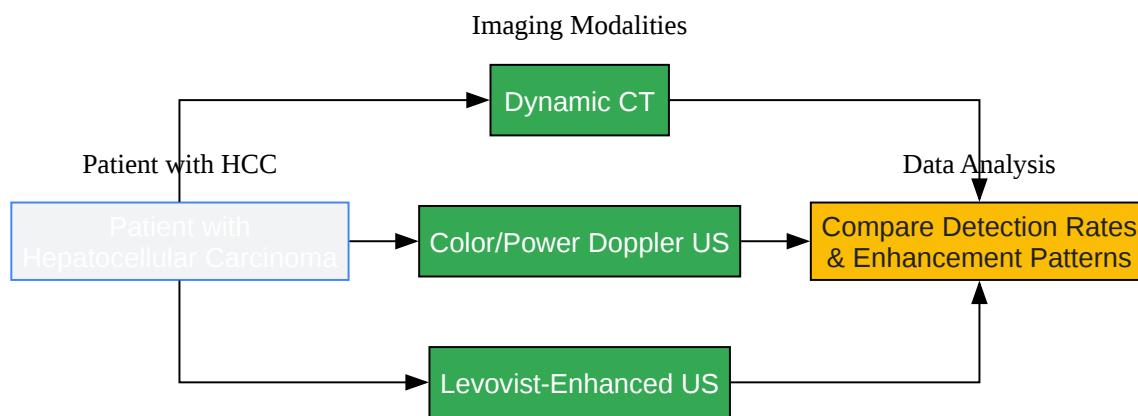

[Click to download full resolution via product page](#)

Workflow for comparing imaging modalities in HCC.



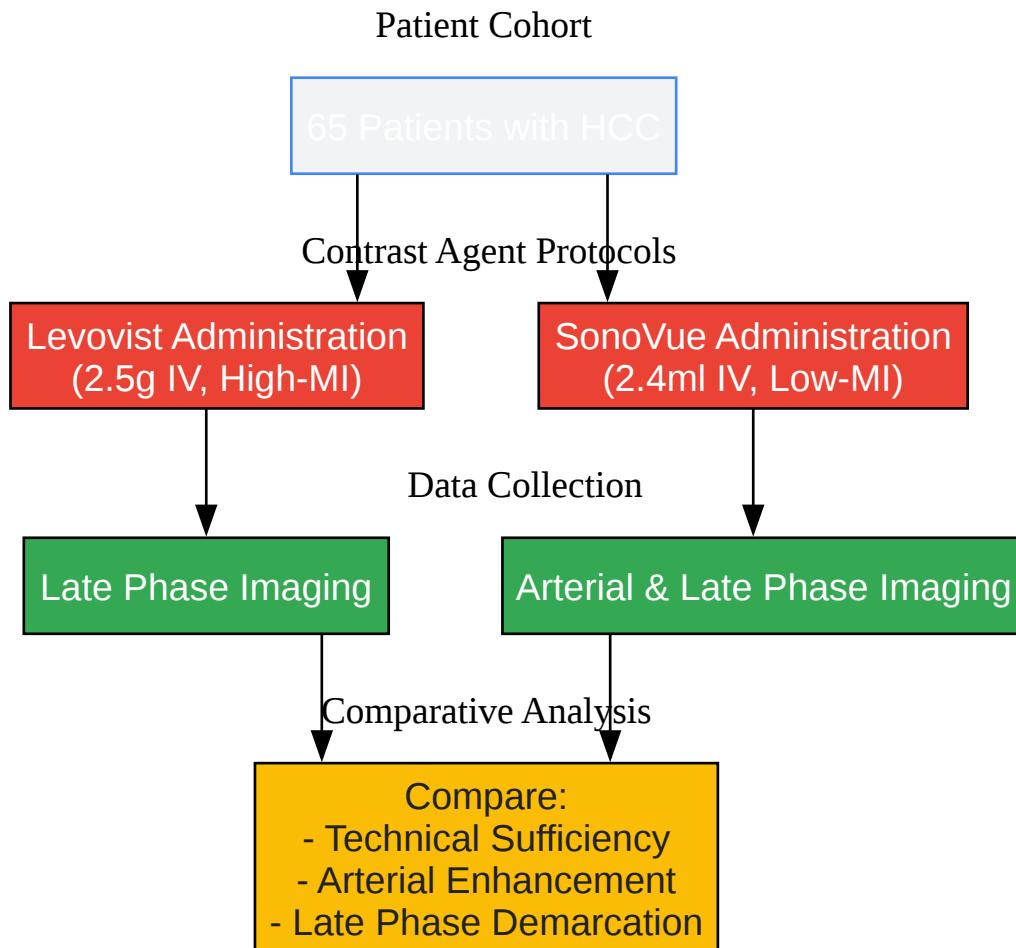

[Click to download full resolution via product page](#)

#### Need Custom Synthesis?

BenchChem offers custom synthesis for rare earth carbides and specific isotopic labeling.

Email: [info@benchchem.com](mailto:info@benchchem.com) or [Request Quote Online](#).

## References

- 1. Qualitative assessment of tumor vascularity in hepatocellular carcinoma by contrast-enhanced coded ultrasound: comparison with arterial phase of dynamic CT and conventional color/power Doppler ultrasound - PubMed [pubmed.ncbi.nlm.nih.gov]

- 2. Characterization and detection of hepatocellular carcinoma (HCC): comparison of the ultrasound contrast agents SonoVue (BR 1) and Levovist (SH U 508A)--comparison of SonoVue and Levovist in HCC - PubMed [pubmed.ncbi.nlm.nih.gov]
- 3. researchgate.net [researchgate.net]
- 4. Quantitative Assessment of Synovial Vascularity Using Contrast-Enhanced Power Doppler Ultrasonography: Correlation with Histologic Findings and MR Imaging Findings in Arthritic Rabbit Knee Model - PMC [pmc.ncbi.nlm.nih.gov]
- 5. Feasibility study of an ultrasound contrast agent (levovist) in color Doppler imaging of liver neoplasms - PubMed [pubmed.ncbi.nlm.nih.gov]
- To cite this document: BenchChem. [Assessing Tumor Vascularity: A Comparative Guide to Levovist-Enhanced Ultrasound]. BenchChem, [2025]. [Online PDF]. Available at: [<https://www.benchchem.com/product/b238291#validation-of-levovist-ultrasound-for-tumor-vascularity-assessment>]

---

**Disclaimer & Data Validity:**

The information provided in this document is for Research Use Only (RUO) and is strictly not intended for diagnostic or therapeutic procedures. While BenchChem strives to provide accurate protocols, we make no warranties, express or implied, regarding the fitness of this product for every specific experimental setup.

**Technical Support:** The protocols provided are for reference purposes. Unsure if this reagent suits your experiment? [[Contact our Ph.D. Support Team for a compatibility check](#)]

**Need Industrial/Bulk Grade?** [Request Custom Synthesis Quote](#)

## BenchChem

Our mission is to be the trusted global source of essential and advanced chemicals, empowering scientists and researchers to drive progress in science and industry.

### Contact

Address: 3281 E Guasti Rd  
Ontario, CA 91761, United States  
Phone: (601) 213-4426  
Email: [info@benchchem.com](mailto:info@benchchem.com)