

Technical Support Center: Difloxacin Hydrochloride and Juvenile Animal Cartilage Integrity

Author: BenchChem Technical Support Team. **Date:** December 2025

Compound of Interest

Compound Name: *Difloxacin Hydrochloride*

Cat. No.: *B194106*

[Get Quote](#)

Welcome to the Technical Support Center. This resource is designed for researchers, scientists, and drug development professionals working with **Difloxacin Hydrochloride** and investigating its effects on cartilage in juvenile animals. Here you will find troubleshooting guidance, frequently asked questions (FAQs), detailed experimental protocols, and data to support your research.

Frequently Asked Questions (FAQs)

Q1: We are observing unexpected cartilage lesions in our control group of juvenile animals. What could be the cause?

A1: While **Difloxacin Hydrochloride** is a known inducer of arthropathy, lesions in a control group are unusual and warrant investigation.^[1] Consider the following possibilities:

- Subclinical Infection: An underlying infection in your animal colony could cause joint inflammation and cartilage damage, confounding your results. Ensure your animals are sourced from a reputable supplier and consider health screening.
- Nutritional Deficiencies: Deficiencies in certain minerals, such as magnesium, have been shown to induce joint cartilage lesions in juvenile rats that are identical to quinolone-induced arthropathy.^{[2][3]} Review the composition of your animal feed to ensure it meets all nutritional requirements.

- Genetic Predisposition: Some animal strains may be more susceptible to spontaneous cartilage defects. Review the historical health data of the specific strain you are using.
- Environmental Stressors: Improper housing conditions or handling techniques can lead to stress, which may impact animal health and joint integrity.

Q2: The severity of cartilage damage in our **Difloxacin Hydrochloride**-treated group is inconsistent. What factors could be contributing to this variability?

A2: Variability in the severity of cartilage lesions is a common challenge. Several factors can influence the toxic potential of fluoroquinolones:

- Dose and Duration: The evidence strongly indicates that cartilage abnormalities are dose-related, occurring with high dosages over extended periods.[\[4\]](#) Ensure precise and consistent dosing for all animals in the treatment group.
- Animal Age and Species: The susceptibility to quinolone-induced arthropathy is highest in skeletally immature animals.[\[1\]](#) Dogs are considered the most sensitive species.[\[5\]](#) Ensure your animal model and age are consistent across experiments.
- Pharmacokinetics: Individual differences in drug absorption, metabolism, and excretion can lead to varying concentrations of **Difloxacin Hydrochloride** in the joint cartilage.[\[6\]](#)[\[7\]](#)
- Biomechanical Forces: Lesions often develop in specific areas of weight-bearing joints, suggesting that biomechanical forces may play a role in the manifestation of the damage.[\[1\]](#)

Q3: We are not observing any cartilage damage at our current dose of **Difloxacin Hydrochloride**. Should we increase the dose?

A3: The absence of cartilage damage could be due to several factors. Before increasing the dose, consider the following:

- Species Sensitivity: As mentioned, dogs are particularly sensitive to the arthropathic effects of fluoroquinolones.[\[5\]](#) Other species, such as lambs, have shown no significant chondrotoxicity at therapeutic doses of other fluoroquinolones.[\[8\]](#) Your chosen animal model may be less susceptible.

- Duration of Study: Lesions can appear within 2 days of treatment initiation, with severity increasing over time.[\[1\]](#) Ensure your study duration is sufficient to observe potential effects.
- Endpoint Analysis: Gross observation of vesicles on the articular surface is a key indicator.[\[1\]](#) However, more sensitive techniques like histology and immunohistochemistry may reveal early-stage changes that are not visible to the naked eye.[\[1\]](#)[\[9\]](#)

Troubleshooting Guide

Issue	Potential Cause(s)	Recommended Action(s)
High mortality rate in the high-dose group	<ul style="list-style-type: none">- Exceeding the maximum tolerated dose.- Systemic toxicity unrelated to cartilage damage.	<ul style="list-style-type: none">- Conduct a dose-range finding study to establish the maximum tolerated dose.- Monitor animals for clinical signs of systemic toxicity (e.g., weight loss, lethargy).- Consider refining the dosing regimen (e.g., split dosing).
Difficulty in consistently identifying and scoring lesions	<ul style="list-style-type: none">- Subjectivity in gross and histological scoring.- Lesions may be small or in early stages of development.	<ul style="list-style-type: none">- Develop a standardized scoring system with clear criteria for lesion size and severity.^[1]- Utilize imaging techniques like Magnetic Resonance Imaging (MRI) for a more objective assessment.[10]- Employ immunohistochemistry to detect early biochemical changes in the cartilage matrix.[9]
Contradictory results between in vitro and in vivo studies	<ul style="list-style-type: none">- Differences in drug concentration at the cellular level.- Absence of biomechanical forces and systemic factors in in vitro models.	<ul style="list-style-type: none">- Measure the concentration of Difloxacin Hydrochloride in both your in vitro culture medium and the articular cartilage of your in vivo models to ensure they are comparable.- Acknowledge the limitations of in vitro models and use them as a complementary tool to in vivo studies.

Quantitative Data Summary

Table 1: **Difloxacin Hydrochloride** Dosing and Observed Arthropathy in Juvenile Beagle Dogs

Dose (mg/kg/day)	Duration	Age of Dogs	Key Findings	Reference
300	1, 2, 5, or 7 days	3 to 4 months	Lesions appeared within 2 days; severity increased with time. Grossly observed as raised, fluid-filled vesicles.	[1]
300	1 or 2 days	3 months	Increased fibronectin staining after a single dose; collagen II slightly reduced after two doses.	[9]
>5	90 days	3.5 months	Histopathological changes noted in articular cartilage of weight-bearing joints.	[11]

Table 2: Comparative Arthropathy of Fluoroquinolones in Juvenile Beagle Dogs (3 months old)

Fluoroquinolone	Dose (mg/kg/day)	Route	Duration	Observed Arthropathy	Reference
Grepafloxacin	100	Intravenous	7 days	Blister formation in 1 of 3 animals.	[5]
Grepafloxacin	≤ 60	Oral	7 days	No abnormalities observed.	[5]
Ofloxacin	10-30	Not specified	Not specified	Blister formation or erosion.	[5]
Ciprofloxacin	10-30	Not specified	Not specified	Blister formation or erosion.	[5]
Ofloxacin	20	Oral	7 days	Irregular cartilage surface and dissecans changes.	[10]

Experimental Protocols

Protocol 1: Induction and Assessment of Quinolone-Induced Arthropathy in Juvenile Beagle Dogs

This protocol is a synthesis of methodologies described in the cited literature.[1][10]

1. Animal Model:

- Use skeletally immature male Beagle dogs, approximately 3 to 4 months of age.
- House animals under standard laboratory conditions with ad libitum access to food and water.

- Acclimatize animals for at least one week prior to the start of the experiment.

2. Dosing:

- Prepare a suspension of **Difloxacin Hydrochloride** in a suitable vehicle (e.g., 0.5% methylcellulose).
- Administer the drug orally via gavage once daily.
- Include a control group that receives the vehicle only.

3. Endpoint Evaluation (Gross Pathology and Histology):

- At the end of the treatment period, euthanize the animals using an approved method.
- Perform a thorough necropsy, paying close attention to the articular surfaces of weight-bearing joints (e.g., femoral head, humeral head).
- Score any observed lesions based on size and severity.
- Collect tissue samples of the articular-epiphyseal cartilage complexes.
- Fix the samples in 10% neutral buffered formalin.
- Decalcify the samples if necessary.
- Process the tissues, embed in paraffin, and section at 5 μm .
- Stain sections with Hematoxylin and Eosin (H&E) and Toluidine Blue (for proteoglycan assessment).
- Examine the sections microscopically for changes such as vesicle formation, loss of proteoglycan, chondrocyte necrosis, and collagen clumping.

4. Endpoint Evaluation (Immunohistochemistry):

- For immunohistochemical analysis, fresh-frozen tissue is often preferred.
- Collect cartilage tissue and immediately freeze it at -80°C.

- Section the frozen tissue using a cryostat.
- Perform immunohistochemical staining for relevant matrix components (e.g., fibronectin, collagen type II) and cellular markers (e.g., integrins).[9]
- Analyze the staining patterns to detect early changes in the cartilage matrix and chondrocyte function.

Visualizations

Signaling Pathways and Experimental Workflows

Proposed Mechanism of Fluoroquinolone-Induced Arthropathy

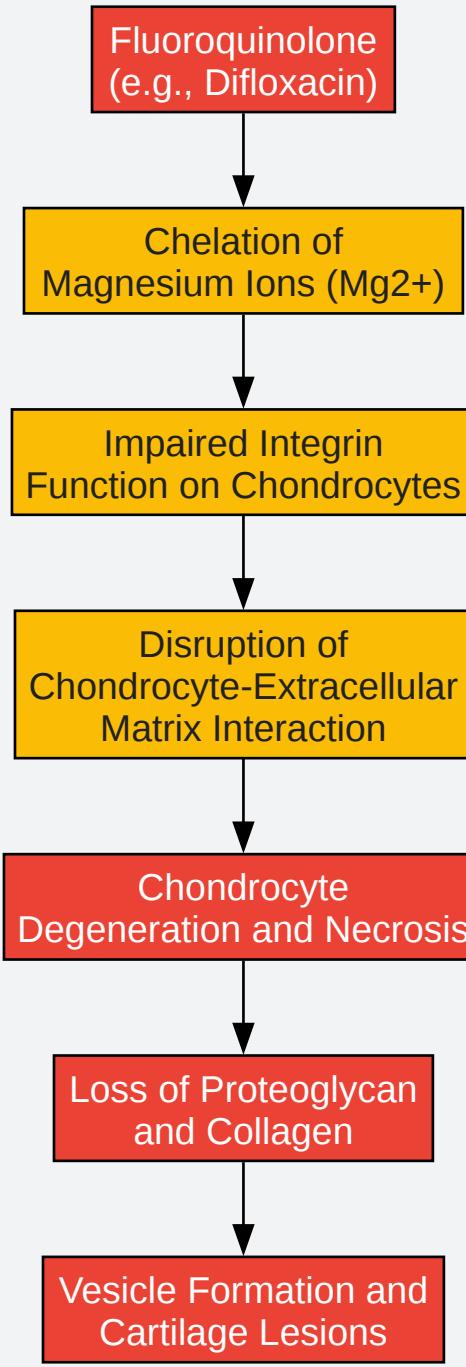

[Click to download full resolution via product page](#)

Caption: Proposed signaling pathway for fluoroquinolone-induced cartilage damage.



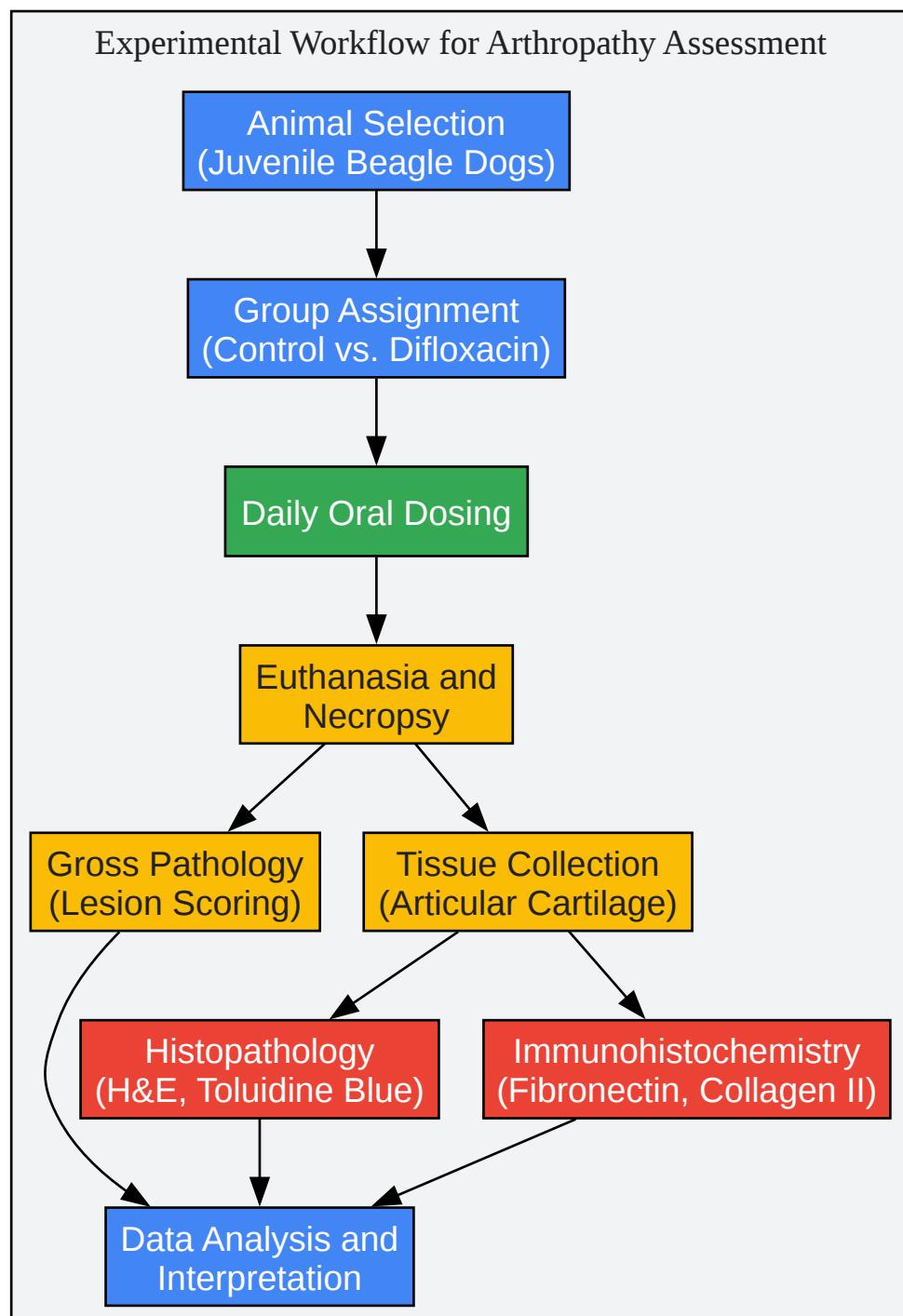

[Click to download full resolution via product page](#)

Caption: A typical experimental workflow for assessing cartilage damage.

Need Custom Synthesis?

BenchChem offers custom synthesis for rare earth carbides and specific isotopic labeling.

Email: info@benchchem.com or [Request Quote Online](#).

References

- 1. Histologic and histochemical changes in articular cartilages of immature beagle dogs dosed with difloxacin, a fluoroquinolone - PubMed [pubmed.ncbi.nlm.nih.gov]
- 2. avmajournals.avma.org [avmajournals.avma.org]
- 3. [Joint cartilage lesions caused by quinolones in young animals--can we generalize to children?] - PubMed [pubmed.ncbi.nlm.nih.gov]
- 4. Difloxacin HCL – Rat Guide [ratguide.com]
- 5. The comparative arthropathy of fluoroquinolones in dogs - PubMed [pubmed.ncbi.nlm.nih.gov]
- 6. nbinno.com [nbinno.com]
- 7. nbinno.com [nbinno.com]
- 8. The Effect of Fluoroquinolone Antibiotics on Growing Cartilage in the Lamb Model - PMC [pmc.ncbi.nlm.nih.gov]
- 9. Immunohistochemistry of articular cartilage from immature beagle dogs dosed with difloxacin - PubMed [pubmed.ncbi.nlm.nih.gov]
- 10. Diagnosis of quinolone-induced arthropathy in juvenile dogs by use of magnetic resonance (MR) imaging - PubMed [pubmed.ncbi.nlm.nih.gov]
- 11. ema.europa.eu [ema.europa.eu]
- To cite this document: BenchChem. [Technical Support Center: Difloxacin Hydrochloride and Juvenile Animal Cartilage Integrity]. BenchChem, [2025]. [Online PDF]. Available at: [<https://www.benchchem.com/product/b194106#avoiding-cartilage-damage-with-difloxacin-hydrochloride-in-juvenile-animals>]

Disclaimer & Data Validity:

The information provided in this document is for Research Use Only (RUO) and is strictly not intended for diagnostic or therapeutic procedures. While BenchChem strives to provide

accurate protocols, we make no warranties, express or implied, regarding the fitness of this product for every specific experimental setup.

Technical Support: The protocols provided are for reference purposes. Unsure if this reagent suits your experiment? [\[Contact our Ph.D. Support Team for a compatibility check\]](#)

Need Industrial/Bulk Grade? [Request Custom Synthesis Quote](#)

BenchChem

Our mission is to be the trusted global source of essential and advanced chemicals, empowering scientists and researchers to drive progress in science and industry.

Contact

Address: 3281 E Guasti Rd
Ontario, CA 91761, United States
Phone: (601) 213-4426
Email: info@benchchem.com