

Interpreting Physiologic Uptake in DOTA-NOC Scans: A Technical Support Guide

Author: BenchChem Technical Support Team. **Date:** December 2025

Compound of Interest

Compound Name: *Dota-noc*

Cat. No.: *B1670893*

[Get Quote](#)

This technical support center provides researchers, scientists, and drug development professionals with essential information for accurately interpreting physiologic uptake in Gallium-68 (⁶⁸Ga) **DOTA-NOC** positron emission tomography (PET) scans. Understanding the normal biodistribution of this radiotracer is critical to differentiate between expected physiological processes and pathological findings.

Frequently Asked Questions (FAQs)

Q1: What is the underlying mechanism of ⁶⁸Ga-**DOTA-NOC** uptake?

A1: ⁶⁸Ga-**DOTA-NOC** is a radiolabeled somatostatin analogue. Its uptake is primarily mediated by binding to somatostatin receptors (SSTRs), particularly subtypes 2, 3, and 5, which are overexpressed on the cell membranes of many neuroendocrine neoplasms (NENs).^[1] After intravenous injection, ⁶⁸Ga-**DOTA-NOC** circulates in the bloodstream and binds to these receptors. The radiotracer is then internalized by the cell, leading to intracellular accumulation and visualization on PET imaging. The intensity of the uptake, often quantified by the Standardized Uptake Value (SUV), generally correlates with the density of SSTRs on the cells.^[2]

Q2: Which organs typically show the highest physiologic uptake of ⁶⁸Ga-**DOTA-NOC**?

A2: Intense physiologic uptake of ⁶⁸Ga-**DOTA-NOC** is consistently observed in the spleen and kidneys.^{[2][3][4]} The spleen exhibits the highest uptake due to a high density of SSTRs in the red pulp. The kidneys demonstrate high uptake as they are the primary route of excretion for

the radiotracer. Other areas with prominent physiologic uptake include the adrenal glands, pituitary gland, and liver.

Q3: Is uptake in the pancreas a cause for concern?

A3: Physiologic uptake in the pancreas, particularly in the uncinate process, is a well-documented phenomenon and a common diagnostic pitfall. This is attributed to the high concentration of islet cells which express SSTRs. This uptake can be diffuse or focal and may vary over time. Differentiating this from a pancreatic NEN can be challenging. A key differentiator can be the intensity of uptake, with tumors generally showing significantly higher SUV_{max} values than physiologic uptake. However, correlation with anatomical imaging such as CT or MRI is crucial for accurate diagnosis.

Q4: What factors can influence the physiologic uptake of ⁶⁸Ga-DOTA-NOC?

A4: Several factors can alter the biodistribution and uptake intensity of ⁶⁸Ga-DOTA-NOC. Concurrent treatment with long- or short-acting somatostatin analogs (e.g., octreotide, lanreotide) can competitively block SSTRs, leading to reduced tracer uptake in both tumors and normal tissues. Therefore, it is recommended to schedule the scan appropriately in relation to the administration of these medications. Other factors such as renal function can also affect tracer clearance and biodistribution.

Troubleshooting Guide

Observed Issue	Potential Cause	Recommended Action
Unexpectedly high focal uptake in the head of the pancreas.	This could be a neuroendocrine tumor, but physiologic uptake in the uncinate process is a common mimic.	Carefully correlate the PET findings with the anatomical findings on the co-registered CT or a diagnostic MRI. Look for a discrete lesion. Consider the SUVmax, as significantly elevated values may be more indicative of a tumor. If equivocal, follow-up imaging may be warranted.
Multiple small foci of uptake in the abdomen, particularly in the splenic region.	These may represent accessory spleens (splenules) or splenosis, which demonstrate intense physiologic uptake similar to the spleen.	Review the patient's clinical history for prior splenectomy. Correlate with anatomical imaging to identify small, rounded soft tissue nodules characteristic of accessory spleens.
Diffuse, low-grade uptake in the thyroid gland.	This is a common site of physiologic uptake.	This is generally considered a normal finding. However, if there is a palpable nodule or a corresponding abnormality on anatomical imaging, further evaluation may be considered.
Generalized low tumor uptake despite known disease.	The patient may be on somatostatin analog therapy, leading to receptor blockade. The tumor may also be poorly differentiated with low SSTR expression.	Verify the patient's medication schedule and ensure appropriate withdrawal times were followed. For poorly differentiated tumors, an 18F-FDG PET/CT scan may be more informative.

Quantitative Data on Physiologic Uptake

The following table summarizes the typical range of maximum Standardized Uptake Values (SUVmax) for **⁶⁸Ga-DOTA-NOC** and the closely related **⁶⁸Ga-DOTATATE** in various organs, compiled from published studies. Note that these values can vary between patients and imaging protocols.

Organ	Mean SUVmax (Range)	Reference
Spleen	22.0 ± 10.0	
Kidneys	12.9 ± 3.8	
Adrenal Glands	6.0 ± 2.5	
Liver	6.9 ± 2.0	
Pituitary Gland	2.6 ± 1.3	
Pancreas (Uncinate Process)	5.8 ± 2.0	
Thyroid Gland	3.4 ± 1.4	
Stomach Wall	2.3 ± 1.0	

Experimental Protocols

A standardized protocol is crucial for reliable and reproducible **⁶⁸Ga-DOTA-NOC** PET/CT imaging. The following is a general guideline based on established procedures.

Patient Preparation:

- Medication Review:
 - For patients on long-acting somatostatin analogs (e.g., Sandostatin LAR®, Somatuline® Depot), it is recommended to schedule the PET/CT scan just before the next dose (typically after 4-6 weeks from the last dose).
 - Short-acting somatostatin analogs should be withheld for at least 24 hours before the scan.
 - Patients should consult their physician before discontinuing any medication.

- Fasting: A fasting period of at least 2 hours prior to the scan is often recommended.
- Hydration: Patients should be well-hydrated before and after the scan to facilitate tracer distribution and clearance. Drinking at least 1 liter of water is advised.

Radiotracer Administration:

- Dosage: An intravenous injection of 111–148 MBq (3–4 mCi) of **⁶⁸Ga-DOTA-NOC** is typically administered.
- Injection: The radiotracer should be administered via a patent intravenous line, followed by a saline flush to ensure the full dose enters circulation.

Imaging Acquisition:

- Uptake Phase: Following injection, there is an uptake period of 45 to 60 minutes during which the patient should rest comfortably.
- Patient Positioning: The patient is positioned supine on the scanner bed, typically with their arms raised above their head.
- Scan Range: A whole-body scan is usually performed, from the base of the skull to the mid-thigh.
- CT Scan: A low-dose CT scan is first acquired for attenuation correction and anatomical localization.
- PET Scan: The PET emission scan is then acquired over the same anatomical range.
- Post-Scan Instructions: Patients should continue to hydrate to help flush the remaining radioactivity from their body. Contact with pregnant women and young children should be minimized for a few hours post-scan.

Visualizations



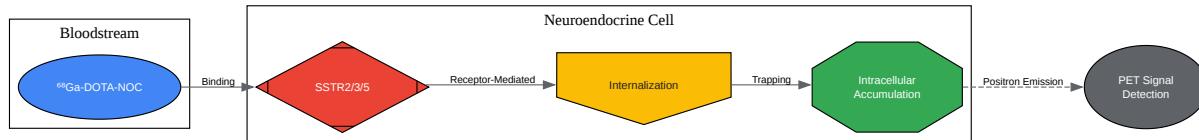

[Click to download full resolution via product page](#)

Caption: Mechanism of ^{68}Ga -DOTA-NOC uptake in a neuroendocrine cell.



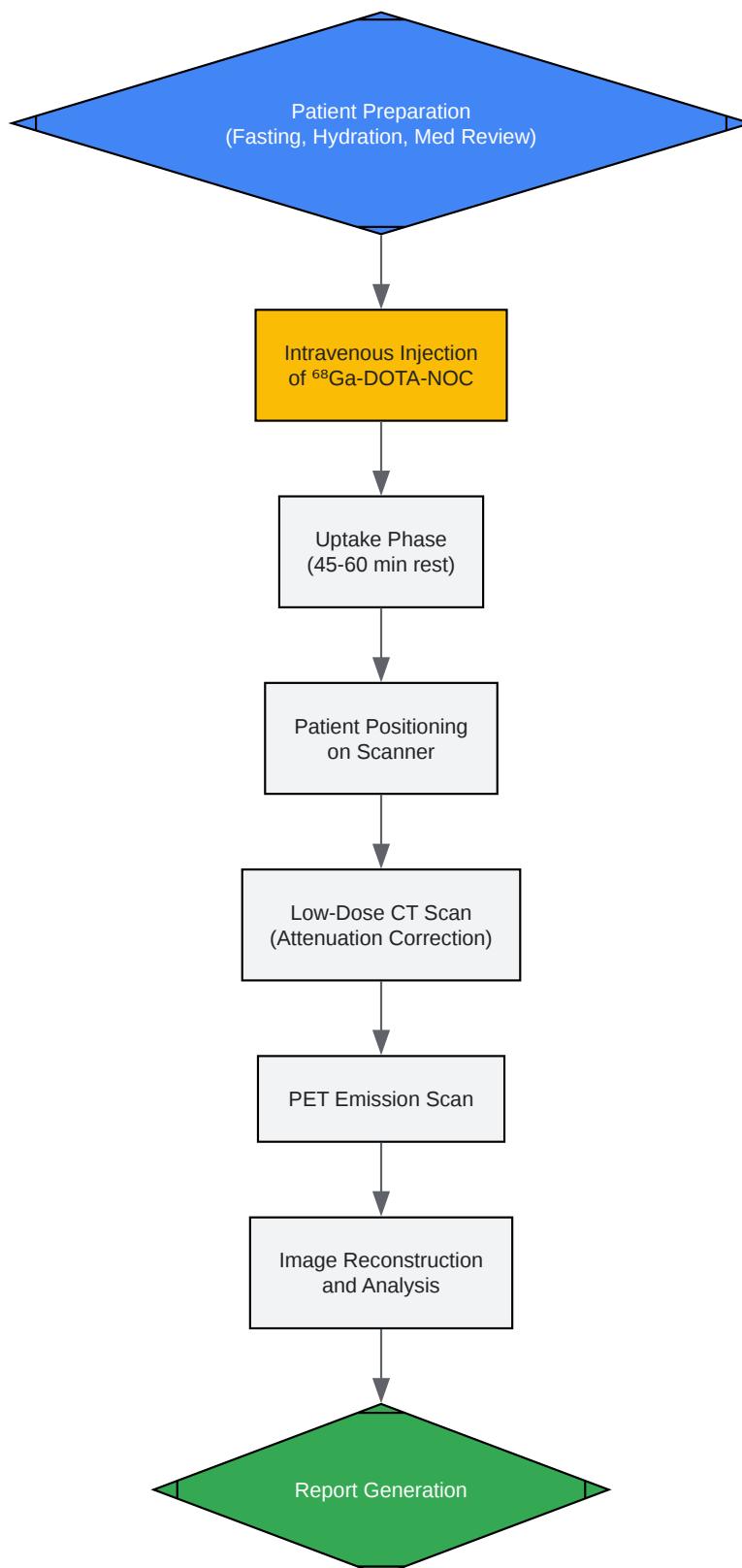

[Click to download full resolution via product page](#)

Caption: Standard experimental workflow for a **^{68}Ga -DOTA-NOC PET/CT scan**.



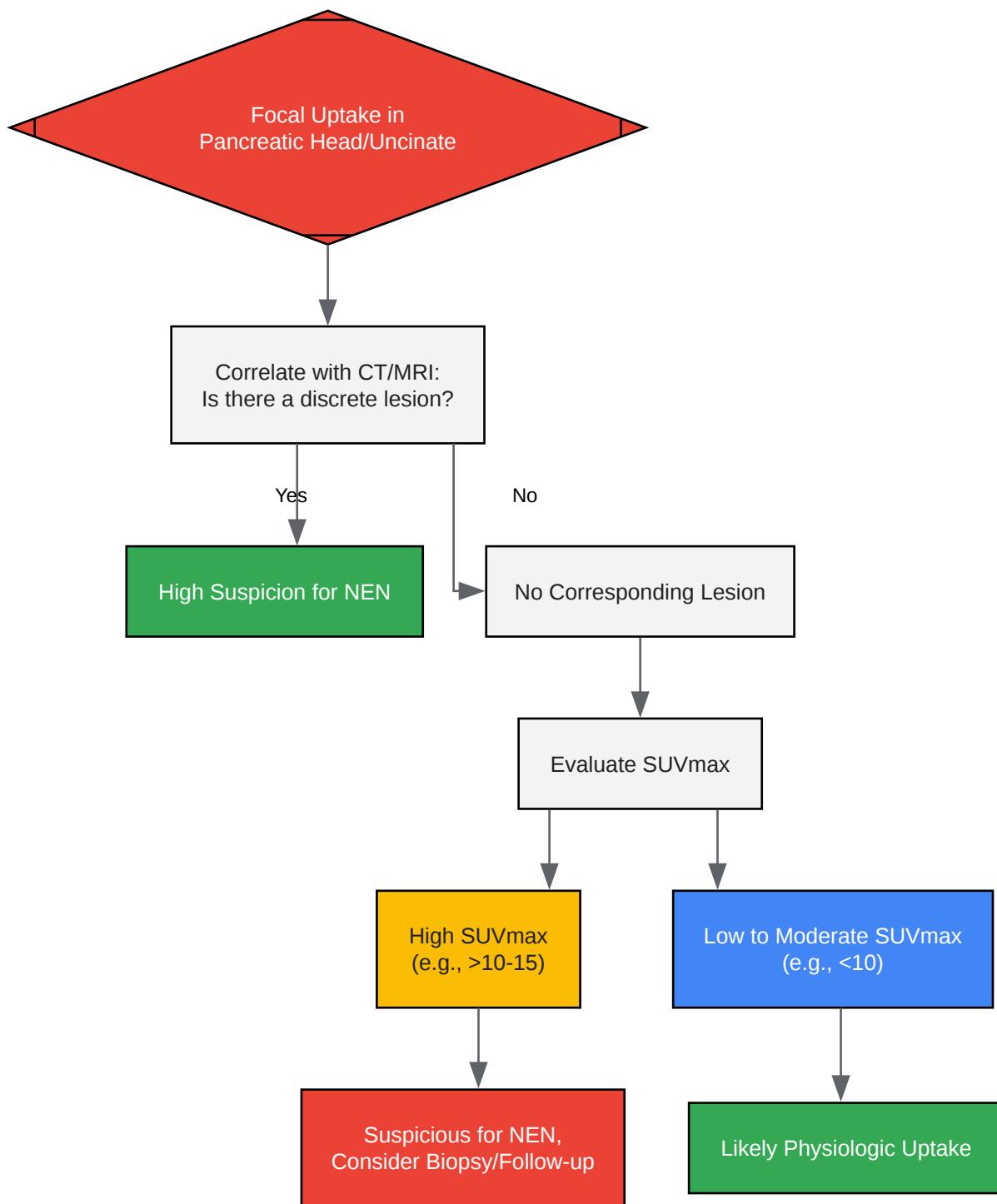

[Click to download full resolution via product page](#)

Caption: Troubleshooting guide for interpreting pancreatic head uptake.

Need Custom Synthesis?

BenchChem offers custom synthesis for rare earth carbides and specific isotopic labeling.

Email: info@benchchem.com or [Request Quote Online](#).

References

- 1. nukleertipseminerleri.org [nukleertipseminerleri.org]
- 2. Ga-68 DOTANOC PET/CT imaging in detection of primary site in patients with metastatic neuroendocrine tumours of unknown origin and its impact on clinical decision making: experience from a tertiary care centre in India - PMC [pmc.ncbi.nlm.nih.gov]
- 3. Procedure guidelines for PET/CT tumour imaging with 68Ga-DOTA-conjugated peptides: 68Ga-DOTA-TOC, 68Ga-DOTA-NOC, 68Ga-DOTA-TATE - PubMed [pubmed.ncbi.nlm.nih.gov]
- 4. Normal Variants, Pitfalls and Artifacts in Ga-68 DOTATATE PET/CT Imaging - PMC [pmc.ncbi.nlm.nih.gov]
- To cite this document: BenchChem. [Interpreting Physiologic Uptake in DOTA-NOC Scans: A Technical Support Guide]. BenchChem, [2025]. [Online PDF]. Available at: [<https://www.benchchem.com/product/b1670893#interpreting-physiologic-uptake-in-dota-noc-scans>]

Disclaimer & Data Validity:

The information provided in this document is for Research Use Only (RUO) and is strictly not intended for diagnostic or therapeutic procedures. While BenchChem strives to provide accurate protocols, we make no warranties, express or implied, regarding the fitness of this product for every specific experimental setup.

Technical Support: The protocols provided are for reference purposes. Unsure if this reagent suits your experiment? [[Contact our Ph.D. Support Team for a compatibility check](#)]

Need Industrial/Bulk Grade? [Request Custom Synthesis Quote](#)

BenchChem

Our mission is to be the trusted global source of essential and advanced chemicals, empowering scientists and researchers to drive progress in science and industry.

Contact

Address: 3281 E Guasti Rd
Ontario, CA 91761, United States
Phone: (601) 213-4426
Email: info@benchchem.com