

# How to avoid false positives in Dota-noc PET imaging

**Author:** BenchChem Technical Support Team. **Date:** December 2025

## Compound of Interest

Compound Name: Dota-noc

Cat. No.: B1670893

[Get Quote](#)

## Technical Support Center: Dota-noc PET Imaging

This technical support center provides troubleshooting guides and frequently asked questions (FAQs) to help researchers, scientists, and drug development professionals avoid false positives in **Dota-noc** PET imaging experiments.

### Frequently Asked Questions (FAQs)

Q1: What are the most common sources of false-positive findings in **Dota-noc** PET imaging?

A1: False-positive results in **Dota-noc** PET imaging can arise from several sources, broadly categorized as:

- **Physiological Biodistribution:** DOTA-conjugated peptides, including **Dota-noc**, exhibit physiological uptake in various organs due to the presence of somatostatin receptors (SSTRs). This is the most common reason for potential misinterpretation. Organs with notable physiological uptake include the pituitary gland, thyroid, spleen, adrenal glands, kidneys, liver, and the uncinate process of the pancreas.<sup>[1][2][3][4]</sup>
- **Inflammatory and Infectious Processes:** Activated immune cells, such as macrophages and lymphocytes, can express SSTRs, leading to tracer accumulation at sites of inflammation or infection.<sup>[4]</sup> This can mimic tumor uptake and is a significant potential pitfall.

- **Benign Pathologies:** Certain benign tumors and conditions can also show **Dota-noc** uptake. Examples include vertebral hemangiomas, uterine fibroids, and some benign bone lesions like fractures and osteophytes.
- **Technical and Patient-related Artifacts:** Issues such as patient movement during the scan, misregistration between PET and CT images, and improper patient preparation can lead to artifacts that may be misinterpreted as positive findings.

Q2: How can I differentiate physiological uptake in the uncinate process of the pancreas from a true pancreatic neuroendocrine tumor (pNET)?

A2: Differentiating physiological uptake in the uncinate process from a pNET can be challenging due to the high density of SSTRs in this part of the pancreas. Here are some strategies:

- **Morphological Correlation:** Carefully examine the co-registered CT or MRI images for a discrete pancreatic lesion corresponding to the PET signal. Physiological uptake is typically diffuse and confined to the uncinate process without a clear anatomical abnormality.
- **Uptake Intensity (SUVmax):** While there can be overlap, pNETs generally demonstrate significantly higher tracer uptake (SUVmax) compared to physiological uptake in the uncinate process. However, a definitive SUVmax cutoff is not universally established and can vary between different DOTA-peptides.
- **Dynamic Imaging:** Advanced techniques like dynamic PET imaging, which assesses the rate of tracer influx (Ki), may improve the differentiation. Tumors often exhibit different kinetic profiles compared to normal tissue.
- **Clinical Correlation and Follow-up:** Correlate the imaging findings with the patient's clinical presentation and biochemical markers. In equivocal cases, follow-up imaging or other modalities like endoscopic ultrasound may be necessary.

Q3: Can medications interfere with **Dota-noc** PET imaging results?

A3: Yes, certain medications can interfere with the results. The most significant interference comes from somatostatin analogs (e.g., octreotide, lanreotide), which are often used to treat neuroendocrine tumors. These drugs can block the SSTRs, leading to false-negative results. It

is generally recommended to discontinue long-acting somatostatin analogs for 3-4 weeks and short-acting ones for at least 24 hours before the scan. Always consult the referring physician about medication management before the scan.

## Troubleshooting Guides

### Issue: Unexpected High Uptake in Non-Target Tissues

#### Possible Cause 1: Physiological Biodistribution

- Troubleshooting Steps:
  - Review Normal Biodistribution: Familiarize yourself with the expected physiological distribution of **Dota-noc**. Refer to the table below for typical SUVmax values in various organs.
  - Anatomical Correlation: Carefully analyze the fused PET/CT or PET/MRI images to confirm if the uptake corresponds to a specific organ known for physiological accumulation.
  - Consider Delayed Imaging: In some cases, acquiring delayed images (e.g., 2-4 hours post-injection) may help differentiate physiological clearance from persistent tumor uptake.

#### Possible Cause 2: Inflammatory or Infectious Process

- Troubleshooting Steps:
  - Clinical History: Review the subject's clinical history for any recent infections, inflammatory conditions, or surgical procedures.
  - Correlate with Other Imaging: Assess other available imaging modalities (e.g., diagnostic CT, MRI) for signs of inflammation, such as soft tissue stranding, fluid collections, or abscesses.
  - FDG-PET Correlation: If available, a corresponding FDG-PET scan can be helpful. While both tumors and inflammation can be FDG-avid, the pattern and intensity of uptake can sometimes differ.

- Biopsy: In cases where differentiation is critical and non-invasive methods are inconclusive, a biopsy of the avid area may be necessary for definitive diagnosis.

## Issue: Image Artifacts Obscuring Interpretation

Possible Cause: Patient Motion

- Troubleshooting Steps:
  - Immobilization: Ensure the subject is comfortably positioned and adequately immobilized before starting the acquisition.
  - Clear Instructions: Provide clear instructions to the subject to remain as still as possible during the scan.
  - Motion Correction Software: Utilize available motion correction software during image reconstruction.
  - Repeat Acquisition: If significant motion artifact is detected immediately after the scan, consider repeating the acquisition for the affected bed positions if feasible.

## Data Presentation

Table 1: Typical SUVmax Values of Physiological Uptake for <sup>68</sup>Ga-DOTA-peptides in Normal Organs

Organ	68Ga-DOTATATE (Mean SUVmax $\pm$ SD)	68Ga-DOTANOC (Mean SUVmax $\pm$ SD)	Key Considerations
Spleen	28.27 $\pm$ 5.99	~15-30	Highest physiological uptake.
Kidneys	~15-20	Higher than DOTATATE	Primary route of excretion.
Adrenal Glands	~12-18	~8-15	High density of SSTRs.
Liver	~7-12	Lower than DOTATATE	Important for peptide metabolism.
Pituitary Gland	5.9 $\pm$ 1.6	3.9 $\pm$ 1.7	Known site of SSTR expression.
Pancreas (Uncinate)	~4-10	~5-12	Can be a major source of false positives.
Thyroid Gland	Variable (1.5 - 11)	Variable	Uptake can be influenced by thyroid conditions.
Salivary Glands	3.9 $\pm$ 1.7	2.5 $\pm$ 2.1	Moderate physiological uptake.

Note: These values are approximate and can vary based on the specific tracer, scanner, reconstruction parameters, and individual patient factors. Data is compiled from multiple sources and should be used as a general guide.

## Experimental Protocols

### Protocol 1: Standardized Patient Preparation for Dotanoc PET Imaging

- Patient Identification and Consent:

- Verify patient identity using at least two identifiers.
- Obtain informed consent, explaining the procedure, potential risks, and radiation exposure.
- Medication Review:
  - Review the patient's current medications.
  - Specifically inquire about the use of somatostatin analogs. Long-acting analogs should ideally be discontinued for 3-4 weeks and short-acting analogs for 24 hours prior to the scan, in consultation with the referring physician.
- Fasting and Hydration:
  - Fasting is generally not required for **Dota-noc** PET scans.
  - Encourage good hydration. Patients should drink several glasses of water before and after the radiotracer injection to facilitate clearance of unbound tracer and reduce radiation dose to the bladder.
- Pre-injection Preparation:
  - Insert an intravenous cannula for radiotracer administration.
  - Have the patient void immediately before the injection.
- Radiotracer Administration:
  - Administer the appropriate dose of  $^{68}\text{Ga}$ -**Dota-noc** intravenously.
  - Follow the injection with a saline flush to ensure the full dose is delivered.
- Uptake Period:
  - The patient should rest comfortably for an uptake period of approximately 45-60 minutes.
  - Minimize physical activity during this time.

- Final Preparation for Scanning:
  - Instruct the patient to void again just before positioning on the PET/CT scanner. This is crucial to minimize bladder activity which can obscure pelvic structures.

## Protocol 2: Differentiating True-Positive from False-Positive Uptake

- Initial Image Assessment (PET/CT):
  - Evaluate the fused PET/CT images for any areas of focal uptake.
  - Characterize the uptake: location, intensity (SUVmax), and morphology (focal, diffuse, linear, etc.).
- Anatomical Correlation:
  - Carefully examine the corresponding anatomical location on the high-resolution diagnostic CT or MRI.
  - Assess for a corresponding morphological abnormality (e.g., nodule, mass, lymph node).
  - Determine if the uptake is localized to an organ with known high physiological uptake (refer to Table 1).
- Consider Physiological Variants:
  - Be aware of common physiological variants, such as uptake in the uncinate process of the pancreas, adrenal glands, and pituitary.
  - Recognize that inflammatory processes (e.g., in lymph nodes, surgical beds) can also show uptake.
- Quantitative Analysis:
  - Measure the SUVmax of the lesion in question and compare it to the background activity in adjacent normal tissue (e.g., liver, muscle) and to the typical range of physiological uptake for that organ.

- Multi-modal and Follow-up Correlation:
  - Integrate findings with other imaging modalities (e.g., ultrasound, endoscopy).
  - Correlate with clinical information, including patient symptoms and laboratory data.
  - If the finding remains equivocal, recommend follow-up imaging to assess for stability or change over time.

## Visualizations





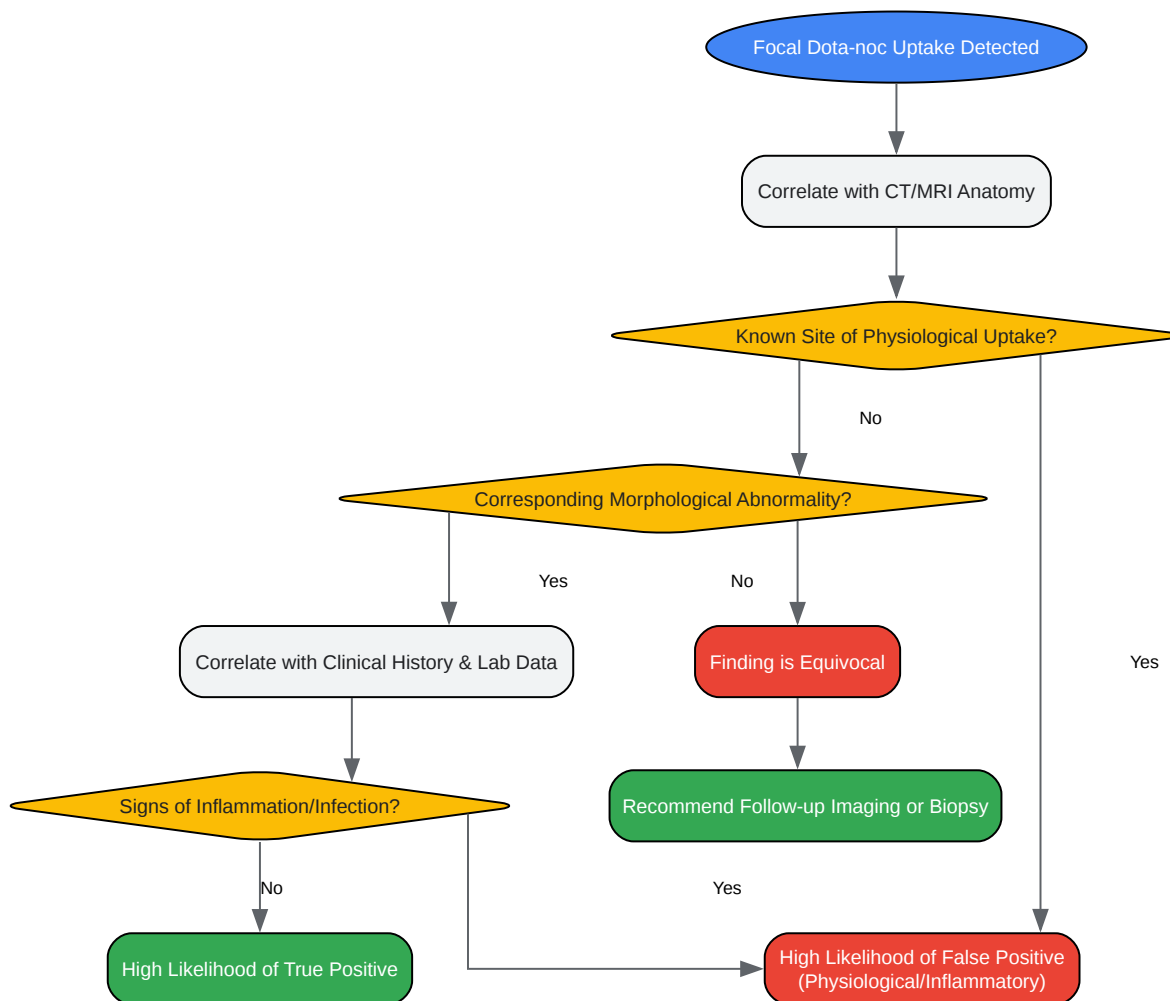

[Click to download full resolution via product page](#)

Caption: Triage workflow for differentiating true-positive from false-positive **Dota-noc** PET findings.



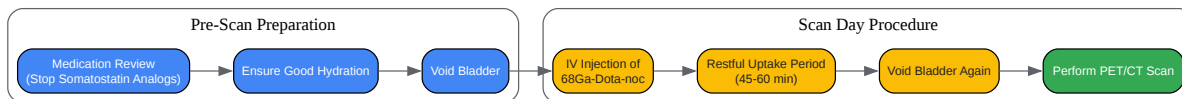

[Click to download full resolution via product page](#)

### Need Custom Synthesis?

BenchChem offers custom synthesis for rare earth carbides and specific isotopic labeling.

Email: [info@benchchem.com](mailto:info@benchchem.com) or [Request Quote Online](#).

## References

- 1. Physiological Biodistribution of 68Ga-DOTA-TATE in Normal Subjects - PMC [pmc.ncbi.nlm.nih.gov]
- 2. jnm.snmjournals.org [jnm.snmjournals.org]
- 3. Normal Variants, Pitfalls and Artifacts in Ga-68 DOTATATE PET/CT Imaging - PMC [pmc.ncbi.nlm.nih.gov]
- 4. Frontiers | Normal Variants, Pitfalls and Artifacts in Ga-68 DOTATATE PET/CT Imaging [frontiersin.org]
- To cite this document: BenchChem. [How to avoid false positives in Dota-noc PET imaging]. BenchChem, [2025]. [Online PDF]. Available at: [https://www.benchchem.com/product/b1670893#how-to-avoid-false-positives-in-dota-noc-pet-imaging]

### Disclaimer & Data Validity:

The information provided in this document is for Research Use Only (RUO) and is strictly not intended for diagnostic or therapeutic procedures. While BenchChem strives to provide accurate protocols, we make no warranties, express or implied, regarding the fitness of this product for every specific experimental setup.

**Technical Support:** The protocols provided are for reference purposes. Unsure if this reagent suits your experiment? [[Contact our Ph.D. Support Team for a compatibility check](#)]

**Need Industrial/Bulk Grade?** [Request Custom Synthesis Quote](#)

## BenchChem

Our mission is to be the trusted global source of essential and advanced chemicals, empowering scientists and researchers to drive progress in science and industry.

### Contact

Address: 3281 E Guasti Rd  
Ontario, CA 91761, United States  
Phone: (601) 213-4426  
Email: [info@benchchem.com](mailto:info@benchchem.com)