Addressing mucositis as a side effect in Voreloxin animal studies

Author: BenchChem Technical Support Team. **Date**: December 2025

Compound of Interest		
Compound Name:	*Voreloxin Hydrochloride*	
Cat. No.:	*B1662909*	Get Quote

Technical Support Center: Voreloxin Animal Studies

This technical support center provides troubleshooting guides and frequently asked questions (FAQs) for researchers encountering mucositis as a side effect in animal studies involving Voreloxin.

Frequently Asked Questions (FAQs)

Q1: What is Voreloxin and how does it cause mucositis?

A1: Voreloxin is a first-in-class anticancer agent that acts as a DNA intercalator and topoisomerase II inhibitor, leading to DNA double-strand breaks, cell cycle arrest in G2 phase, and ultimately, apoptosis (cell death) in rapidly dividing cells.[1][2][3] This mechanism is highly effective against cancer cells but can also affect healthy, rapidly proliferating tissues, such as the mucosal lining of the gastrointestinal tract, leading to mucositis.

Q2: Is mucositis a known side effect of Voreloxin in preclinical and clinical studies?

A2: Yes, oral mucositis has been identified as a dose-limiting toxicity of Voreloxin in clinical trials, particularly in patients with leukemia.[4] While specific preclinical animal studies focusing solely on Voreloxin-induced mucositis are not extensively published, the mechanism of action of Voreloxin makes mucositis an expected and observable side effect in animal models.

© 2025 BenchChem. All rights reserved.

Q3: Which animal models are most suitable for studying Voreloxin-induced mucositis?

A3: Based on established models for chemotherapy-induced mucositis, the following are recommended:

- Golden Syrian Hamster: This is the gold-standard model for oral mucositis due to its cheek pouches, which provide a convenient and accessible site for inducing and evaluating mucosal injury.[5][6]
- Rat (Wistar or Sprague-Dawley): Rats are commonly used to model intestinal mucositis, as they exhibit clinically relevant symptoms like diarrhea and weight loss, and their intestinal tract is well-characterized for histological analysis.[7]

Q4: What are the key signaling pathways involved in Voreloxin-induced mucositis?

A4: The pathogenesis of chemotherapy-induced mucositis is complex and involves several signaling pathways. Key pathways likely activated by Voreloxin-induced cellular damage include:

- NF-κB (Nuclear Factor kappa-light-chain-enhancer of activated B cells) Signaling: This pathway is a central regulator of inflammation. Chemotherapy-induced DNA damage can lead to the activation of NF-κB, which in turn triggers the production of pro-inflammatory cytokines like TNF-α, IL-1β, and IL-6, amplifying the inflammatory response and tissue damage in the mucosa.[1][2][4][8]
- TGF-β (Transforming Growth Factor-beta) Signaling: TGF-β plays a dual role in tissue injury and repair.[3][9][10][11] Initially, it can contribute to inflammation and apoptosis. However, during the healing phase, it is crucial for epithelial restitution and tissue remodeling.[11][12]

Troubleshooting Guides

Issue 1: High variability in the severity of oral mucositis in hamsters.

- Possible Cause: Inconsistent induction of mucosal injury.
- Troubleshooting Steps:

© 2025 BenchChem. All rights reserved.

- Standardize Mechanical Irritation: If using a mechanical irritation method in the cheek pouch in conjunction with Voreloxin administration, ensure the technique is consistent. Use a standardized tool and apply the same pressure and number of scratches for each animal.[13]
- Consistent Voreloxin Administration: Ensure precise dosing and consistent intravenous or intraperitoneal administration of Voreloxin.
- Animal Strain and Age: Use hamsters of the same strain and within a narrow age and weight range to minimize biological variability.

Issue 2: Difficulty in quantifying intestinal mucositis in rats.

- Possible Cause: Subjective assessment methods.
- Troubleshooting Steps:
  - Combine Clinical and Histopathological Assessment: Do not rely solely on clinical signs like diarrhea, which can be variable.[7] Supplement clinical observations with quantitative histopathological analysis of the small intestine (jejunum and ileum).
  - Standardized Histopathology Scoring: Utilize a validated histopathological scoring system to assess villus atrophy, crypt loss, and inflammatory cell infiltration.[7] This provides a more objective measure of intestinal damage.
  - Measure Villus Height and Crypt Depth: Quantify changes in intestinal architecture by measuring villus height and crypt depth from histological sections. A significant decrease in the villus-to-crypt ratio is a reliable indicator of mucositis.[14]

Issue 3: Unexpectedly high mortality in the animal cohort.

- Possible Cause: Excessive Voreloxin dosage leading to severe systemic toxicity, including profound myelosuppression and severe mucositis leading to sepsis.
- Troubleshooting Steps:

© 2025 BenchChem. All rights reserved.

- Dose Escalation Study: If you are establishing a new model, perform a dose-escalation study to determine the maximum tolerated dose (MTD) of Voreloxin that induces a consistent level of mucositis without causing excessive mortality.
- Supportive Care: Provide supportive care to the animals, including hydration with subcutaneous fluids and nutritional support with soft, palatable food, to mitigate the effects of anorexia and dehydration.
- Monitor for Sepsis: Be vigilant for signs of sepsis, which can be a consequence of bacterial translocation through the damaged mucosal barrier.

Experimental Protocols

Note: The following protocols are adapted from established methods for other chemotherapeutic agents and should be optimized for Voreloxin in your specific laboratory setting.

Protocol 1: Induction and Assessment of Oral Mucositis in Golden Syrian Hamsters

- Animal Model: Male Golden Syrian hamsters, 6-8 weeks old.
- Voreloxin Administration: Administer Voreloxin intravenously (IV) or intraperitoneally (IP). A suggested starting dose, based on other in vivo studies, could be in the range of 10-20 mg/kg.[15] The dosing schedule should be optimized (e.g., single dose or multiple doses over several days).
- Mucositis Induction (Optional Mechanical Irritation): On day 0, lightly scratch the buccal pouch mucosa with the tip of an 18-gauge needle to create a mild abrasion. This can enhance the local manifestation of mucositis.
- Clinical Assessment: Score the degree of mucositis daily from day 4 to day 16 using a validated scoring system (see Table 1).
- Histopathological Assessment: On selected days, euthanize a subset of animals and collect the cheek pouch tissue for histological analysis (H&E staining). Score for epithelial atrophy, ulceration, and inflammatory infiltrate.

© 2025 BenchChem. All rights reserved.

Table 1: Clinical Scoring Scale for Oral Mucositis in Hamsters

Score	Description
0	Normal mucosa, no signs of inflammation.
1	Slight erythema and swelling.
2	Moderate erythema, swelling, and small erosions.
3	Severe erythema, swelling, and extensive erosions or ulcerations.
4	Severe ulceration with bleeding.
5	Very severe, extensive ulceration with spontaneous bleeding and tissue necrosis.

Adapted from established oral mucositis scoring systems.

Protocol 2: Induction and Assessment of Intestinal Mucositis in Rats

- Animal Model: Male Wistar or Sprague-Dawley rats, 8-10 weeks old.
- Voreloxin Administration: Administer Voreloxin via IV or IP injection. A starting dose range of 10-20 mg/kg can be considered, with adjustments based on tolerability and desired severity of mucositis.
- Clinical Monitoring: Record body weight and stool consistency daily. A scoring system for diarrhea can be used (see Table 2).
- Histopathological Analysis: Euthanize animals at predetermined time points (e.g., 72 hours after the last Voreloxin dose, a common time point for peak intestinal damage with other agents).[7] Collect sections of the jejunum and ileum.
- Quantitative Assessment:

© 2025 BenchChem. All rights reserved.

- Measure villus height and crypt depth from H&E stained sections.
- Perform immunohistochemistry for proliferation markers (e.g., Ki-67) to assess crypt cell proliferation.
- Use a histopathological damage score (see Table 3).

Table 2: Diarrhea Scoring Scale for Rats

Score	Stool Consistency
0	Normal, well-formed pellets.
1	Soft, but still formed pellets.
2	Pasty, semi-liquid stools.
3	Watery, liquid stools (frank diarrhea).

Table 3: Histopathological Scoring of Intestinal Mucositis in Rats

Parameter	Score 0	Score 1	Score 2	Score 3
Villus Architecture	Normal, slender villi	Mild villus blunting	Moderate villus atrophy and fusion	Severe villus atrophy, near total loss
Crypt Damage	Intact crypts	Mild crypt cell necrosis	Moderate crypt loss	Severe, extensive crypt loss
Inflammatory Infiltrate	Normal cellularity	Mild increase in lamina propria infiltrate	Moderate infiltrate in lamina propria	Severe, dense transmural infiltrate
Epithelial Integrity	Intact epithelium	Focal epithelial ulceration	Multifocal to confluent ulceration	Transmural necrosis

Total score is the sum of the scores for each parameter.

© 2025 BenchChem. All rights reserved.

Visualizations

© 2025 BenchChem. All rights reserved.

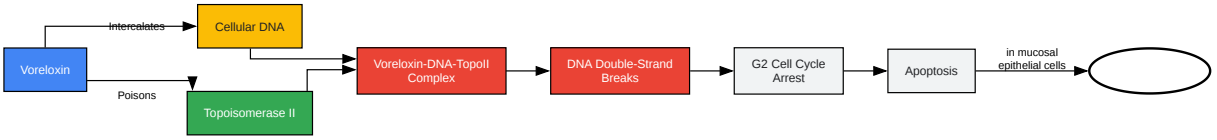

© 2025 BenchChem. All rights reserved.

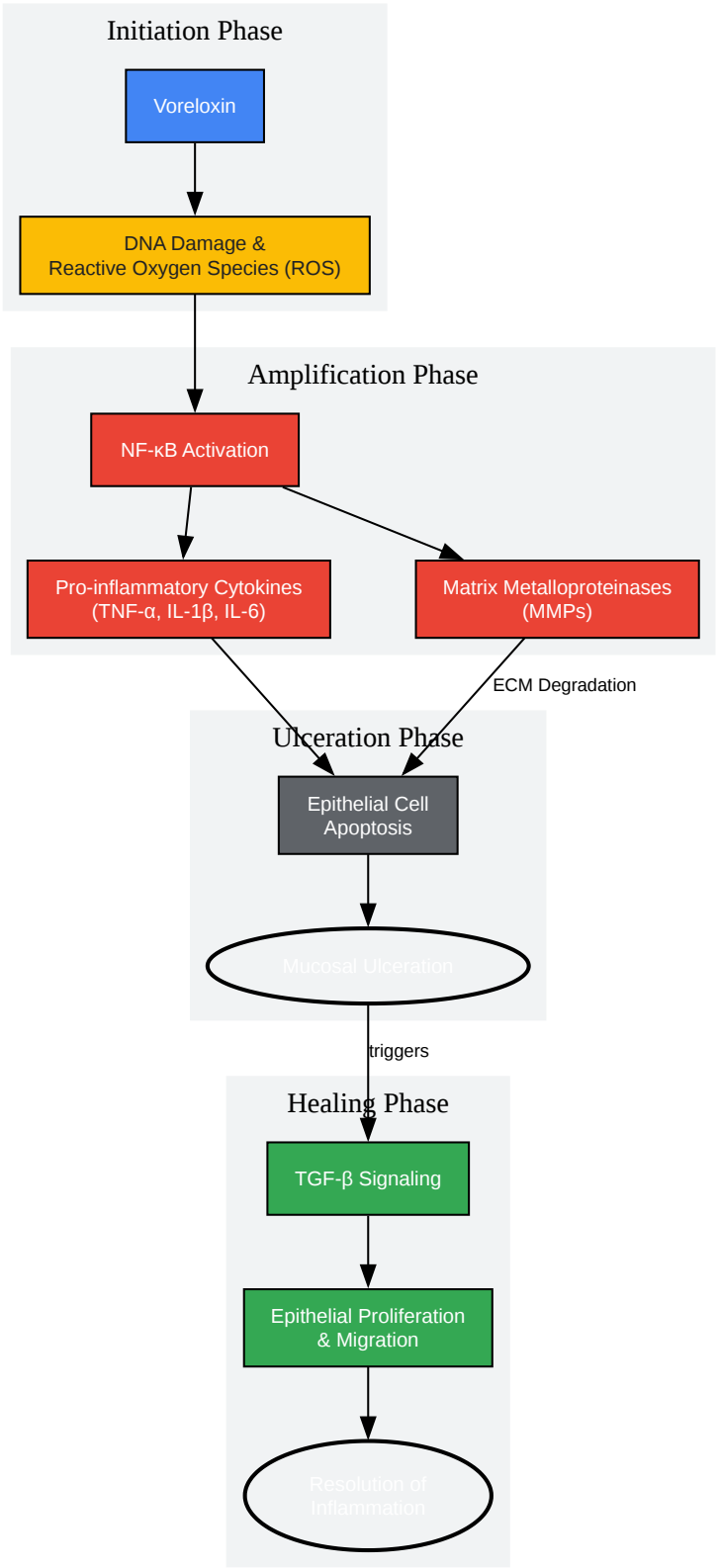

© 2025 BenchChem. All rights reserved.

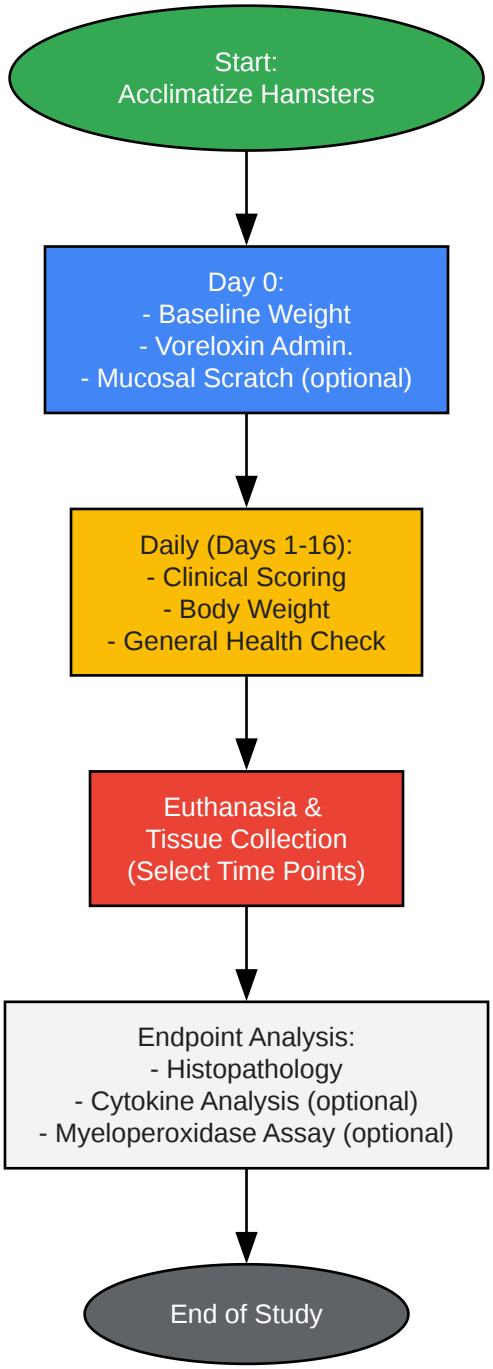

Click to download full resolution via product page

Need Custom Synthesis?

BenchChem offers custom synthesis for rare earth carbides and specific isotopiclabeling.

Email: info@benchchem.com or Request Quote Online.

© 2025 BenchChem. All rights reserved.

References

- 1. researchgate.net [researchgate.net]
- 2. New Pathways for Alimentary Mucositis - PMC [pmc.ncbi.nlm.nih.gov]
- 3. Role of transforming growth factor-beta in tissue injury and repair - PubMed [pubmed.ncbi.nlm.nih.gov]
- 4. benthamdirect.com [benthamdirect.com]
- 5. Animal models of mucositis: critical tools for advancing pathobiological understanding and identifying therapeutic targets - PubMed [pubmed.ncbi.nlm.nih.gov]
- 6. "Radiation-Induced Oral Mucositis Hamster Model Using a Linear Accelera" by Carolyn T. Jordan, Emily M. Bradford et al. [uknowledge.uky.edu]
- 7. Evaluation and validation of chemotherapy-specific diarrhoea and histopathology in rats - PMC [pmc.ncbi.nlm.nih.gov]
- 8. NF-κB as a Potential Target for the Treatment and Prevention of Mucositis - PubMed [pubmed.ncbi.nlm.nih.gov]
- 9. Transforming Growth Factor-β Mediates Intestinal Healing and Susceptibility to Injury in Vitro and in Vivo Through Epithelial Cells - PMC [pmc.ncbi.nlm.nih.gov]
- 10. cris.technion.ac.il [cris.technion.ac.il]
- 11. journals.physiology.org [journals.physiology.org]
- 12. researchgate.net [researchgate.net]
- 13. An animal model for mucositis induced by cancer chemotherapy [pubmed.ncbi.nlm.nih.gov]
- 14. mdpi.com [mdpi.com]
- 15. Voreloxin, formerly SNS-595, has potent activity against a broad panel of cancer cell lines and in vivo tumor models - PubMed [pubmed.ncbi.nlm.nih.gov]

- To cite this document: BenchChem. [Addressing mucositis as a side effect in Voreloxin animal studies]. BenchChem, [2025]. [Online PDF]. Available at: [https://www.benchchem.com/product/b1662909#addressing-mucositis-as-a-side-effect-in-voreloxin-animal-studies]

Disclaimer & Data Validity:

The information provided in this document is for Research Use Only (RUO) and is strictly not intended for diagnostic or therapeutic procedures. While BenchChem strives to provide accurate protocols, we make no warranties, express or implied, regarding the fitness of this product for every specific experimental setup.

Technical Support: The protocols provided are for reference purposes. Unsure if this reagent suits your experiment? [Contact our Ph.D. Support Team for a compatibility check]

Need Industrial/Bulk Grade? Request Custom Synthesis Quote

BenchChem

Our mission is to be the trusted global source of essential and advanced chemicals, empowering scientists and researchers to drive progress in science and industry.

Contact

Address: 3281 E Guasti Rd

Ontario, CA 91761, United States

Phone: (601) 213-4426

Email: info@benchchem.com

© 2025 BenchChem. All rights reserved.