

# A Comparative Guide to Imaging Modalities for Chondrocalcinosis Detection

**Author:** BenchChem Technical Support Team. **Date:** December 2025

## Compound of Interest

Compound Name: *Calcium pyrophosphate*

Cat. No.: *B162935*

[Get Quote](#)

For Researchers, Scientists, and Drug Development Professionals

This guide provides a comprehensive cross-validation of imaging modalities used in the detection of chondrocalcinosis, a condition characterized by the deposition of **calcium pyrophosphate** (CPP) crystals in articular cartilage. Objective comparisons of performance, supported by experimental data, are presented to aid researchers and clinicians in selecting the most appropriate imaging techniques for their specific needs.

## Comparative Performance of Imaging Modalities

The selection of an imaging modality for the detection of chondrocalcinosis is a critical decision in both clinical and research settings. The ideal technique should offer high sensitivity and specificity, be widely available, and provide clear visualization of crystal deposits. This section summarizes the quantitative performance of conventional radiography, computed tomography (CT), ultrasound (US), magnetic resonance imaging (MRI), and dual-energy computed tomography (DECT).

Imaging Modality	Sensitivity	Specificity	Key Advantages	Key Disadvantages
Conventional Radiography (CR)	40% - 70% <a href="#">[1]</a> <a href="#">[2]</a>	High	Widely available, low cost, provides a good overview of joint structures.	Low sensitivity, especially in early stages; operator dependent. <a href="#">[3]</a>
Computed Tomography (CT)	Higher than CR <a href="#">[4]</a>	High	Excellent visualization of calcifications and bone morphology. <a href="#">[5]</a>	Use of ionizing radiation, may not differentiate between crystal types.
Ultrasound (US)	86.7% - 100% <a href="#">[1]</a> <a href="#">[6]</a>	96% - 100% <a href="#">[2]</a> <a href="#">[6]</a>	Non-invasive, no ionizing radiation, real-time imaging, high sensitivity. <a href="#">[3]</a>	Highly operator-dependent, limited penetration in deeper joints.
Magnetic Resonance Imaging (MRI)	Variable (Higher with advanced sequences)	Variable	Excellent soft tissue contrast, can detect cartilage damage and inflammation.	Lower specificity for calcifications compared to CT, higher cost.
Dual-Energy CT (DECT)	90% - 100% <a href="#">[1]</a>	High	Ability to differentiate between different crystal types (e.g., CPP vs. urate). <a href="#">[3]</a>	Limited availability, higher radiation dose than CR.

## Experimental Protocols

Detailed and standardized experimental protocols are crucial for reproducible and comparable results in chondrocalcinosis research. The following are representative protocols for each major imaging modality.

## Ultrasound (US) Protocol

The OMERACT (Outcome Measures in Rheumatology) ultrasound working group has developed and validated a standardized scoring system for CPP deposition.

- Transducer: High-frequency linear transducer (10-18 MHz).
- Scanning Protocol: A targeted scanning protocol of the knees and wrists bilaterally, plus any other symptomatic joint, has shown a diagnostic accuracy of over 90%.<sup>[3]</sup> The OMERACT scoring system specifically evaluates the knees (menisci and hyaline cartilage) and the triangular fibrocartilage complex (TFCC) of the wrist.
- OMERACT Scoring System for CPPD:
  - Grade 0: No findings of CPPD.
  - Grade 1:  $\leq 3$  single spots or 1 small deposit.
  - Grade 2:  $> 3$  single spots or  $> 1$  small deposit or  $\geq 1$  larger deposit occupying  $\leq 50\%$  of the structure.
  - Grade 3: Deposits occupying  $> 50\%$  of the structure.
- Image Interpretation: Look for hyperechoic bands or spots within the cartilage. In hyaline cartilage, these often appear as a thin hyperechoic line parallel to the bone surface. In fibrocartilage, they may present as punctate or linear hyperechoic deposits.

## Computed Tomography (CT) Protocol

A standard CT protocol for the knee can be optimized to enhance the detection of chondrocalcinosis.

- Scanner: Multidetector CT (MDCT) scanner.

- Patient Positioning: Supine with the knee in a comfortable, extended position.
- Scan Parameters:
  - Tube Voltage: 120 kVp
  - Tube Current: Automated tube current modulation or a fixed mAs of 150-200.
  - Slice Thickness: 0.625 mm or 1.25 mm.
  - Reconstruction Kernel: A bone algorithm (e.g., B60 or similar) is recommended for optimal visualization of calcifications.
- Image Analysis: Multiplanar reformats (sagittal, coronal, and axial) should be reviewed. Look for linear or punctate high-attenuation deposits within the hyaline cartilage and fibrocartilage.

## Magnetic Resonance Imaging (MRI) Protocol

While not the primary modality for detecting calcifications, certain MRI sequences can be sensitive to the magnetic susceptibility effects of calcium crystals. The 3D dual-echo steady-state (DESS) sequence has shown promise.

- Scanner: 1.5T or 3T MRI scanner. A 7T scanner can offer significantly higher sensitivity.[\[7\]](#)
- Coil: Dedicated knee coil.
- Patient Positioning: Supine with the knee extended.
- Key Sequence: 3D Dual-Echo Steady-State (DESS)
  - Repetition Time (TR): ~14-17 ms
  - Echo Time (TE): ~5-6 ms
  - Flip Angle: 25-30 degrees
  - Voxel Size: High resolution (e.g., 0.4 x 0.4 x 0.7 mm)

- Image Interpretation: Chondrocalcinosis typically appears as focal areas of signal loss (hypointensity) within the cartilage on gradient-echo sequences like DESS.[5]

## Dual-Energy CT (DECT) Protocol

DECT allows for material decomposition and can differentiate CPP crystals from monosodium urate (MSU) crystals.

- Scanner: Dual-source or rapid kV-switching single-source DECT scanner.
- Acquisition Parameters:
  - Tube Voltages: Typically 80 kVp and 140 kVp (or 100 kVp and 150 kVp).
- Post-processing:
  - Software: Use dedicated DECT software for crystal analysis.
  - Material Decomposition: A three-material decomposition algorithm (e.g., water, bone, and urate or calcium) is applied.
  - Color Coding: CPP deposits are typically color-coded for easy visualization (e.g., purple or blue), distinct from the color used for urate crystals (e.g., green).
  - Analysis: Regions of interest (ROIs) are placed over the color-coded areas to confirm the presence and quantify the volume of CPP deposits. A specific DECT number ratio or effective atomic number can be used to differentiate CPP from other calcifications.

## Visualizing Experimental Workflows and Signaling Pathways

### Experimental Workflow for Imaging Modality Comparison

The following diagram illustrates a typical workflow for a cross-validation study of different imaging modalities for chondrocalcinosis detection.

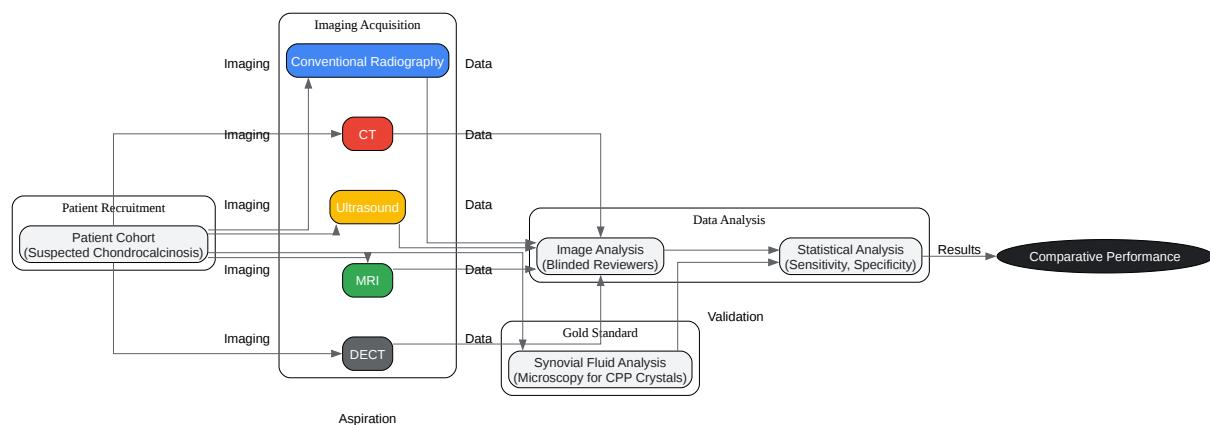

[Click to download full resolution via product page](#)

Caption: Workflow for comparing imaging modalities in chondrocalcinosis detection.

## Signaling Pathway in Chondrocalcinosis

The formation of CPP crystals is a complex process regulated by the interplay of several key proteins that control the levels of extracellular inorganic pyrophosphate (ePPi). The ANKH, ENPP1, and TNAP proteins are central to this pathway.



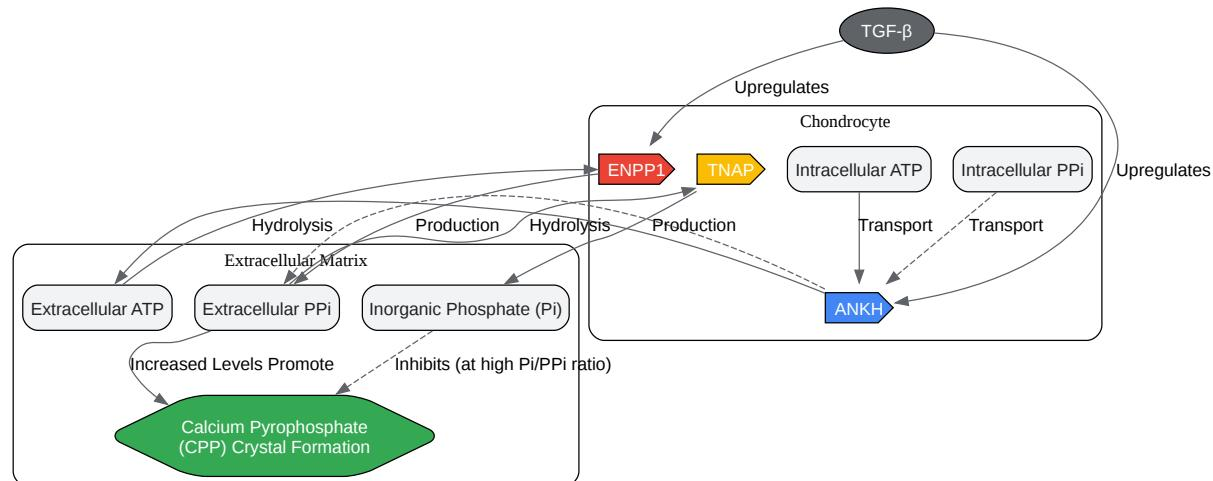

[Click to download full resolution via product page](#)

Caption: Key signaling molecules regulating extracellular pyrophosphate and CPP crystal formation.

This guide provides a foundational understanding of the comparative effectiveness and methodologies of various imaging modalities for chondrocalcinosis detection. For in-depth application, it is recommended to consult the specific literature cited and consider the unique requirements of the research or clinical question at hand.

#### Need Custom Synthesis?

BenchChem offers custom synthesis for rare earth carbides and specific isotopic labeling.

Email: [info@benchchem.com](mailto:info@benchchem.com) or [Request Quote Online](#).

## References

- 1. radiopaedia.org [radiopaedia.org]
- 2. Updates on Compositional MRI Mapping of the Cartilage: Emerging Techniques and Applications - PMC [pmc.ncbi.nlm.nih.gov]
- 3. academic.oup.com [academic.oup.com]
- 4. radsource.us [radsource.us]
- 5. researchgate.net [researchgate.net]
- 6. researchgate.net [researchgate.net]
- 7. Ultra-high resolution 3D MRI for chondrocalcinosis detection in the knee—a prospective diagnostic accuracy study comparing 7-tesla and 3-tesla MRI with CT - PMC [pmc.ncbi.nlm.nih.gov]
- To cite this document: BenchChem. [A Comparative Guide to Imaging Modalities for Chondrocalcinosis Detection]. BenchChem, [2025]. [Online PDF]. Available at: [<https://www.benchchem.com/product/b162935#cross-validation-of-imaging-modalities-for-chondrocalcinosis-detection>]

---

### Disclaimer & Data Validity:

The information provided in this document is for Research Use Only (RUO) and is strictly not intended for diagnostic or therapeutic procedures. While BenchChem strives to provide accurate protocols, we make no warranties, express or implied, regarding the fitness of this product for every specific experimental setup.

**Technical Support:** The protocols provided are for reference purposes. Unsure if this reagent suits your experiment? [[Contact our Ph.D. Support Team for a compatibility check](#)]

**Need Industrial/Bulk Grade?** [Request Custom Synthesis Quote](#)

# BenchChem

Our mission is to be the trusted global source of essential and advanced chemicals, empowering scientists and researchers to drive progress in science and industry.

## Contact

Address: 3281 E Guasti Rd  
Ontario, CA 91761, United States  
Phone: (601) 213-4426  
Email: [info@benchchem.com](mailto:info@benchchem.com)