

overcoming limitations of SPECT imaging for Trofolastat

Author: BenchChem Technical Support Team. **Date:** April 2026

Compound of Interest

Compound Name: Trofolastat
CAS No.: 1660954-70-0
Cat. No.: B15192661

[Get Quote](#)

Technical Support Center: Trofolastat SPECT Imaging

Welcome to the technical support center for **Trofolastat** (99mTc-trofolastat chloride) SPECT imaging. This resource is designed for researchers, scientists, and drug development professionals to provide guidance and troubleshooting for common challenges encountered during experiments.

Frequently Asked Questions (FAQs)

Q1: What is **Trofolastat** and how does it work for SPECT imaging?

Trofolastat is a radiopharmaceutical agent used for diagnostic imaging in prostate cancer.^{[1][2][3]} It consists of a small molecule that binds with high affinity to the Prostate-Specific Membrane Antigen (PSMA), a protein that is highly expressed on the surface of most prostate cancer cells.^{[4][5]} This molecule is labeled with Technetium-99m (99mTc), a gamma-emitting radionuclide, which allows for visualization using Single Photon Emission Computed Tomography (SPECT).^{[2][3][6]} When injected into a patient, 99mTc-trofolastat circulates in the

body and accumulates at sites of PSMA expression, enabling the detection of prostate cancer lesions.[1][2]

Q2: What are the primary limitations of using SPECT for **Trofolastat** imaging compared to PET?

While SPECT is more widely available and less expensive than Positron Emission Tomography (PET), it has some inherent limitations.[6][7] The primary limitations include:

- Lower Spatial Resolution: SPECT generally has a lower spatial resolution compared to PET, which can make it more challenging to detect very small lesions.[8]
- Lower Sensitivity: PET imaging with PSMA-targeted agents often demonstrates higher sensitivity for detecting metastatic disease, particularly at low PSA levels.[9][10][11]
- Quantitative Accuracy: Achieving accurate quantification of radiotracer uptake with SPECT can be more complex than with PET due to factors like photon attenuation and scatter.[12]

Despite these limitations, 99mTc-PSMA SPECT/CT has shown to be a useful alternative when PET/CT is not available.[7][13]

Q3: When is **Trofolastat** SPECT/CT a suitable imaging modality?

Trofolastat SPECT/CT is a valuable imaging tool in several clinical scenarios, including:

- Initial staging of high-risk prostate cancer: To determine the extent of disease before primary treatment.[1][2]
- Detecting recurrence: In patients with rising prostate-specific antigen (PSA) levels after initial therapy.[1][2]
- Assessing metastatic disease: To determine if targeted therapies against PSMA are a viable option for patients with metastatic prostate cancer.[1][2]

Troubleshooting Guide

This guide addresses specific issues that may arise during **Trofolastat** SPECT imaging experiments.

Issue 1: Poor Image Quality - Blurry or Noisy Images

Potential Cause	Troubleshooting Steps
Patient Motion	Patient movement during the long acquisition times of SPECT can cause significant blurring. [14] [15] - Ensure the patient is comfortable and immobilized as much as possible. [16] - Use motion correction software if available.
Incorrect Collimator Selection	Using a collimator that is not optimized for the energy of ^{99m}Tc (140 keV) can degrade resolution. - Use a Low-Energy High-Resolution (LEHR) collimator for optimal spatial resolution. [17]
Inadequate Counting Statistics	Too short of an acquisition time per projection can lead to noisy images. - Increase the acquisition time per view, though this may increase the risk of patient motion. - Consider using noise reduction filters during image reconstruction, but be aware that excessive filtering can blur images. [18]
Suboptimal Reconstruction Parameters	The choice of reconstruction algorithm and its parameters (e.g., number of iterations, subsets) significantly impacts image quality. [12] - Use an iterative reconstruction algorithm (e.g., OSEM) rather than filtered back-projection. - Optimize the number of iterations and subsets; too few can result in a noisy image, while too many can introduce artifacts.

Issue 2: Low Lesion Detectability

Potential Cause	Troubleshooting Steps
Low PSMA Expression	The tumor may not be expressing sufficient levels of PSMA for detection. - Correlate imaging findings with other clinical data, such as histology and PSA levels.
Small Lesion Size	The lesion may be below the spatial resolution limit of the SPECT system. [8] - While hardware limitations exist, ensure optimal imaging parameters (collimator, reconstruction) are used to maximize resolution. - Consider a complementary imaging modality like PSMA PET if available and clinically indicated. [10]
High Background Activity	Insufficient clearance of the radiotracer from surrounding tissues can obscure lesions. - Ensure the recommended uptake time between injection and imaging is followed (typically 3-6 hours). [19] [20]

Issue 3: Inaccurate Quantification of Tracer Uptake

Potential Cause	Troubleshooting Steps
Photon Attenuation	Gamma photons are absorbed and scattered within the body, leading to an underestimation of activity. - Always use CT-based attenuation correction. [12] [14] Ensure the CT scan is properly aligned with the SPECT data. [21]
Compton Scatter	Photons that have been scattered can be mis-detected, degrading contrast and quantification. - Utilize a scatter correction method, such as the dual-energy window (DEW) or triple-energy window (TEW) technique. [17] Monte Carlo-based scatter correction can also improve results. [12]
Partial Volume Effect (PVE)	For small lesions, the limited spatial resolution of SPECT causes a "spill-out" of signal into surrounding tissues, leading to an underestimation of the true activity concentration. [22] - Employ partial volume correction algorithms during image reconstruction if available. [22]

Quantitative Data Summary

The following tables summarize key quantitative data from studies involving 99mTc-**trofolastat** SPECT/CT.

Table 1: Diagnostic Performance of 99mTc-**trofolastat** SPECT/CT in Prostate Cancer

Metric	Value	Reference
Detection Rate (Patient-based)	94%	[19] [20]
Sensitivity for Primary Tumor	94.2%	[2]
Specificity for Primary Tumor	83.3%	[2]
Sensitivity for Lymph Node Involvement	50%	[19] [20]
Specificity for Lymph Node Involvement	87%	[19] [20]

Table 2: Comparison of Lesion Detection: 99mTc-PSMA SPECT/CT vs. 18F-PSMA PET/CT

Anatomical Location	Detection Rate (SPECT/CT)	Reference
Prostate	100%	[7]
Seminal Vesicles	100%	[7]
Local Regional Lymph Nodes	94%	[7]
Non-Local Regional Lymph Nodes	77%	[7]
Bone	85%	[7]
Visceral	100%	[7]

Experimental Protocols

Protocol: 99mTc-Trofolastat SPECT/CT Imaging

This protocol is a generalized summary based on published phase 2 clinical trial methodologies.[\[19\]](#)[\[20\]](#)

- Patient Preparation: No specific patient preparation such as fasting is typically required. Ensure adequate hydration.

- Radiopharmaceutical Administration:
 - Administer an intravenous injection of 740 ± 111 MBq of 99mTc-**trofolastat**.[\[19\]](#)[\[20\]](#)
- Uptake Period:
 - Allow for an uptake period of 3 to 6 hours post-injection before imaging.[\[19\]](#)[\[20\]](#)
- Image Acquisition:
 - Whole-body Scan: Acquire simultaneous anterior and posterior whole-body scans at a speed of 10 cm/min.[\[19\]](#)[\[20\]](#)
 - SPECT/CT:
 - Perform a dual-head SPECT/CT of the pelvic region.[\[19\]](#)[\[20\]](#)
 - Use a step-and-shoot acquisition mode.
 - Acquire 60-64 projections per detector head, with an acquisition time of 30 seconds per stop.[\[19\]](#)[\[20\]](#)
 - CT acquisition parameters: 130 kVp, 10–30 mAs for attenuation correction and anatomical localization.[\[19\]](#)[\[20\]](#)
- Image Reconstruction:
 - Use an iterative reconstruction algorithm (e.g., OSEM).
 - Apply corrections for attenuation (using the CT data) and scatter.
- Image Analysis:
 - Evaluate images visually for areas of abnormal uptake.
 - For semi-quantitative analysis, calculate tumor-to-background ratios (TBRs) by placing regions of interest (ROIs) over the suspected lesion and a background tissue area (e.g., gluteal muscle).[\[23\]](#)

Visualizations



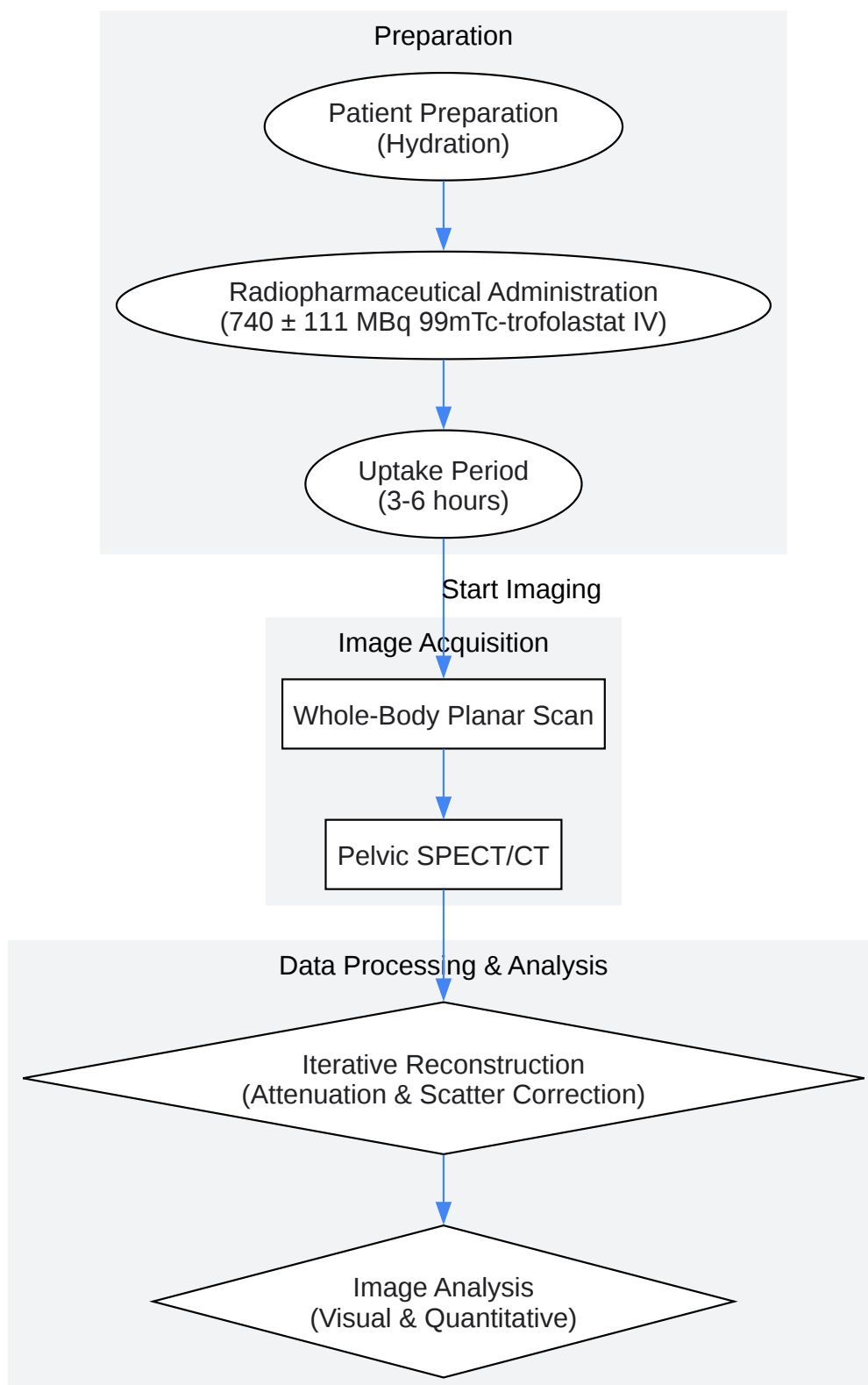

[Click to download full resolution via product page](#)

Caption: Experimental workflow for ^{99m}Tc -**trofolastat** SPECT/CT imaging.





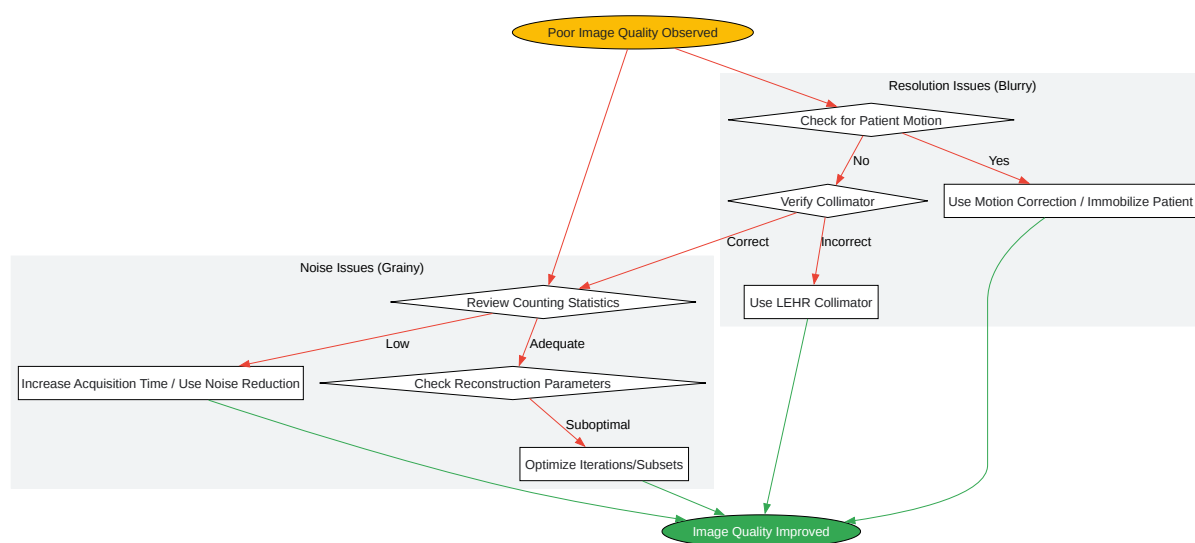

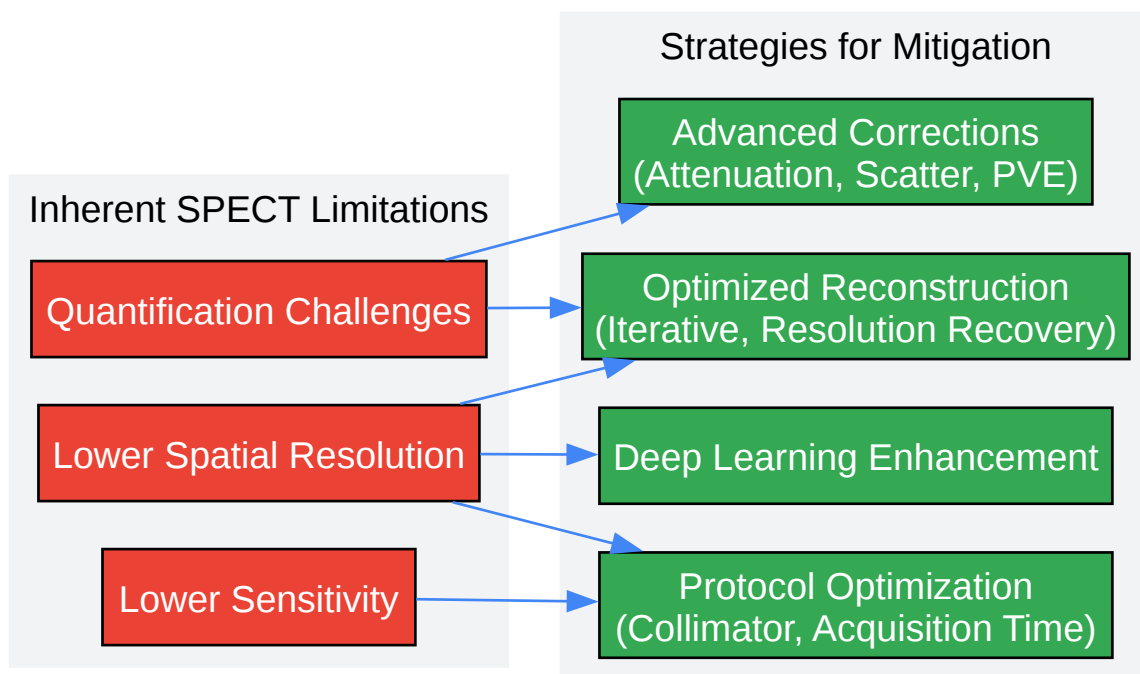

[Click to download full resolution via product page](#)

Need Custom Synthesis?

BenchChem offers custom synthesis for rare earth carbides and specific isotopic labeling.

Email: info@benchchem.com or [Request Quote Online](#).

References

- 1. MHRA approves trofolastat for prostate cancer diagnostic imaging - Medical Device Network [medicaldevice-network.com]
- 2. gov.uk [gov.uk]
- 3. openaccessgovernment.org [openaccessgovernment.org]
- 4. ascopubs.org [ascopubs.org]
- 5. ascopubs.org [ascopubs.org]
- 6. Diagnostic efficacy of [99mTc]Tc-PSMA SPECT/CT for prostate cancer: a meta-analysis - PMC [pmc.ncbi.nlm.nih.gov]
- 7. ascopubs.org [ascopubs.org]

- [8. researchgate.net \[researchgate.net\]](#)
- [9. Diagnostic Challenges in Prostate Cancer and 68Ga-PSMA PET Imaging: A Game Changer? - PMC \[pmc.ncbi.nlm.nih.gov\]](#)
- [10. Expert Insights on the Benefits and Limitations of PSMA PET Imaging for Prostate Cancer | GU Oncology Now \[guoncologynow.com\]](#)
- [11. droracle.ai \[droracle.ai\]](#)
- [12. d-nb.info \[d-nb.info\]](#)
- [13. Direct comparison of 99mTc-PSMA SPECT/CT and 68Ga-PSMA PET/CT in patients with prostate cancer - PMC \[pmc.ncbi.nlm.nih.gov\]](#)
- [14. Technical Pitfalls and Limitations of SPECT/CT - PubMed \[pubmed.ncbi.nlm.nih.gov\]](#)
- [15. researchgate.net \[researchgate.net\]](#)
- [16. appliedradiology.com \[appliedradiology.com\]](#)
- [17. Investigation of Different Factors Affecting the Quality of SPECT Images: A Simulation Study - PMC \[pmc.ncbi.nlm.nih.gov\]](#)
- [18. Improving PET spatial resolution and detectability for prostate cancer imaging - PMC \[pmc.ncbi.nlm.nih.gov\]](#)
- [19. jnm.snmjournals.org \[jnm.snmjournals.org\]](#)
- [20. jnm.snmjournals.org \[jnm.snmjournals.org\]](#)
- [21. The effects of mismatch between SPECT and CT images on quantitative activity estimation – A simulation study - PMC \[pmc.ncbi.nlm.nih.gov\]](#)
- [22. A review of state-of-the-art resolution improvement techniques in SPECT imaging - PMC \[pmc.ncbi.nlm.nih.gov\]](#)
- [23. Phase 2 Study of 99mTc-Trofolostat SPECT/CT to Identify and Localize Prostate Cancer in Intermediate- and High-Risk Patients Undergoing Radical Prostatectomy and Extended Pelvic LN Dissection - PubMed \[pubmed.ncbi.nlm.nih.gov\]](#)
- [To cite this document: BenchChem. \[overcoming limitations of SPECT imaging for Trofolostat\]. BenchChem, \[2026\]. \[Online PDF\]. Available at: \[https://www.benchchem.com/product/b15192661/docs#overcoming-limitations-of-spect-imaging-for-trofolostat\]](#)

Disclaimer & Data Validity:

The information provided in this document is for Research Use Only (RUO) and is strictly not intended for diagnostic or therapeutic procedures. While BenchChem strives to provide accurate protocols, we make no warranties, express or implied, regarding the fitness of this product for every specific experimental setup.

Technical Support: The protocols provided are for reference purposes. Unsure if this reagent suits your experiment?

Need Industrial/Bulk Grade? [Request Custom Synthesis Quote](#)

BenchChem

Our mission is to be the trusted global source of essential and advanced chemicals, empowering scientists and researchers to drive progress in science and industry.

Contact

Address: 3281 E Guasti Rd
Ontario, CA 91761, United States
Phone: (601) 213-4426
Email: info@benchchem.com

[Contact our Ph.D. Support Team for a compatibility check](#)