

# Application of Technetium Tc-99m Disofenin for Evaluating Biliary System Patency

**Author:** BenchChem Technical Support Team. **Date:** December 2025

## Compound of Interest

Compound Name: Disofenin

Cat. No.: B014549

[Get Quote](#)

Application Notes and Protocols for Researchers, Scientists, and Drug Development Professionals

## Introduction

Hepatobiliary scintigraphy, commonly known as a HIDA (Hepatobiliary Iminodiacetic Acid) scan, is a cornerstone nuclear medicine imaging modality for the functional assessment of the liver, gallbladder, and biliary ducts.[1][2][3] Technetium Tc-99m **Disofenin**, a radioactive tracer, is a key agent utilized in these scans.[4] Following intravenous administration, **Disofenin** is bound to serum albumin, transported to the liver, and taken up by hepatocytes.[2][4] It is then excreted unconjugated into the bile, allowing for the dynamic visualization and quantitative analysis of bile flow through the biliary system and into the small intestine.[2][4][5] This noninvasive technique provides crucial functional information that is often complementary to anatomical imaging modalities like ultrasound or CT scans.[2][6]

The primary applications of **Disofenin** scintigraphy include the diagnosis of acute cholecystitis, evaluation of neonatal jaundice for suspected biliary atresia, detection of bile leaks, and assessment of gallbladder motor function (biliary dyskinesia).[1][5][7][8]

## Mechanism of Action

Technetium Tc-99m **Disofenin** is an iminodiacetic acid derivative that, when complexed with the metastable radioisotope Technetium-99m (Tc-99m), acts as a tracer for hepatobiliary function.[4] The Tc-99m component emits gamma rays with a physical half-life of 6.02 hours,

which are detected by a gamma camera to generate images.[4][5] The **Disofenin** molecule itself has no pharmacological effect at the administered doses.[4] Its chemical structure facilitates active transport into hepatocytes, a process that can be competitively inhibited by high levels of bilirubin.[4][9] Once inside the hepatocytes, it is secreted into the bile canaliculi and follows the natural pathway of bile.[2][4] This allows for the sequential imaging of the liver, intrahepatic and extrahepatic bile ducts, gallbladder, and small intestine.[2]

## Physiological Pathway of Disofenin



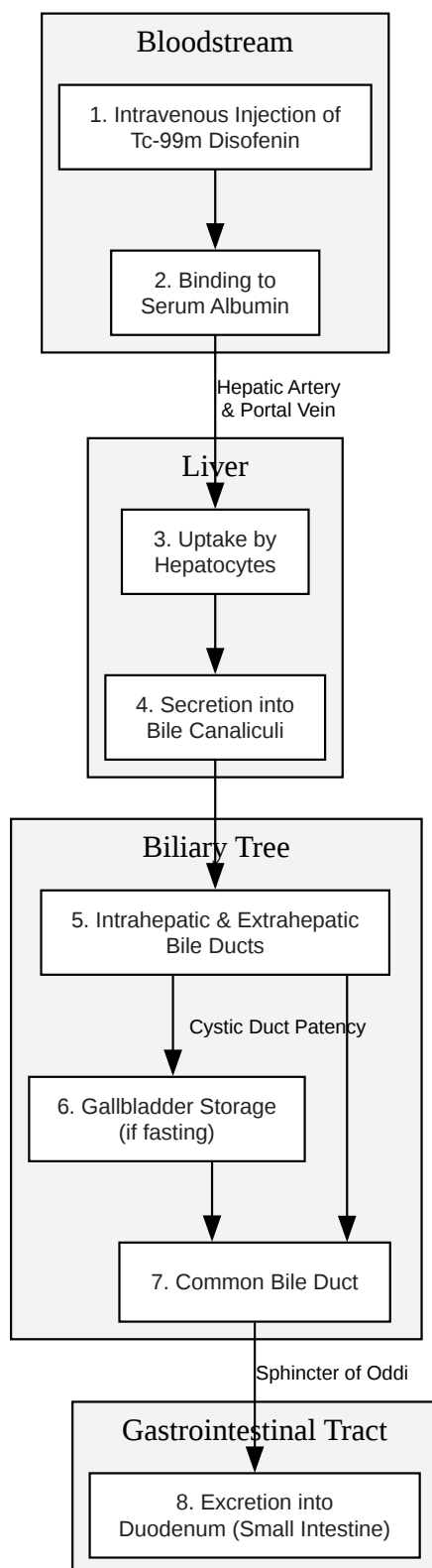

[Click to download full resolution via product page](#)

Caption: Physiological pathway of Tc-99m **Disofenin** from injection to excretion.

## Quantitative Data Summary

The diagnostic performance of hepatobiliary scintigraphy using iminodiacetic acid derivatives like **Disofenin** has been extensively studied. The following tables summarize key quantitative data for its primary applications.

Table 1: Diagnostic Accuracy for Acute Cholecystitis

Parameter	Value	Citations
Sensitivity	92.5% - 97%	<a href="#">[6]</a> <a href="#">[10]</a> <a href="#">[11]</a>
Specificity	94%	<a href="#">[6]</a> <a href="#">[10]</a>
Positive Predictive Value	92%	<a href="#">[10]</a>

Note: Sensitivity and specificity can be enhanced with pharmacologic augmentation, such as morphine administration.[\[1\]](#)[\[7\]](#)

Table 2: Diagnostic Accuracy for Biliary Atresia

Parameter	Value	Citations
Sensitivity	97% - 100%	<a href="#">[12]</a> <a href="#">[13]</a>
Specificity	43% - 82%	<a href="#">[12]</a> <a href="#">[13]</a>

Note: The absence of gut excretion is a key indicator. Specificity can be improved with phenobarbital pretreatment to enhance biliary excretion.[\[1\]](#)[\[14\]](#)[\[15\]](#)

## Experimental Protocols

The following are detailed protocols for performing hepatobiliary scintigraphy with Tc-99m **Disofenin** for common clinical indications.

### Protocol 1: Evaluation of Acute Cholecystitis

#### 1. Patient Preparation:

- The patient must be fasting for a minimum of 2-4 hours, and preferably no more than 24 hours, prior to the study.[5][8] Prolonged fasting (>24 hours) can lead to a full, static gallbladder, potentially causing a false-positive result (non-visualization).
- If the patient has been fasting for more than 24 hours, pretreatment with sincalide (a cholecystokinin analog) may be necessary to empty the gallbladder before the tracer is administered.[7]
- Opiate analgesics (e.g., morphine) should be withheld for at least 4 hours before the scan as they can cause spasm of the Sphincter of Oddi, delaying biliary drainage and mimicking obstruction.[5]

## 2. Radiopharmaceutical and Dosage:

- Agent: Technetium Tc-99m **Disofenin**.
- Adult Dose: 111–185 MBq (3–5 mCi) administered intravenously.[1][2] A higher dose may be required for patients with hyperbilirubinemia.[1][2]

## 3. Imaging Protocol:

- Instrumentation: A large-field-of-view gamma camera with a low-energy, all-purpose, or high-resolution collimator.[1]
- Patient Positioning: Supine.
- Image Acquisition:
  - Begin dynamic imaging immediately upon injection.
  - Acquire anterior images of the liver and biliary system.
  - Dynamic acquisition: 1-minute frames for 60 minutes.
  - Static images (e.g., anterior, right anterior oblique, right lateral) may also be acquired.

## 4. Pharmacologic Intervention (if required):

- Morphine Augmentation: If the gallbladder is not visualized within 30-60 minutes, but tracer is present in the common bile duct and small intestine, morphine sulfate (0.04 mg/kg or a standard 2 mg dose) may be administered intravenously.[1][7]
- Morphine induces a transient contraction of the Sphincter of Oddi, increasing pressure in the common bile duct and facilitating the filling of the gallbladder if the cystic duct is patent.[1]
- Continue imaging for an additional 30 minutes post-morphine administration.

#### 5. Interpretation of Results:

- Normal: Prompt hepatic uptake, with visualization of the gallbladder, common bile duct, and small intestine within 60 minutes.[2]
- Acute Cholecystitis: Persistent non-visualization of the gallbladder up to 4 hours post-injection (or 30 minutes post-morphine) in the presence of normal hepatic uptake and excretion into the small intestine is indicative of cystic duct obstruction.[4][16]
- Chronic Cholecystitis: May show delayed gallbladder visualization (>60 minutes) or a reduced gallbladder ejection fraction (see Protocol 3).[16]

## Protocol 2: Evaluation of Neonatal Jaundice (Suspected Biliary Atresia)

### 1. Patient Preparation:

- Phenobarbital Pretreatment: To enhance biliary excretion and increase the specificity of the test, phenobarbital (5 mg/kg/day) is administered orally in 2 divided doses for a minimum of 3-5 days prior to the scan.[1][14]
- The infant should be fasting for 2-4 hours before the study.[8]

### 2. Radiopharmaceutical and Dosage:

- Agent: Technetium Tc-99m **Disofenin** or Mebrofenin. Mebrofenin is often preferred due to its higher hepatic extraction, especially in patients with hepatic dysfunction.[1][8]

- Pediatric Dose: 1.8 MBq/kg (0.05 mCi/kg), with a minimum administered activity of 18.5 MBq (0.5 mCi).<sup>[1][2]</sup> A higher minimum dose of 37 MBq (1.0 mCi) is recommended for neonates with hyperbilirubinemia.<sup>[2]</sup>

### 3. Imaging Protocol:

- Instrumentation: As in Protocol 1.
- Image Acquisition:
  - Acquire continuous dynamic images for the first hour.
  - Obtain delayed static images at 4-6 hours and 24 hours if radiotracer is not seen in the bowel.<sup>[15][17]</sup>

### 4. Interpretation of Results:

- Biliary Atresia Excluded: Visualization of the radiotracer in the small intestine at any point during the study excludes the diagnosis of biliary atresia.<sup>[15][17]</sup>
- Biliary Atresia Suspected: Good hepatic uptake with a complete absence of excretion into the bowel on delayed images up to 24 hours is highly suggestive of biliary atresia.<sup>[14][15]</sup>
- Neonatal Hepatitis: Often characterized by poor hepatic uptake and delayed, but eventual, excretion of the tracer into the intestines.<sup>[14][15]</sup>

## Protocol 3: Gallbladder Ejection Fraction (GBEF) for Biliary Dyskinesia

### 1. Patient Preparation:

- Fasting for at least 4 hours.<sup>[5]</sup>

### 2. Radiopharmaceutical and Dosage:

- As in Protocol 1.

### 3. Imaging Protocol:

- Phase 1: Gallbladder Filling:
  - Administer Tc-99m **Disofenin** and acquire images for approximately 60 minutes, or until there is maximal filling of the gallbladder and tracer activity begins to appear in the small intestine.
- Phase 2: Cholecystokin (CCK) Stimulation:
  - Once the gallbladder is adequately filled, administer sincalide (CCK analog) intravenously. A slow infusion over 60 minutes (e.g., 0.02 µg/kg) is often preferred to minimize variability. [\[8\]](#)
- Phase 3: Ejection Fraction Imaging:
  - Acquire dynamic images for 60 minutes during and after the sincalide infusion.

#### 4. Data Analysis:

- Regions of interest (ROIs) are drawn around the gallbladder on the pre- and post-stimulation images.
- The Gallbladder Ejection Fraction (GBEF) is calculated using the following formula: 
$$\text{GBEF (\%)} = \frac{[(\text{Maximal GB counts} - \text{Background}) - (\text{Minimal GB counts} - \text{Background})]}{(\text{Maximal GB counts} - \text{Background})} \times 100$$

#### 5. Interpretation of Results:

- Normal GBEF: Varies by infusion protocol, but a GBEF greater than 33-38% is generally considered normal for a slow infusion.
- Abnormal GBEF (Biliary Dyskinesia): A low GBEF is indicative of a gallbladder motor function disorder.

## Experimental Workflow Visualization





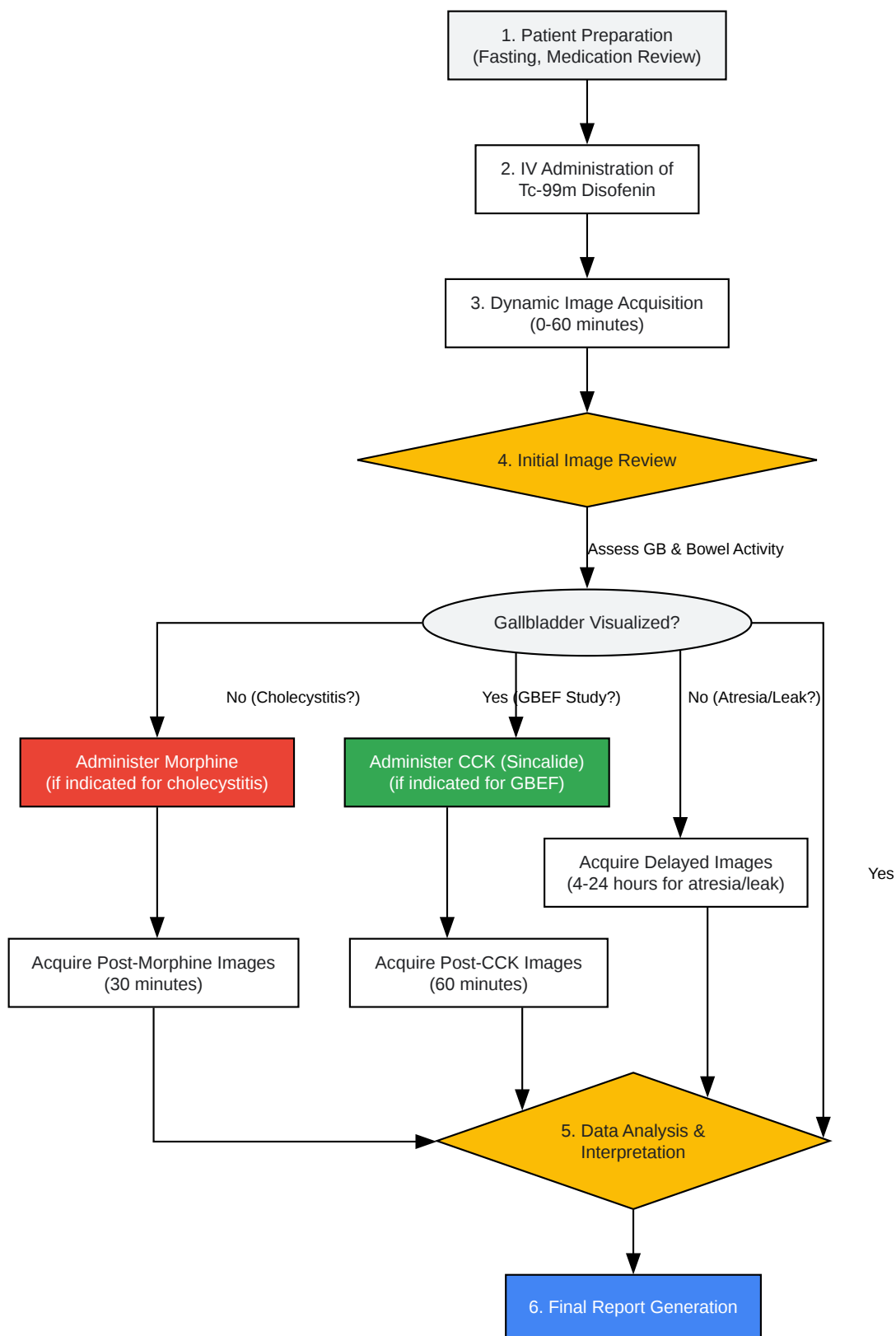

[Click to download full resolution via product page](#)

**Need Custom Synthesis?**

BenchChem offers custom synthesis for rare earth carbides and specific isotopic labeling.

Email: [info@benchchem.com](mailto:info@benchchem.com) or [Request Quote Online](#).

## References

- 1. [tech.snmjournals.org](http://tech.snmjournals.org) [[tech.snmjournals.org](http://tech.snmjournals.org)]
- 2. [tech.snmjournals.org](http://tech.snmjournals.org) [[tech.snmjournals.org](http://tech.snmjournals.org)]
- 3. [my.clevelandclinic.org](http://my.clevelandclinic.org) [[my.clevelandclinic.org](http://my.clevelandclinic.org)]
- 4. [go.drugbank.com](http://go.drugbank.com) [[go.drugbank.com](http://go.drugbank.com)]
- 5. [medfordradiology.com](http://medfordradiology.com) [[medfordradiology.com](http://medfordradiology.com)]
- 6. Noninvasive Imaging of the Biliary System Relevant to Percutaneous Interventions - PMC [[pmc.ncbi.nlm.nih.gov](http://pmc.ncbi.nlm.nih.gov)]
- 7. [radiology.wisc.edu](http://radiology.wisc.edu) [[radiology.wisc.edu](http://radiology.wisc.edu)]
- 8. [snmmi.org](http://snmmi.org) [[snmmi.org](http://snmmi.org)]
- 9. Uptake of technetium 99m hepatobiliary imaging agents by cultured rat hepatocytes - PubMed [[pubmed.ncbi.nlm.nih.gov](http://pubmed.ncbi.nlm.nih.gov)]
- 10. Acute cholecystitis: diagnosis with radionuclide angiography - PubMed [[pubmed.ncbi.nlm.nih.gov](http://pubmed.ncbi.nlm.nih.gov)]
- 11. Acute acalculous cholecystitis: sensitivity in detection using technetium-99m iminodiacetic acid cholescintigraphy - PubMed [[pubmed.ncbi.nlm.nih.gov](http://pubmed.ncbi.nlm.nih.gov)]
- 12. Diagnostic utility of hepatobiliary scintigraphy with 99mTc-DISIDA in neonatal cholestasis - PubMed [[pubmed.ncbi.nlm.nih.gov](http://pubmed.ncbi.nlm.nih.gov)]
- 13. Diagnosis of biliary atresia with radionuclide hepatobiliary imaging - PubMed [[pubmed.ncbi.nlm.nih.gov](http://pubmed.ncbi.nlm.nih.gov)]
- 14. [radiopaedia.org](http://radiopaedia.org) [[radiopaedia.org](http://radiopaedia.org)]
- 15. Thieme E-Books & E-Journals [[thieme-connect.de](http://thieme-connect.de)]
- 16. Cholescintigraphy in acute and chronic cholecystitis - PubMed [[pubmed.ncbi.nlm.nih.gov](http://pubmed.ncbi.nlm.nih.gov)]
- 17. [emedicine.medscape.com](http://emedicine.medscape.com) [[emedicine.medscape.com](http://emedicine.medscape.com)]

- To cite this document: BenchChem. [Application of Technetium Tc-99m Disofenin for Evaluating Biliary System Patency]. BenchChem, [2025]. [Online PDF]. Available at: [<https://www.benchchem.com/product/b014549#application-of-disofenin-for-evaluating-biliary-system-patency>]

---

### Disclaimer & Data Validity:

The information provided in this document is for Research Use Only (RUO) and is strictly not intended for diagnostic or therapeutic procedures. While BenchChem strives to provide accurate protocols, we make no warranties, express or implied, regarding the fitness of this product for every specific experimental setup.

**Technical Support:** The protocols provided are for reference purposes. Unsure if this reagent suits your experiment? [[Contact our Ph.D. Support Team for a compatibility check](#)]

**Need Industrial/Bulk Grade?** [Request Custom Synthesis Quote](#)

## BenchChem

Our mission is to be the trusted global source of essential and advanced chemicals, empowering scientists and researchers to drive progress in science and industry.

### Contact

Address: 3281 E Guasti Rd  
Ontario, CA 91761, United States  
Phone: (601) 213-4426  
Email: [info@benchchem.com](mailto:info@benchchem.com)