

# Technical Support Center: Mebrolfenin Hepatobiliary Scintigraphy

**Author:** BenchChem Technical Support Team. **Date:** December 2025

## Compound of Interest

Compound Name: *Technetium Tc 99m mebrolfenin*

Cat. No.: *B1243543*

[Get Quote](#)

This technical support center provides troubleshooting guides and frequently asked questions (FAQs) to assist researchers, scientists, and drug development professionals in addressing common artifacts and issues encountered during mebrolfenin hepatobiliary scintigraphy experiments.

## Troubleshooting Guides

This section provides solutions to specific problems that may arise during a mebrolfenin hepatobiliary scan.

### Issue 1: Non-visualization of the Gallbladder within 60 Minutes

- Question: Why is the gallbladder not visible within the first hour of imaging, and how can this be addressed?
  - Answer: Non-visualization of the gallbladder within 60 minutes is a common issue that can arise from several factors. The primary reason is often an obstruction of the cystic duct, which is indicative of acute cholecystitis.<sup>[1]</sup> However, several other conditions can lead to a false-positive result.<sup>[2]</sup>
    - Troubleshooting Steps:
      - Verify Patient Preparation: Ensure the patient has adhered to the correct fasting protocol. Adults should fast for a minimum of 2-6 hours, while children require a 2-4

hour fast, and infants for 2 hours.[3][4] Prolonged fasting (over 24 hours) can also prevent gallbladder filling.[1][2]

- Pharmacological Intervention (Morphine): If the gallbladder is not visualized after 60 minutes and there is radiotracer activity in the small bowel, morphine sulfate can be administered intravenously (0.04 mg/kg or a standard 2 mg dose).[2] Morphine constricts the sphincter of Oddi, increasing pressure in the common bile duct and promoting the flow of the radiotracer into a patent cystic duct.[1] Visualization of the gallbladder within 30-60 minutes after morphine administration suggests chronic cholecystitis rather than acute obstruction.[2]
- Delayed Imaging: Continue acquiring images for up to 4 hours. Delayed visualization may indicate chronic cholecystitis.[1][2]

#### Issue 2: False-Positive Results for Acute Cholecystitis

- Question: What factors can lead to a false-positive diagnosis of acute cholecystitis (non-visualization of the gallbladder)?
- Answer: A false-positive result, where the gallbladder is not visualized in the absence of acute cholecystitis, can be caused by several physiological and patient-related factors.[2]
  - Common Causes and Solutions:
    - Improper Fasting: Fasting for less than 2-4 hours or for more than 24 hours can result in non-visualization.[2]
    - Solution: Strictly adhere to fasting guidelines. For patients on total parenteral nutrition (TPN) or who have been fasting for an extended period, pre-treatment with sincalide (a cholecystokinin analog) 30-60 minutes before the scan can empty the viscous bile from the gallbladder, allowing it to fill with the radiotracer.[1]
  - Severe Hepatocellular Disease: Impaired liver function can lead to poor uptake and excretion of mebrofenin, preventing visualization of the biliary system.[1][2]
  - Solution: Assess liver function tests prior to the scan. Mebrofenin is preferred over other tracers in patients with moderate to severe hepatic dysfunction due to its higher

hepatic extraction.[5] However, in cases of severe disease, the scan may not be diagnostic.

- High-Grade Common Bile Duct Obstruction: A blockage in the common bile duct can prevent the radiotracer from reaching the gallbladder.[1][2]
- Recent Opiate Use: Medications like morphine can cause spasm of the sphincter of Oddi, mimicking an obstruction.[1]
- Solution: Discontinue opiates for at least 6 hours before the scan.[1]

#### Issue 3: Artifacts Related to Radiopharmaceutical and Imaging Technique

- Question: What technical issues can cause artifacts in the acquired images?
- Answer: Technical factors related to the radiopharmaceutical and the imaging process can introduce artifacts.
  - Potential Problems and Recommendations:
    - Radiopharmaceutical Degradation: The stability of  $^{99m}\text{Tc}$ -mebrofenin decreases over time. A significant delay between radiolabeling and administration can lead to an underestimation of liver function.[6][7]
    - Recommendation: Administer the radiopharmaceutical as close to the time of preparation as possible, preferably within one hour.[6][7]
  - Motion Artifacts: Patient movement during the scan can blur the images and make interpretation difficult.
    - Recommendation: Ensure the patient is comfortable and still during the acquisition. Motion correction software can be applied if available.[7]
  - Compton Scatter: Photons scattered at a small angle can be recorded and create artificial hot spots, potentially obscuring or mimicking pathology.[8]
  - Recommendation: Use appropriate energy window settings and collimators to minimize the detection of scattered photons.

## Frequently Asked Questions (FAQs)

- Q1: What is the standard patient preparation protocol for a mebrofenin hepatobiliary scan?
  - A1: Proper patient preparation is crucial for accurate results. Adults should fast for a minimum of 2-6 hours, children for 2-4 hours, and infants for 2 hours.[3][4] Prolonged fasting beyond 24 hours should be avoided as it can alter biliary kinetics.[6][7] Patients on TPN may require pre-treatment with sinalcide.[1] It is also important to record any recent use of opioid pain relievers.[9]
- Q2: What is a false-negative result in mebrofenin scintigraphy and what can cause it?
  - A2: A false-negative scan occurs when the gallbladder is visualized despite the presence of acute cholecystitis. This is a rare event but can be caused by factors such as a loop of bowel mimicking the gallbladder, acute acalculous cholecystitis, a bile leak from a gallbladder perforation, or congenital abnormalities.[2]
- Q3: When is delayed imaging necessary and for how long?
  - A3: Delayed imaging is required if the gallbladder is not visualized at 1 hour, if a common duct obstruction is suspected, or in cases of suspected biliary atresia or bile leak.[2] Images can be acquired for up to 4 hours, and in some cases, 18 to 24-hour delayed images may be necessary, particularly in neonates with hyperbilirubinemia.[2][5]
- Q4: Can anatomical variations affect the interpretation of the scan?
  - A4: Yes, anatomical variations, such as those seen in biliary atresia splenic malformation (BASM) syndrome, can make interpretation challenging. For instance, an anomalous liver lobe could be mistaken for the gallbladder.[10] Therefore, it is important to correlate the scintigraphy findings with other imaging modalities.[10]

## Quantitative Data Summary

The following tables summarize key quantitative data related to mebrofenin hepatobiliary scintigraphy.

Table 1: Diagnostic Accuracy of Hepatobiliary Imaging for Acute Cholecystitis

Metric	Value
Sensitivity	95% to 98%
Specificity	90%
Sensitivity for Acute Acalculous Cholecystitis	~80%
[2]	

Table 2: Patient Fasting Guidelines

Patient Group	Recommended Fasting Duration
Adults	Minimum of 2-4 hours, preferably 6 hours
Children	2-4 hours
Infants	2 hours
[3][4]	

Table 3: Radiopharmaceutical Dosage

Patient Group	99mTc-Mebrofenin Dose
Adults	111–185 MBq (3–5 mCi)
Adults with Hyperbilirubinemia	111-370 MBq (3-10 mCi)
Infants and Children	1.8 MBq/kg (0.05 mCi/kg)
Neonates (Minimum Dose)	18.5 MBq (0.5 mCi) to 37 MBq (1.0 mCi)
[4][5]	

## Experimental Protocols

### Standard Mebrofenin Hepatobiliary Scintigraphy Protocol

- Patient Preparation:

- Ensure the patient has fasted according to the guidelines in Table 2.[3][4]
- Discontinue any opioid medications at least 6 hours prior to the scan.[1]
- For infants suspected of having biliary atresia, pre-treatment with phenobarbital (5 mg/kg/day) for 3-5 days may be administered to enhance biliary excretion.[5]
- Radiopharmaceutical Administration:
  - Administer the appropriate dose of 99mTc-mebrofenin intravenously as a bolus injection, followed by a saline flush.[4][7]
- Image Acquisition:
  - Position the patient in a supine position under a large-field-of-view gamma camera equipped with a low-energy, all-purpose, or high-resolution collimator.[4][5]
  - Begin dynamic image acquisition immediately after injection. A typical protocol includes:
    - Blood Flow Phase (Optional): 60-second dynamic imaging.[2]
    - Hepatocyte Uptake and Excretion Phase: Continuous dynamic acquisition for 60 minutes (e.g., 1 frame per minute).[4][5]
  - If the gallbladder is not visualized by 60 minutes, delayed imaging for up to 4 hours may be performed.[2]
  - In cases of non-visualization at 60 minutes, morphine may be administered intravenously, followed by an additional 30-60 minutes of imaging.[2]
  - Additional views, such as right anterior oblique or right lateral, can help separate the gallbladder and common bile duct from adjacent structures.[2]

## Visualizations

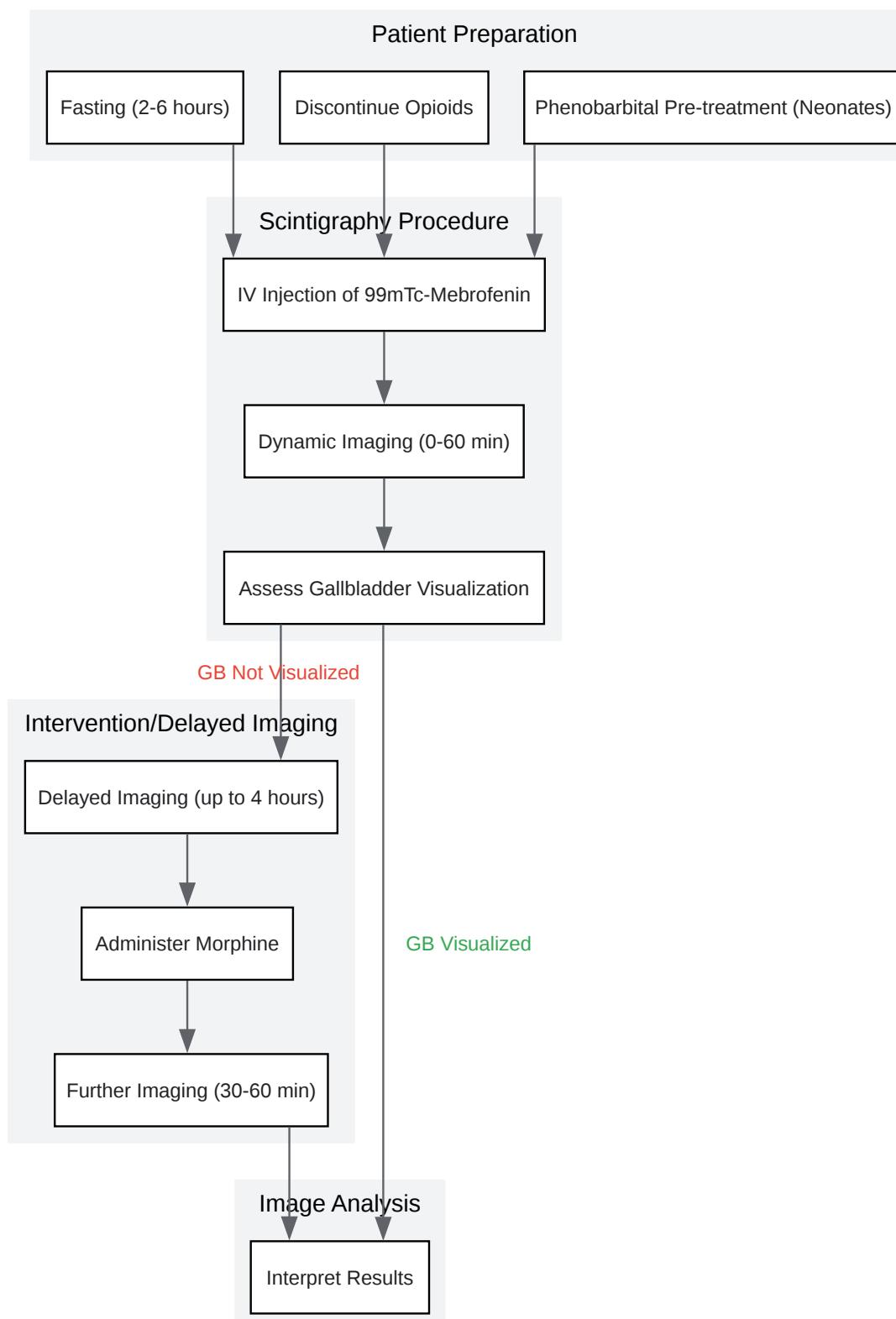

[Click to download full resolution via product page](#)

Caption: Standard experimental workflow for mebrofenin hepatobiliary scintigraphy.

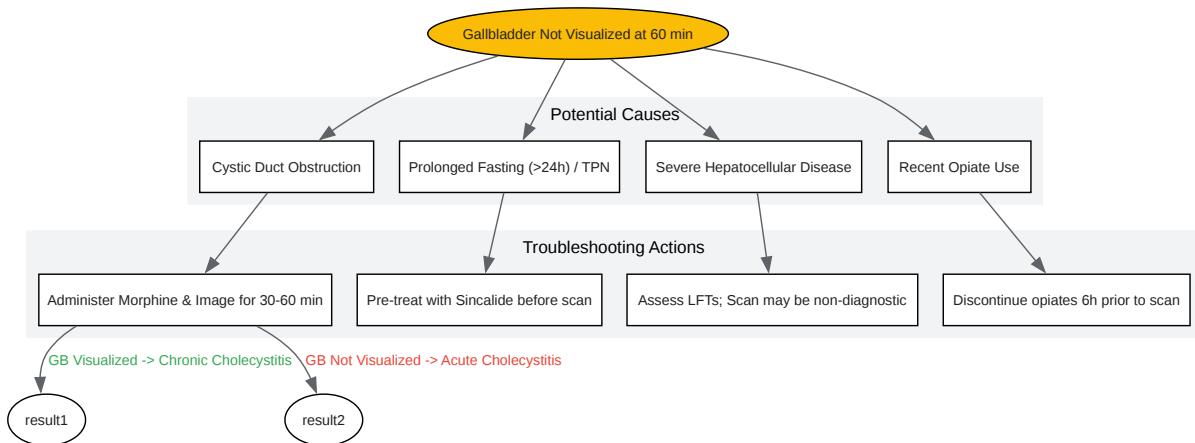

[Click to download full resolution via product page](#)

Caption: Troubleshooting logic for non-visualization of the gallbladder.

#### Need Custom Synthesis?

BenchChem offers custom synthesis for rare earth carbides and specific isotopic labeling.

Email: [info@benchchem.com](mailto:info@benchchem.com) or [Request Quote Online](#).

## References

- 1. [benchchem.com](http://benchchem.com) [benchchem.com]
- 2. [tech.snmjournals.org](http://tech.snmjournals.org) [tech.snmjournals.org]
- 3. [cdn.ymaws.com](http://cdn.ymaws.com) [cdn.ymaws.com]
- 4. [benchchem.com](http://benchchem.com) [benchchem.com]
- 5. [tech.snmjournals.org](http://tech.snmjournals.org) [tech.snmjournals.org]

- 6. snmmi.org [snmmi.org]
- 7. researchgate.net [researchgate.net]
- 8. mirt.tsnmjournals.org [mirt.tsnmjournals.org]
- 9. benchchem.com [benchchem.com]
- 10. Potential Pitfalls on the 99mTc-Mebrofenin Hepatobiliary Scintigraphy in a Patient with Biliary Atresia Splenic Malformation Syndrome - PMC [pmc.ncbi.nlm.nih.gov]
- To cite this document: BenchChem. [Technical Support Center: Mebrofenin Hepatobiliary Scintigraphy]. BenchChem, [2025]. [Online PDF]. Available at: [\[https://www.benchchem.com/product/b1243543#artifacts-in-mebrofenin-hepatobiliary-scintigraphy\]](https://www.benchchem.com/product/b1243543#artifacts-in-mebrofenin-hepatobiliary-scintigraphy)

---

**Disclaimer & Data Validity:**

The information provided in this document is for Research Use Only (RUO) and is strictly not intended for diagnostic or therapeutic procedures. While BenchChem strives to provide accurate protocols, we make no warranties, express or implied, regarding the fitness of this product for every specific experimental setup.

**Technical Support:** The protocols provided are for reference purposes. Unsure if this reagent suits your experiment? [\[Contact our Ph.D. Support Team for a compatibility check\]](#)

**Need Industrial/Bulk Grade?** [Request Custom Synthesis Quote](#)

## BenchChem

Our mission is to be the trusted global source of essential and advanced chemicals, empowering scientists and researchers to drive progress in science and industry.

### Contact

Address: 3281 E Guasti Rd  
Ontario, CA 91761, United States  
Phone: (601) 213-4426  
Email: [info@benchchem.com](mailto:info@benchchem.com)