

# Technical Support Center: 2-Iodohippuric Acid Renal Scans

**Author:** BenchChem Technical Support Team. **Date:** January 2026

## Compound of Interest

Compound Name: **2-Iodohippuric acid**

Cat. No.: **B127232**

[Get Quote](#)

Welcome to the technical support center for **2-Iodohippuric acid** (OIH) renal scans. This guide is designed for researchers, scientists, and drug development professionals to provide in-depth troubleshooting advice and answers to frequently asked questions. As a Senior Application Scientist, my goal is to provide you with not only procedural steps but also the underlying scientific principles to empower you to overcome common challenges and ensure the integrity of your experimental results.

## Troubleshooting Guide: Artifacts in OIH Renal Scans

This section addresses specific artifacts that can compromise the quality and interpretation of your **2-Iodohippuric acid** renal scan data. Each issue is presented in a question-and-answer format, detailing the causes and providing actionable solutions.

### Question 1: Why is there unexpected uptake in the thyroid and stomach, and how can I prevent it?

Answer:

Unexpected radiotracer activity in the thyroid and stomach is a classic indicator of free radioiodide contamination in your **2-Iodohippuric acid** preparation.[\[1\]](#)[\[2\]](#) The stomach's mucosal cells and the thyroid's sodium-iodide symporter actively trap free iodide, leading to this

artifactual distribution.<sup>[1]</sup> This not only obscures the view of the left kidney but also invalidates quantitative analysis, as the measured renal uptake will be artificially low.<sup>[3]</sup>

Causality and Prevention:

The bond between the iodine isotope ( $^{131}\text{I}$  or  $^{123}\text{I}$ ) and the hippuran molecule can break down due to factors like improper storage, exposure to light, or suboptimal pH during preparation.<sup>[2]</sup>

Step-by-Step Troubleshooting Protocol:

- Assess Radiochemical Purity: Before patient administration, the radiochemical purity (RCP) of your OIH preparation must be verified.<sup>[4][5]</sup> Thin-layer chromatography (TLC) is a standard method for this.<sup>[6][7][8]</sup> The acceptance limit for free radioiodide is typically less than 4%.<sup>[7][8]</sup>
- Review Preparation and Storage: Ensure that the OIH kits are stored according to the manufacturer's instructions. The pH of the final preparation should be within the recommended range of 6.0 to 8.5 for  $^{131}\text{I}$ -OIH.<sup>[7]</sup>
- Implement Quality Control: Regular quality control checks on your radiopharmaceutical preparations are mandatory to ensure they meet established standards before use.<sup>[4][5]</sup>

## Question 2: The renogram shows a continuously rising curve with no excretion phase. What does this indicate and how should I proceed?

Answer:

A continuously rising renogram curve without a distinct excretory phase is a strong indicator of a urinary tract obstruction.<sup>[9][10]</sup> However, it can also be mimicked by severe dehydration, a full bladder causing backpressure, or a non-functioning kidney.

Causality and Troubleshooting Workflow:

The renogram plots the time-activity of the radiotracer within the kidney. A normal renogram has three phases: vascular transit, tubular uptake, and excretion. An obstruction physically

blocks the outflow of urine, causing the radiotracer to accumulate in the renal pelvis, resulting in a continuously rising curve.[11]

## Workflow for Investigating a Rising Renogram Curve



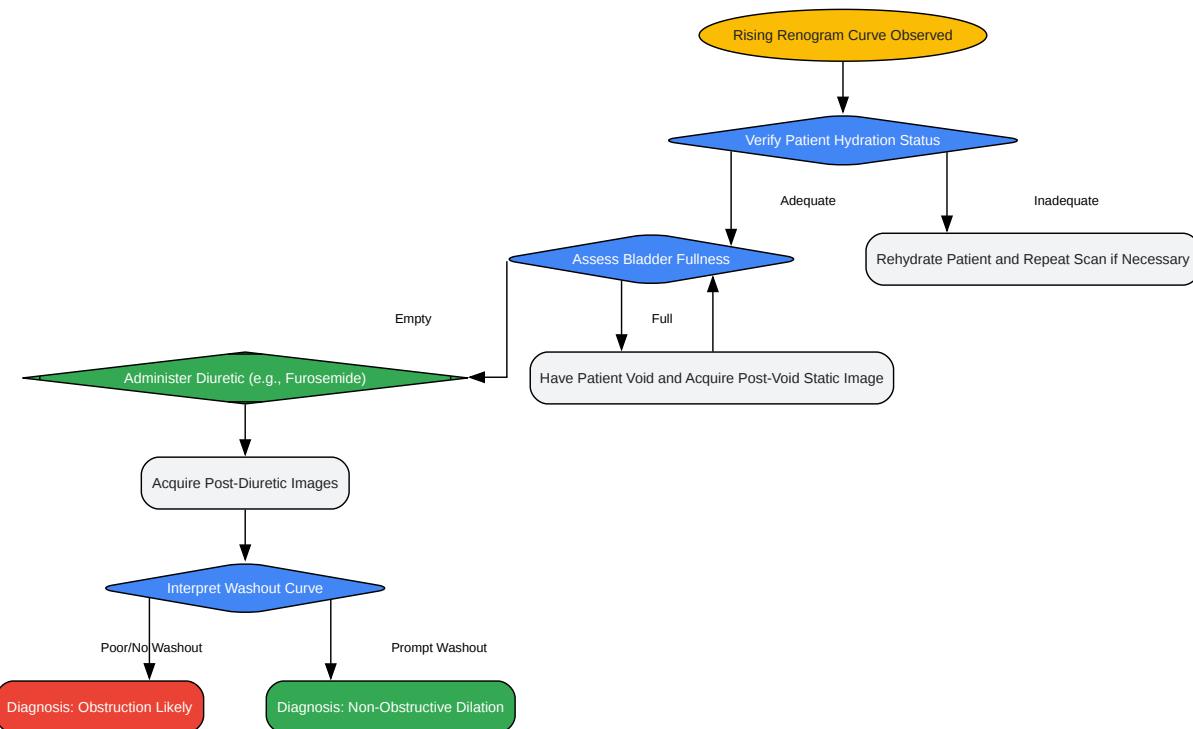

[Click to download full resolution via product page](#)

Caption: Troubleshooting workflow for a rising renogram curve.

**Detailed Steps:**

- Verify Patient Hydration: Dehydration can significantly delay radiotracer excretion and mimic an obstructive pattern.[10] Ensure the patient was well-hydrated before the scan, typically with 5-10 mL/kg of oral fluids 30-60 minutes prior.[12][13]
- Check for Bladder Fullness: A full bladder can cause reflux and delayed upper tract emptying.[14] A post-void static image should be acquired to see if drainage improves.[15]
- Administer a Diuretic: If hydration and bladder emptying are ruled out as causes, administering a diuretic like furosemide is the next step.[10][16] This is the basis of diuretic renography.
  - Prompt Washout: If the tracer washes out quickly after the diuretic, it suggests a non-obstructive dilation (a "reservoir effect").[17]
  - No or Poor Washout: If the tracer remains in the collecting system, it confirms a mechanical obstruction.[9]

**Question 3: Why does the kidney appear smaller or have a distorted shape in the images?****Answer:**

Apparent changes in kidney size or shape can be caused by several factors, including patient positioning, kidney mobility (ptosis), and the presence of overlying structures.

**Common Causes and Solutions:**

Artifact Cause	Explanation	Troubleshooting/Prevention
Patient Movement	Motion during the scan can blur the kidney outlines, making them appear distorted or ill-defined.	Instruct the patient to remain as still as possible. Use immobilization devices if necessary, especially for pediatric patients.
Renal Ptosis (Mobile Kidney)	Kidneys can move downwards when a patient is in an upright position. If imaging is performed in different positions (e.g., supine vs. upright), the kidney's orientation to the camera changes, which can foreshorten its appearance. <a href="#">[1]</a>	For consistent assessment of renal size, always perform imaging in the same patient position, preferably prone or supine. <a href="#">[1]</a>
Incorrect Collimator	Using a low-energy collimator with a high-energy isotope like $^{131}\text{I}$ (364 keV) will result in septal penetration, leading to image degradation and loss of resolution. <a href="#">[1]</a> <a href="#">[18]</a>	Always match the collimator to the energy of the radionuclide being used. For $^{131}\text{I}$ -OIH, a high-energy collimator is required. For $^{123}\text{I}$ -OIH (159 keV), a low-energy, high-resolution (LEHR) collimator is appropriate. <a href="#">[18]</a>
Overlying Organ Activity	In cases of severe renal impairment, there can be increased hepatobiliary excretion of OIH, causing the liver to be visualized, which may obscure the right kidney. <a href="#">[1]</a> <a href="#">[8]</a>	Delayed imaging may help differentiate liver from kidney activity as the tracer clears from the liver.

## Frequently Asked Questions (FAQs)

1. What is the role of patient hydration in OIH renal scans? Proper hydration is critical for a diagnostic quality scan.[\[19\]](#) Good hydration ensures a high urine flow rate, which is necessary

for the prompt transit of the radiotracer through the kidneys. Dehydration can cause delayed parenchymal transit and excretion, potentially being misinterpreted as renal dysfunction or obstruction.[10] The standard recommendation is for patients to drink 5-10 mL/kg of water 30-60 minutes before the scan.[12][13]

2. Should patients stop any medications before their scan? Yes, certain medications can interfere with the results. Diuretics should be withheld on the morning of the examination to ensure the kidneys respond appropriately to the administered diuretic during the scan.[9][12] Antihypertensive medications like ACE inhibitors may also need to be stopped, particularly if the scan is for evaluating renovascular hypertension.[13]

3. What is the difference between using  $^{131}\text{I}$ -OIH and  $^{123}\text{I}$ -OIH? The choice of iodine isotope affects image quality and radiation dose.

Feature	$^{131}\text{I}$ -OIH	$^{123}\text{I}$ -OIH
Gamma Energy	364 keV (high)[18]	159 keV (optimal for gamma cameras)[18]
Image Quality	Poorer resolution due to high energy[11]	High-quality images[20]
Radiation Dose	Higher, due to beta particle emission and longer half-life (8 days)[18]	Lower, due to shorter half-life (13 hours) and no beta emission[18]
Availability	More widely available	Less available and more expensive due to cyclotron production[18]

Due to its superior imaging characteristics and lower radiation dose,  $^{123}\text{I}$ -OIH is generally preferred when available.[18][20]

4. How is a diuretic administered during the scan, and why? A diuretic, most commonly furosemide, is administered intravenously to differentiate between a mechanical obstruction and a non-obstructive, dilated collecting system.[12][16] By increasing urine flow, a dilated but unobstructed system will show a rapid washout of the radiotracer. An obstructed system will fail to wash out.[17] The timing of the furosemide injection can vary (e.g., 20 minutes after the

tracer, known as the F+20 protocol).[13] The standard adult dose is 40 mg, but this may be increased in patients with impaired renal function.[15]

5. What are the key quality control tests for **2-Iodohippuric acid**? The most critical quality control test is for radiochemical purity. This ensures that the radioiodine is bound to the hippuran molecule and is not present as free iodide.[3][5] This is typically performed using thin-layer chromatography (TLC).[6][7] The final product should also be visually inspected for any particulate matter and its pH should be verified to be within the acceptable range.[2]

#### Need Custom Synthesis?

BenchChem offers custom synthesis for rare earth carbides and specific isotopic labeling.

Email: [info@benchchem.com](mailto:info@benchchem.com) or [Request Quote Online](#).

## References

- 1. scholarscompass.vcu.edu [scholarscompass.vcu.edu]
- 2. scholarscompass.vcu.edu [scholarscompass.vcu.edu]
- 3. Iodine-131 Hippuran for the estimation of renal plasma flow: requirements for radiochemical purity - PubMed [pubmed.ncbi.nlm.nih.gov]
- 4. Quality control on radiochemical purity in Technetium-99m radiopharmaceuticals labelling: three years of experience on 2280 procedures - PMC [pmc.ncbi.nlm.nih.gov]
- 5. pharmacyce.unm.edu [pharmacyce.unm.edu]
- 6. 99mTc(CO)3-Nitrilotriacetic Acid: A New Renal Radiopharmaceutical Showing Pharmacokinetic Properties in Rats Comparable to Those of 131I-OIH - PMC [pmc.ncbi.nlm.nih.gov]
- 7. richtlijnendatabase.nl [richtlijnendatabase.nl]
- 8. richtlijnendatabase.nl [richtlijnendatabase.nl]
- 9. southgeorgiaradiology.com [southgeorgiaradiology.com]
- 10. Nuclear Renal Scan - StatPearls - NCBI Bookshelf [ncbi.nlm.nih.gov]
- 11. SNMMI Procedure Standard/EANM Practice Guideline for Diuretic Renal Scintigraphy in Adults With Suspected Upper Urinary Tract Obstruction 1.0 - PMC [pmc.ncbi.nlm.nih.gov]

- 12. Diuretic Renal Scintigraphy Protocol Considerations | Journal of Nuclear Medicine Technology [tech.snmjournals.org]
- 13. Full Document Preview [gravitas.acr.org]
- 14. radiology.wisc.edu [radiology.wisc.edu]
- 15. rcnm.tums.ac.ir [rcnm.tums.ac.ir]
- 16. tech.snmjournals.org [tech.snmjournals.org]
- 17. tech.snmjournals.org [tech.snmjournals.org]
- 18. ortho-Iodohippuric acid - Wikipedia [en.wikipedia.org]
- 19. nephroscan.com [nephroscan.com]
- 20. pubs.rsna.org [pubs.rsna.org]
- To cite this document: BenchChem. [Technical Support Center: 2-Iodohippuric Acid Renal Scans]. BenchChem, [2026]. [Online PDF]. Available at: [https://www.benchchem.com/product/b127232#avoiding-artifacts-in-2-iodohippuric-acid-renal-scans]

---

**Disclaimer & Data Validity:**

The information provided in this document is for Research Use Only (RUO) and is strictly not intended for diagnostic or therapeutic procedures. While BenchChem strives to provide accurate protocols, we make no warranties, express or implied, regarding the fitness of this product for every specific experimental setup.

**Technical Support:** The protocols provided are for reference purposes. Unsure if this reagent suits your experiment? [\[Contact our Ph.D. Support Team for a compatibility check\]](#)

**Need Industrial/Bulk Grade?** [Request Custom Synthesis Quote](#)

# BenchChem

Our mission is to be the trusted global source of essential and advanced chemicals, empowering scientists and researchers to drive progress in science and industry.

## Contact

Address: 3281 E Guasti Rd  
Ontario, CA 91761, United States  
Phone: (601) 213-4426  
Email: [info@benchchem.com](mailto:info@benchchem.com)