

# A Comparative Guide: 99mTc-MDP vs. 18F-FDG PET/CT in Skeletal Malignancy

**Author:** BenchChem Technical Support Team. **Date:** December 2025

## Compound of Interest

Compound Name: 99mTc-Methylene diphosphonate

Cat. No.: B1257127

[Get Quote](#)

For Researchers, Scientists, and Drug Development Professionals

The accurate detection and staging of skeletal malignancies are paramount for effective treatment planning and patient prognosis. For decades, Technetium-99m methylene diphosphonate (99mTc-MDP) bone scintigraphy has been the cornerstone of skeletal imaging. However, the advent of 18F-Fluorodeoxyglucose Positron Emission Tomography/Computed Tomography (18F-FDG PET/CT) has introduced a powerful alternative. This guide provides an objective, data-driven comparison of these two imaging modalities in the context of skeletal malignancy, offering insights into their performance, underlying mechanisms, and procedural protocols.

## Data Presentation: Performance in Detecting Skeletal Metastases

The diagnostic accuracy of an imaging technique is critical for clinical decision-making. The following table summarizes the performance of 99mTc-MDP and 18F-FDG PET/CT in detecting bone metastases across various studies.

Cancer Type	Imaging Modality	Analysis Level	Sensitivity (%)	Specificity (%)	Accuracy (%)	Reference
Head and Neck Cancer	18F-FDG PET/CT	Patient	100	100	100	<a href="#">[1]</a>
99mTc-MDP Bone Scan	Patient	88	98	96	<a href="#">[1]</a>	
Small Cell Lung Cancer	18F-FDG PET/CT	Patient	100	-	-	<a href="#">[2]</a>
99mTc-MDP Bone Scan	Patient	37	-	-	<a href="#">[2]</a>	
18F-FDG PET/CT	Lesion	87	-	-	<a href="#">[2]</a>	
99mTc-MDP Bone Scan	Lesion	29	-	-	<a href="#">[2]</a>	
General Cancer Patients	18F-FDG PET/CT	Patient	97.1	-	-	<a href="#">[3]</a>
99mTc-MDP Bone Scan	Patient	85.7	-	-	<a href="#">[3]</a>	
18F-FDG PET/CT	Lesion	92.3	-	-	<a href="#">[3]</a>	
99mTc-MDP Bone Scan	Lesion	70.1	-	-	<a href="#">[3]</a>	

Lung Cancer	18F-FDG PET	Patient	96	-	-	[4]
99mTc-MDP Bone Scan	Patient	87	-	-	[4]	

#### Key Observations:

Across multiple studies and cancer types, 18F-FDG PET/CT consistently demonstrates higher sensitivity in detecting bone metastases compared to 99mTc-MDP bone scintigraphy.[1][2][3][4] This is attributed to its ability to detect the metabolic activity of tumor cells, often before anatomical changes are visible. In a study on head and neck cancer, 18F-FDG PET/CT achieved 100% sensitivity, specificity, and accuracy, outperforming the 99mTc-MDP bone scan.[1] Similarly, for small cell lung cancer, 18F-FDG PET/CT showed a significantly higher detection rate for bone metastases.[2]

## Signaling Pathways and Uptake Mechanisms

The differing biological principles behind each tracer underpin their diagnostic performance.

### 18F-FDG Uptake in Malignant Cells

18F-FDG is a glucose analog, and its uptake is a marker of cellular glucose metabolism.[5] Malignant cells often exhibit increased glycolysis, a phenomenon known as the "Warburg effect," leading to higher uptake of 18F-FDG compared to normal tissues.[6] The process involves transport into the cell via glucose transporters (GLUTs) and subsequent phosphorylation by hexokinase.[7][8] Once phosphorylated, 18F-FDG-6-phosphate is trapped within the cell, as it cannot be further metabolized.[7][8]

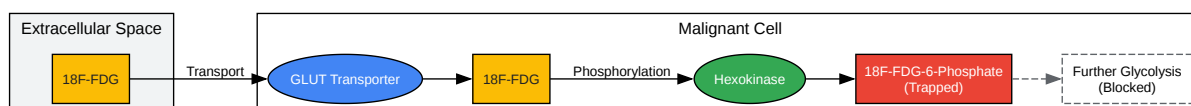

[Click to download full resolution via product page](#)

<sup>18</sup>F-FDG uptake and metabolic trapping in a cancer cell.

## <sup>99m</sup>Tc-MDP Uptake in Bone

In contrast, <sup>99m</sup>Tc-MDP uptake is related to bone turnover and blood flow.[9] The diphosphonate component (MDP) has a high affinity for the mineral phase of bone, specifically the hydroxyapatite crystals.[9] It localizes in areas of active bone formation and remodeling, a process known as chemisorption.[9][10] Therefore, increased uptake is seen in response to bone injury or repair, which is often stimulated by the presence of metastatic tumor cells.



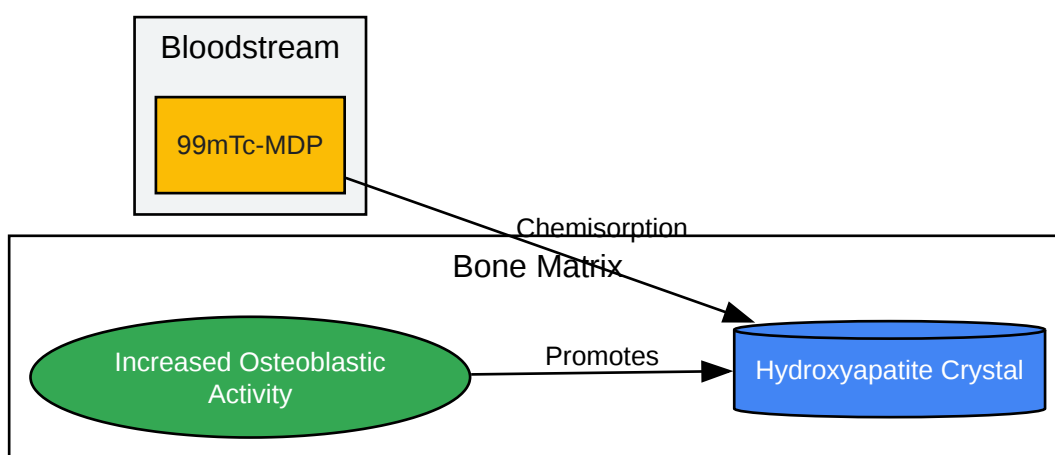

[Click to download full resolution via product page](#)

<sup>99m</sup>Tc-MDP localization in the bone matrix.

## Experimental Protocols

Standardized protocols are crucial for reproducible and comparable results in clinical imaging.

### <sup>99m</sup>Tc-MDP Bone Scintigraphy Protocol

Patient Preparation:

- No specific dietary preparation is required.[11]
- Patients are encouraged to be well-hydrated.[10][12]

- Patients should void immediately before imaging to minimize bladder activity.[11][12]
- Metal objects in the field of view should be removed.[13]

#### Radiopharmaceutical Administration:

- Radiotracer: 99mTc-MDP.
- Adult Dose: 740 - 925 MBq (20 - 25 mCi) administered intravenously.[10]
- Pediatric Dose: 0.25 mCi/kg, with a minimum of 1.0 mCi for children under 40kg.[11]

#### Imaging Acquisition:

- Uptake Period: Imaging is typically performed 2 to 4 hours after injection to allow for clearance from soft tissues.[12]
- Phases: A three-phase bone scan (flow, blood pool, and delayed phases) may be performed for specific indications. The delayed phase is the standard for metastatic surveys.[12]
- Imaging: Whole-body planar images (anterior and posterior) are acquired. SPECT or SPECT/CT may be used for better localization of abnormalities.[12]

## 18F-FDG PET/CT Protocol

#### Patient Preparation:

- Fasting: Patients should fast for at least 4-6 hours prior to the scan to reduce blood glucose and insulin levels.[14]
- Blood Glucose: Blood glucose levels should ideally be below 150-200 mg/dL before 18F-FDG injection.[14][15]
- Rest: Patients should rest in a quiet, warm room during the uptake period to minimize physiological muscle uptake of the tracer.[5]
- Hydration: Oral hydration with water is encouraged.[14]

#### Radiopharmaceutical Administration:

- Radiotracer: 18F-FDG.
- Dose: Dose is often weight-based, with typical adult doses calculated to achieve adequate image quality.[\[15\]](#)

#### Imaging Acquisition:

- Uptake Period: Imaging is typically performed 60 to 90 minutes after 18F-FDG injection.[\[14\]](#)
- Imaging Range: For oncology, imaging is usually performed from the skull base to the mid-thigh.[\[16\]](#)
- CT Component: A low-dose CT scan is performed for attenuation correction and anatomical localization. A diagnostic-quality CT with intravenous contrast may also be acquired.[\[16\]](#)
- PET Acquisition: Emission images are acquired for 2-5 minutes per bed position.[\[14\]](#)

## Experimental Workflow Comparison

The workflows for 99mTc-MDP and 18F-FDG PET/CT scans have distinct steps and timelines.



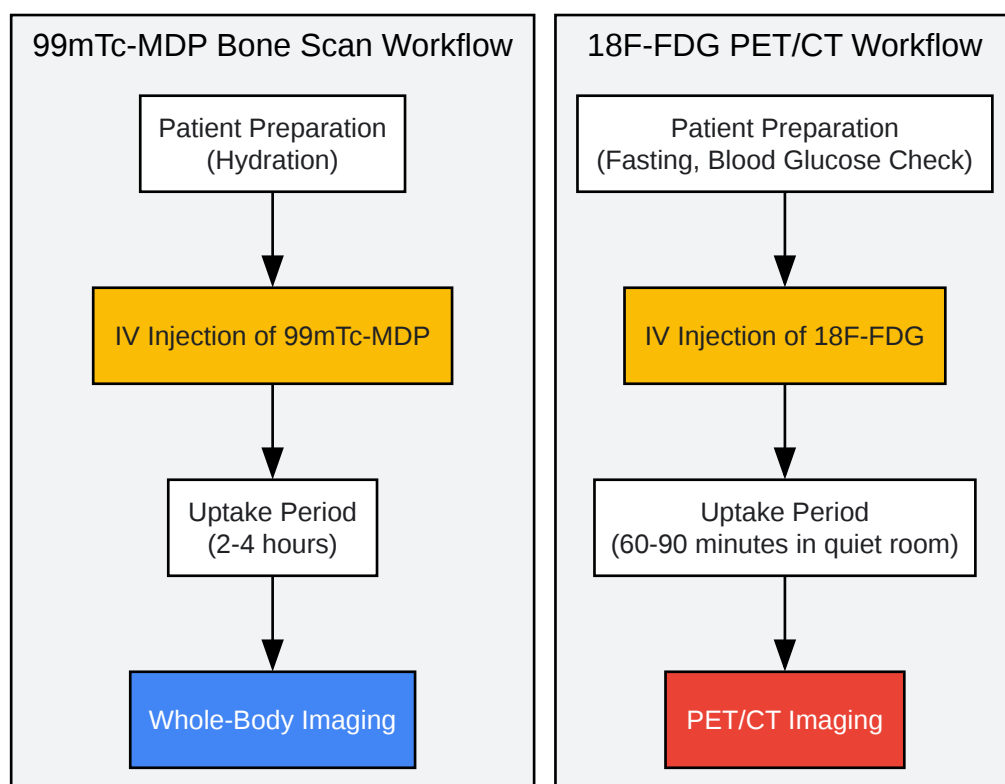

[Click to download full resolution via product page](#)

Comparison of procedural workflows.

## Conclusion

18F-FDG PET/CT generally offers superior sensitivity for the detection of skeletal malignancies compared to 99mTc-MDP bone scintigraphy. Its ability to visualize metabolic activity allows for the early detection of metastases and can provide valuable information on the extent of the disease, including extra-skeletal involvement. However, 99mTc-MDP bone scintigraphy remains a widely available and cost-effective tool, particularly for monitoring blastic metastases. The choice of imaging modality should be guided by the specific clinical question, tumor histology, and available resources. This guide provides the foundational data and protocols to aid researchers and clinicians in making informed decisions for the management of skeletal malignancies.

**Need Custom Synthesis?**

BenchChem offers custom synthesis for rare earth carbides and specific isotopic labeling.

Email: [info@benchchem.com](mailto:info@benchchem.com) or [Request Quote Online](#).

## References

- 1. Comparison of 18F-FDG PET/CT scan and 99mTc-MDP bone scintigraphy in detecting bone metastasis in head and neck tumors - PubMed [pubmed.ncbi.nlm.nih.gov]
- 2. Comparison of diagnostic ability between (99m)Tc-MDP bone scan and (18)F-FDG PET/CT for bone metastasis in patients with small cell lung cancer - PubMed [pubmed.ncbi.nlm.nih.gov]
- 3. Comparison of (18)F-FDG-PET/CT with (99m)Tc-MDP bone scintigraphy for the detection of bone metastases in cancer patients - PubMed [pubmed.ncbi.nlm.nih.gov]
- 4. [ascopubs.org](http://ascopubs.org) [ascopubs.org]
- 5. [richtlijnendatabase.nl](http://richtlijnendatabase.nl) [richtlijnendatabase.nl]
- 6. FDG uptake in cancer: a continuing debate [thno.org]
- 7. Imaging of Tumour Metabolism: 18-FDG PET | Radiology Key [radiologykey.com]
- 8. Fludeoxyglucose (18F) - StatPearls - NCBI Bookshelf [ncbi.nlm.nih.gov]
- 9. Bone Scan - StatPearls - NCBI Bookshelf [ncbi.nlm.nih.gov]
- 10. [radiopaedia.org](http://radiopaedia.org) [radiopaedia.org]
- 11. [radiology.wisc.edu](http://radiology.wisc.edu) [radiology.wisc.edu]
- 12. [tech.snmjournals.org](http://tech.snmjournals.org) [tech.snmjournals.org]
- 13. [radiology.unm.edu](http://radiology.unm.edu) [radiology.unm.edu]
- 14. [jnm.snmjournals.org](http://jnm.snmjournals.org) [jnm.snmjournals.org]
- 15. FDG PET/CT: EANM procedure guidelines for tumour imaging: version 2.0 - PMC [pmc.ncbi.nlm.nih.gov]
- 16. [researchgate.net](http://researchgate.net) [researchgate.net]
- To cite this document: BenchChem. [A Comparative Guide: 99mTc-MDP vs. 18F-FDG PET/CT in Skeletal Malignancy]. BenchChem, [2025]. [Online PDF]. Available at: [https://www.benchchem.com/product/b1257127#comparison-of-99mtc-mdp-and-18f-fdg-pet-ct-in-skeletal-malignancy]



**Disclaimer & Data Validity:**

The information provided in this document is for Research Use Only (RUO) and is strictly not intended for diagnostic or therapeutic procedures. While BenchChem strives to provide accurate protocols, we make no warranties, express or implied, regarding the fitness of this product for every specific experimental setup.

**Technical Support:** The protocols provided are for reference purposes. Unsure if this reagent suits your experiment? [[Contact our Ph.D. Support Team for a compatibility check](#)]

**Need Industrial/Bulk Grade?** [Request Custom Synthesis Quote](#)

## BenchChem

Our mission is to be the trusted global source of essential and advanced chemicals, empowering scientists and researchers to drive progress in science and industry.

### Contact

Address: 3281 E Guasti Rd

Ontario, CA 91761, United States

Phone: (601) 213-4426

Email: [info@benchchem.com](mailto:info@benchchem.com)