

Correction methods for physiological uptake in Fluorocholine PET

Author: BenchChem Technical Support Team. **Date:** December 2025

Compound of Interest

Compound Name: Fluorocholine chloride

Cat. No.: B1215755

[Get Quote](#)

Fluorocholine PET Technical Support Center

This technical support center provides troubleshooting guides and frequently asked questions (FAQs) to help researchers, scientists, and drug development professionals address challenges related to physiological uptake in Fluorocholine (FCH) PET experiments.

Frequently Asked Questions (FAQs) & Troubleshooting Guides

General Issues & High Background Signal

Question 1: We are observing high background signal across our FCH PET images, making it difficult to identify the target lesion. What are the common causes and how can we reduce it?

Answer:

High background signal in FCH PET can stem from several factors. Understanding the normal biodistribution of FCH is key to differentiating physiological uptake from pathological findings.

Common Causes of High Background:

- **Normal Physiological Uptake:** FCH is naturally taken up by several organs. Physiological uptake is typically observed in the kidneys, liver, salivary glands, and pancreas. Weaker uptake can also be seen in the spleen, bone marrow, and muscles.

- **Patient Preparation:** Inadequate patient preparation can contribute to altered biodistribution.
- **Tracer Administration and Timing:** Issues with the radiotracer injection or improper uptake timing can affect image quality.

Troubleshooting Steps:

- **Review Patient Preparation Protocols:**
 - **Fasting:** While one study found that fasting for 6 hours did not significantly affect FCH uptake in the gastrointestinal tract, it is often recommended to ensure standardized conditions. A minimum of 4 hours of fasting is a common practice.
 - **Hydration:** Encourage slow hydration with normal saline for the patient between the injection and the scan acquisition. This can help facilitate the clearance of the tracer.
- **Optimize Imaging Protocol:**
 - **Uptake Time:** Consider dual-time-point imaging. Early acquisition (e.g., 5 minutes post-injection) and delayed acquisition (e.g., 60 minutes post-injection) can help differentiate between physiological and pathological uptake. Lesion-to-background contrast may improve on delayed images.
 - **Image Reconstruction:** Employ appropriate image reconstruction algorithms. Some advanced reconstruction techniques can help correct for physiological background signals, such as intense bladder activity.
- **Correlate with Anatomical Imaging:** Always correlate PET findings with co-registered CT or MRI scans to distinguish physiological uptake in normal structures from true pathological signals.

Urinary System: Bladder Uptake

Question 2: The high signal from the bladder is obscuring the pelvic region in our FCH PET scans. What methods can be used to reduce this interference?

Answer:

Urinary excretion of FCH leads to high activity in the bladder, which can be a significant challenge for imaging pelvic structures like the prostate. While many correction strategies have been developed for 18F-FDG, the principles can be adapted for FCH PET.

Correction & Mitigation Strategies:

- Patient Hydration and Voiding:
 - Ensure the patient is well-hydrated before and after the FCH injection.
 - Instruct the patient to void immediately before the PET scan to minimize the amount of radioactive urine in the bladder.
- Diuretics (Use with Caution):
 - The use of diuretics like furosemide, combined with hyperhydration, has been shown to effectively reduce bladder activity for 18F-FDG PET. This approach could be tested and validated for FCH PET.
 - Experimental Protocol: A potential protocol, adapted from 18F-FDG studies, could involve subcutaneous saline boluses and an intraperitoneal or intravenous dose of furosemide prior to image acquisition.
- Image Reconstruction-Based Correction:
 - Advanced image reconstruction algorithms can model and subtract the contribution of bladder activity from the final image. This method has been explored in simulation studies for FCH PET and can reduce the impact of bladder uptake on the quantification of nearby lesions.

Experimental Protocol: Hydration and Diuresis for Reducing Bladder Signal (Adapted from 18F-FDG Studies)

This protocol is based on methods proven effective for 18F-FDG and may require optimization for FCH.

- Subject Preparation:

- Fast the subject for a minimum of 4 hours.
- Provide access to water to ensure adequate hydration.
- Hydration and Furosemide Administration:
 - 45 minutes before PET acquisition: Administer a subcutaneous (SC) saline bolus.
 - 25 minutes before PET acquisition: Administer a second SC saline bolus along with a dose of furosemide (e.g., 3.5-7 mg/kg for small animal models).
- FCH Injection and Uptake:
 - Administer FCH intravenously at the appropriate time point within this hydration schedule, allowing for the desired tracer uptake period.
- Pre-Scan Voiding:
 - Immediately before placing the subject in the scanner, encourage or facilitate complete bladder voiding.
- Image Acquisition:
 - Proceed with the standard PET/CT acquisition protocol.

Workflow for Bladder Signal Reduction



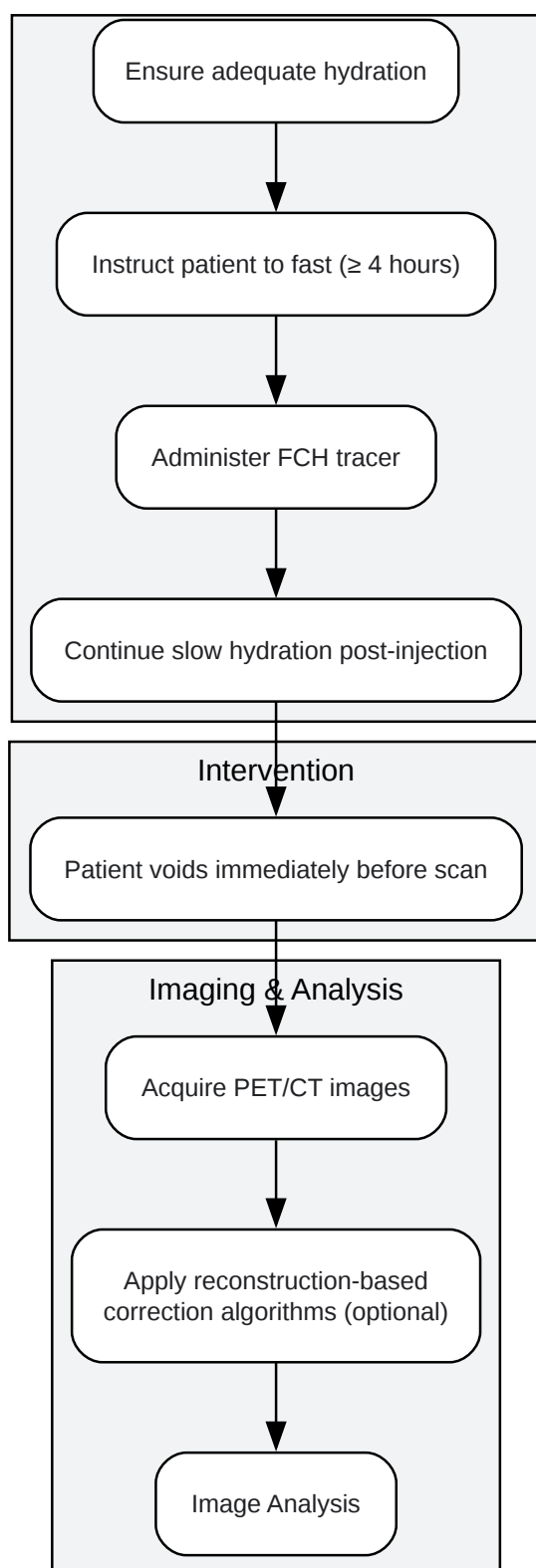

[Click to download full resolution via product page](#)

Caption: Workflow for minimizing bladder-related artifacts.

Head and Neck: Salivary & Lacrimal Gland Uptake

Question 3: We consistently see very high FCH uptake in the salivary and lacrimal glands. Is this normal, and can it be corrected?

Answer:

Yes, intense FCH uptake in the salivary (parotid, submandibular) and lacrimal glands is a normal and expected physiological finding. It does not typically require a "correction" in the sense of elimination, but rather careful interpretation to avoid mischaracterizing it as a pathological process.

Management and Interpretation:

- **Acknowledge as Physiological:** The primary step is to recognize this uptake as a normal part of FCH biodistribution. The intensity can be symmetrical and high.
- **Anatomical Correlation:** Use the co-registered CT or MRI to confirm that the high uptake corresponds anatomically to the salivary or lacrimal glands.
- **Differentiating from Malignancy:** While physiological uptake is common, malignancies can also occur in these glands. Malignant lesions may present with different uptake patterns or morphologies on CT/MRI compared to the diffuse uptake seen in normal glandular tissue. Other tracers, like 4'-[methyl-¹¹C]-thiothymidine (4DST), may offer better differentiation between benign and malignant salivary gland tumors than FCH or FDG.
- **No Standard Correction Protocol:** Currently, there are no established protocols to pharmacologically block or significantly reduce this physiological FCH uptake without potentially altering pathological uptake. Management relies on accurate image interpretation.

Logical Diagram for Salivary Gland Uptake Interpretation

- To cite this document: BenchChem. [Correction methods for physiological uptake in Fluorocholine PET]. BenchChem, [2025]. [Online PDF]. Available at: [\[https://www.benchchem.com/product/b1215755#correction-methods-for-physiological-uptake-in-fluorocholine-pet\]](https://www.benchchem.com/product/b1215755#correction-methods-for-physiological-uptake-in-fluorocholine-pet)

Disclaimer & Data Validity:

The information provided in this document is for Research Use Only (RUO) and is strictly not intended for diagnostic or therapeutic procedures. While BenchChem strives to provide accurate protocols, we make no warranties, express or implied, regarding the fitness of this product for every specific experimental setup.

Technical Support: The protocols provided are for reference purposes. Unsure if this reagent suits your experiment? [[Contact our Ph.D. Support Team for a compatibility check](#)]

Need Industrial/Bulk Grade? [Request Custom Synthesis Quote](#)

BenchChem

Our mission is to be the trusted global source of essential and advanced chemicals, empowering scientists and researchers to drive progress in science and industry.

Contact

Address: 3281 E Guasti Rd

Ontario, CA 91761, United States

Phone: (601) 213-4426

Email: info@benchchem.com