

# Technical Support Center: Interpreting Post-Treatment 18F-FDG PET/CT Scans

**Author:** BenchChem Technical Support Team. **Date:** December 2025

## Compound of Interest

Compound Name: Fluorodeoxyglucose F 18

Cat. No.: B1208095

[Get Quote](#)

This guide provides troubleshooting advice and frequently asked questions (FAQs) to help researchers, scientists, and drug development professionals navigate the complexities of 18F-FDG PET/CT interpretation in a post-treatment setting. Understanding these pitfalls is crucial for accurate response assessment and clinical decision-making.

## Section 1: Frequently Asked Questions (FAQs)

Q1: Why is 18F-FDG uptake not specific to malignant tissue?

A1: 18F-FDG is a glucose analog, and its uptake reflects the rate of glucose metabolism within cells.<sup>[1][2][3]</sup> While many malignant tumors exhibit high glucose metabolism (the Warburg effect), other non-malignant processes also involve metabolically active cells that readily take up FDG.<sup>[1][2][3]</sup> These include inflammatory cells (such as neutrophils and activated macrophages), infectious processes, and normal physiological activity in certain tissues.<sup>[4][5]</sup> <sup>[6]</sup> This lack of specificity is a primary source of potential misinterpretation in oncologic PET/CT imaging.<sup>[1][7]</sup>

Q2: What are the most common causes of false-positive FDG PET/CT results after cancer therapy?

A2: False-positive findings are frequently caused by treatment-induced inflammation, infection, and physiological uptake.<sup>[6][8][9]</sup>

- **Therapy-Induced Inflammation:** Surgery, radiation therapy, and chemotherapy can all induce an inflammatory response in the treated area, leading to increased FDG uptake that can mimic residual or recurrent disease.[4][8][9]
- **Infection:** Patients undergoing chemotherapy may have suppressed bone marrow, increasing their susceptibility to infections.[4][10] Infectious sites contain activated inflammatory cells that are FDG-avid and can be mistaken for malignancy.[4][5]
- **Post-Surgical Changes:** The healing process after surgery involves inflammation and granulation tissue formation, which can cause intense FDG uptake, especially in the first 4-6 weeks.[9]
- **Physiological Uptake:** Normal metabolic activity in tissues like brown fat, muscles, the thymus, and the gastrointestinal tract can cause FDG accumulation.[6][11][12]

Q3: What factors can lead to false-negative FDG PET/CT results in a post-treatment scan?

A3: False-negative results, where cancer is present but not detected, can occur for several reasons:

- **Small Tumor Size:** PET scanners have a limited spatial resolution and may not detect tumors or metastatic lesions smaller than 7-10 mm.[3][13]
- **Low-Grade or Well-Differentiated Tumors:** Some cancers, such as well-differentiated neuroendocrine tumors, prostate cancer, and certain types of adenocarcinoma (e.g., mucinous), have inherently low glucose metabolism and thus show little to no FDG uptake.[6][14][15]
- **Recent Therapy:** Radiation-induced vascular damage can temporarily prevent the delivery of the radiotracer to viable tumor cells, causing a false-negative result if the scan is performed too soon after treatment.[8]
- **Hyperglycemia:** High blood glucose levels can competitively inhibit the uptake of FDG by tumor cells, leading to an underestimation of metabolic activity.[11][14]

Q4: What is the optimal timing for performing an FDG PET/CT scan after different types of cancer therapy?

A4: The timing of the post-treatment scan is critical to minimize misinterpretation from therapy-induced inflammation. Performing scans too early is a common pitfall.[8] It is advisable to wait at least 6 weeks after surgery or the completion of radiotherapy before performing a staging PET/CT.[10] For radiation therapy, waiting up to 3 months is often recommended to allow inflammatory changes to subside.[8]

Q5: How do targeted therapies and immunotherapies uniquely affect FDG PET/CT interpretation?

A5: These newer therapies introduce unique challenges.

- Targeted Therapies: Agents like tyrosine kinase inhibitors (TKIs) can cause a rapid decrease in tumor FDG uptake, often preceding any change in tumor size.[16][17] This makes FDG PET a powerful tool for early response assessment.[16]
- Immunotherapies: Immune checkpoint inhibitors can trigger a significant inflammatory response within the tumor as immune cells infiltrate it. This can lead to a temporary increase in tumor size and/or FDG uptake, a phenomenon known as "pseudoprogression." [18] Differentiating this from true disease progression is a major challenge and may require follow-up imaging.[18] An early "metabolic flare" of increased FDG uptake one week after starting therapy may actually predict a positive treatment response.[19]

## Section 2: Troubleshooting Guides

This section addresses specific scenarios encountered during the interpretation of post-treatment 18F-FDG PET/CT scans.

Scenario 1: Increased FDG uptake is observed within the radiation field.

- Problem: It is unclear whether the uptake represents tumor recurrence or radiation-induced inflammation (e.g., radiation pneumonitis or esophagitis).[4][9]
- Troubleshooting Steps:
  - Evaluate Timing: Scans performed within 3 months of completing radiation therapy are highly susceptible to false positives from inflammation.[8] Radiation-induced inflammation can persist for up to a year.[4]

- Assess Uptake Pattern: Radiation-induced inflammation typically presents as a low-grade, diffuse, and symmetrical FDG uptake that is confined to the radiation port.[8] In contrast, tumor recurrence usually appears as a more focal, intense, and often nodular uptake.[20]
- Correlate with CT: Examine the corresponding CT images for signs of inflammation, such as ground-glass opacities, consolidation, or tissue thickening, versus a discrete mass lesion suggestive of recurrence.[4][8]
- Follow-up Imaging: If ambiguity remains, a follow-up scan in several weeks can be informative. Inflammatory uptake tends to decrease over time, while malignant uptake will likely persist or increase.[8]

Scenario 2: A new FDG-avid lesion appears in a patient on immunotherapy.

- Problem: The new lesion could represent true disease progression or an inflammatory response related to the immunotherapy (an immune-related adverse event or pseudoprogression).[18]
- Troubleshooting Steps:
  - Clinical Correlation: Assess the patient's clinical status. Improvement in overall condition despite the new lesion might suggest pseudoprogression.
  - Review CT Findings: Check the CT component for features that might suggest a benign inflammatory or infectious cause.[18]
  - Consider Biopsy: If the finding will alter clinical management and cannot be resolved with imaging, a biopsy may be necessary for definitive diagnosis.
  - Follow PERCIST/iRECIST Criteria: Utilize specialized response criteria designed for immunotherapy which account for the possibility of pseudoprogression before confirming progressive disease. A follow-up scan is often recommended to confirm that the new lesion is persistent and growing.

## Section 3: Quantitative Data & Response Criteria

Quantitative analysis, primarily using the Standardized Uptake Value (SUV), is a cornerstone of PET interpretation. However, absolute SUV values can be influenced by many technical and biological factors.[13] Therefore, changes in SUV over time are more reliable for treatment response assessment.

Table 1: Common Causes of False-Positive and False-Negative Findings

Finding Type	Cause	Typical Characteristics & Notes
False-Positive	Radiation-Induced Inflammation	Diffuse, low-grade uptake in the radiation field.[8] Typically seen within 3 months of RT but can persist.[8]
Post-Surgical Healing	Intense uptake at the surgical site and regional lymph nodes, especially <6-8 weeks post-op. [9]	
Infection	Can be focal or diffuse; common in immunocompromised patients. [4][5] Patient history is critical.	
Benign Tumors / Lesions	Adenomas, fibroids, and some bone lesions can be FDG-avid. [9]	
Granulomatous Diseases	Sarcoidosis and tuberculosis can cause intense FDG uptake, often in lymph nodes and lungs, mimicking lymphoma or metastatic disease.[9]	
False-Negative	Small Lesions	Lesions <7-10 mm may be below the resolution of the scanner.[3][13]
Low-Grade Malignancies	E.g., Bronchoalveolar carcinoma, mucinous adenocarcinoma, prostate cancer.[6][14]	
Recent Chemotherapy/RT	Therapy can temporarily stun tumors or damage vasculature, reducing FDG uptake.[8][14]	

Hyperglycemia	High blood glucose competes with FDG for cellular uptake. <a href="#">[11]</a> <a href="#">[14]</a>
---------------	--

Table 2: PET Response Criteria in Solid Tumors (PERCIST 1.0)

The PERCIST framework was developed to standardize the assessment of tumor response using FDG PET.[\[21\]](#) It relies on changes in the peak lean body mass-corrected SUV (SULpeak).

Response Category	Criteria
Complete Metabolic Response (CMR)	Complete resolution of FDG uptake in the target lesion to a level below mean liver activity and indistinguishable from background. <a href="#">[21]</a> <a href="#">[22]</a> No new FDG-avid lesions. <a href="#">[21]</a>
Partial Metabolic Response (PMR)	Minimum 30% decrease in the target lesion's SULpeak. <a href="#">[21]</a> Also requires an absolute decrease of at least 0.8 SUL units. <a href="#">[21]</a> <a href="#">[23]</a>
Stable Metabolic Disease (SMD)	Does not qualify for CMR, PMR, or PMD. <a href="#">[21]</a>
Progressive Metabolic Disease (PMD)	>30% increase in SULpeak from baseline, with >0.8 SUL units increase. <a href="#">[21]</a> OR a visible increase in the extent of FDG uptake. <a href="#">[21]</a> OR the appearance of new, FDG-avid lesions typical of cancer. <a href="#">[21]</a>

## Section 4: Experimental Protocols

Protocol: Standardized 18F-FDG PET/CT Imaging for Treatment Response Assessment (PERCIST-based)

To ensure reproducibility and enable reliable quantitative comparisons between scans, a consistent imaging protocol is essential.[\[24\]](#)

- Patient Preparation:

- Fasting: Patients should fast for a minimum of 6 hours prior to FDG injection to reduce physiological glucose levels.
- Blood Glucose Check: Measure blood glucose before FDG injection. If levels are high (e.g., >150-200 mg/dL), the scan should be rescheduled as it can cause false-negative results.[\[14\]](#)
- Avoid Strenuous Activity: Patients should avoid strenuous exercise for 24 hours before the scan to prevent muscular uptake.[\[11\]](#)
- Resting Uptake Period: After FDG injection, the patient must rest in a quiet, warm, and dimly lit room for the uptake period (typically 60-90 minutes) to minimize muscle and brown fat uptake.[\[25\]](#)
- 18F-FDG Administration:
  - Dose Calculation: The injected dose should be based on patient weight.
  - Injection Quality: Care must be taken to avoid extravasation (infiltration) of the tracer at the injection site, as this can lead to artifacts and inaccurate quantification.
- Image Acquisition:
  - Scanner Consistency: Follow-up scans should ideally be performed on the same PET/CT scanner using the same acquisition parameters (e.g., time per bed position) to ensure comparability.[\[13\]](#)
  - Uptake Time Consistency: The time interval between injection and scan acquisition should be kept consistent (within  $\pm 10$  minutes) for serial studies.[\[25\]](#)
  - CT Protocol: A low-dose CT for attenuation correction and anatomical localization is standard. Diagnostic contrast-enhanced CT can be performed but may introduce artifacts if not properly managed.
- Image Analysis and Quantification:
  - Use SULpeak: PERCIST recommends using SUL (SUV corrected for lean body mass) and measuring the peak value (SULpeak) within a small, fixed-size region of interest, as it

is more reproducible than SUVmax.[24]

- Liver Reference: The mean SUL of a 3 cm diameter spherical volume of interest in the normal right lobe of the liver is used as a reference for defining background activity and identifying measurable lesions.[22][24]
- Target Lesion Selection: At baseline, up to five of the most FDG-avid measurable lesions (max two per organ) are selected as target lesions.[23] On follow-up, the hottest lesion at that time point is used for comparison, even if it was not the hottest at baseline.[22]

## Section 5: Mandatory Visualizations

Diagram 1: Troubleshooting Workflow for Post-Treatment FDG Uptake



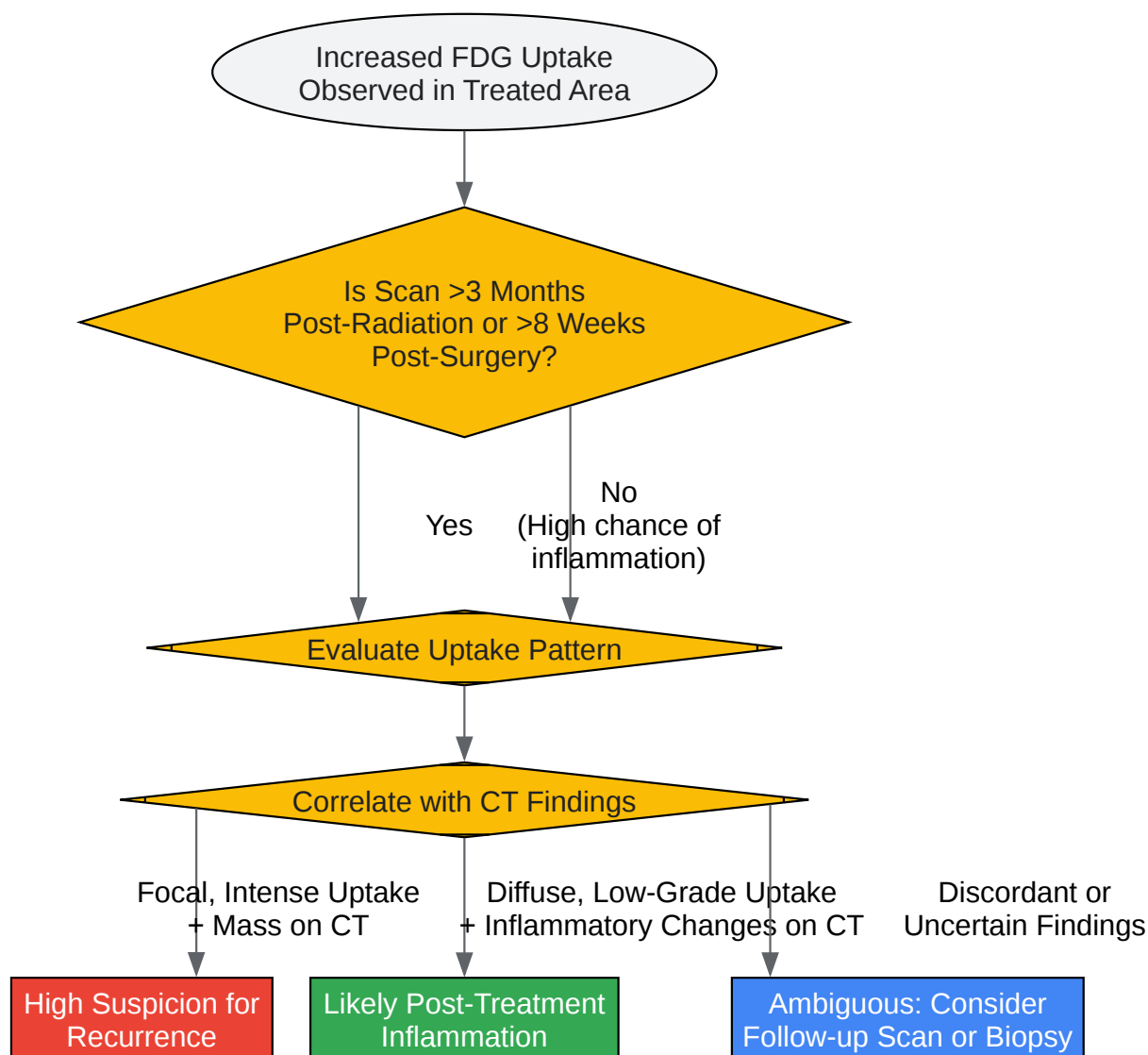

[Click to download full resolution via product page](#)

Caption: Workflow for differentiating tumor recurrence from post-treatment inflammation.

Diagram 2: PERCIST 1.0 Response Assessment Logic



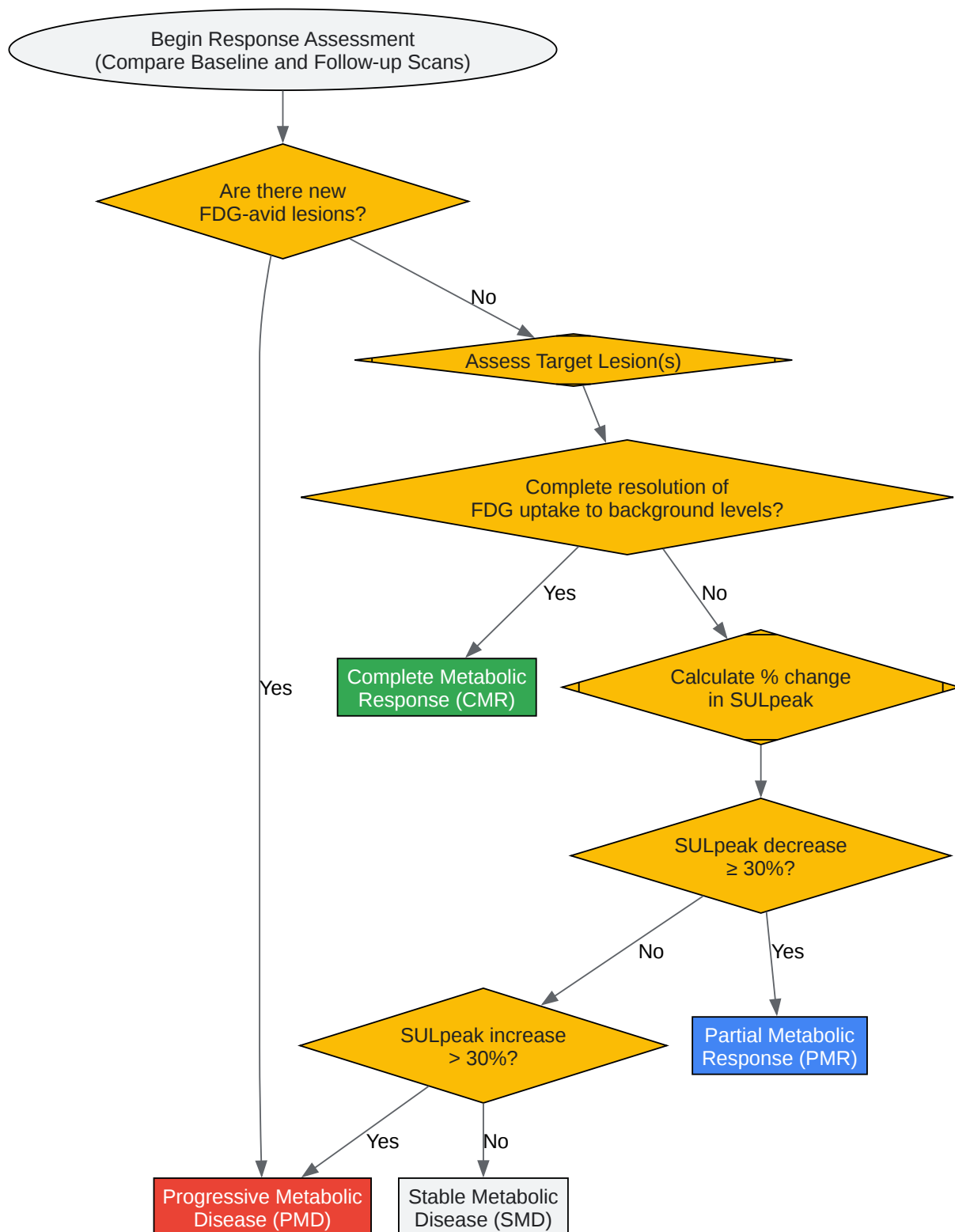

[Click to download full resolution via product page](#)

Caption: Logical flow for classifying tumor response using PERCIST 1.0 criteria.

**Need Custom Synthesis?**

BenchChem offers custom synthesis for rare earth carbides and specific isotopic labeling.

Email: [info@benchchem.com](mailto:info@benchchem.com) or [Request Quote Online](#).

## References

- 1. 18F-FDG PET/CT Imaging: Normal Variants, Pitfalls, and Artifacts Musculoskeletal, Infection, and Inflammation - PMC [pmc.ncbi.nlm.nih.gov]
- 2. Frontiers | 18F-FDG PET/CT Imaging: Normal Variants, Pitfalls, and Artifacts Musculoskeletal, Infection, and Inflammation [frontiersin.org]
- 3. Cancer With Negative PET Scan: Understanding False Negatives in Imaging - Liv Hospital [int.livhospital.com]
- 4. Causes and imaging features of false positives and false negatives on 18F-PET/CT in oncologic imaging | springermedizin.de [springermedizin.de]
- 5. The impact of infection and inflammation in oncologic 18F-FDG PET/CT imaging - PMC [pmc.ncbi.nlm.nih.gov]
- 6. jnm.snmjournals.org [jnm.snmjournals.org]
- 7. auntminnieeurope.com [auntminnieeurope.com]
- 8. Post-treatment appearances, pitfalls, and patterns of failure in head and neck cancer on FDG PET/CT imaging - PMC [pmc.ncbi.nlm.nih.gov]
- 9. PET Scan False Positive Cancer: Causes and How to Avoid Misdiagnosis - Liv Hospital [int.livhospital.com]
- 10. pharmaceuticalintelligence.com [pharmaceuticalintelligence.com]
- 11. Normal Variants and Pitfalls of 18F-FDG PET/CT Imaging in Pediatric Oncology - PMC [pmc.ncbi.nlm.nih.gov]
- 12. jnm.snmjournals.org [jnm.snmjournals.org]
- 13. radiopaedia.org [radiopaedia.org]
- 14. BiblioMed.org - Fulltext article Viewer [bibliomed.org]
- 15. Frontiers | F-18 FDG PET/CT Imaging in Normal Variants, Pitfalls and Artifacts in the Abdomen and Pelvis [frontiersin.org]

- 16. Role of FDG PET/CT in assessing response to targeted therapy in metastatic lung cancers: Morphological versus metabolic criteria - PMC [pmc.ncbi.nlm.nih.gov]
- 17. PET imaging for Treatment Response in Cancer - PMC [pmc.ncbi.nlm.nih.gov]
- 18. Immunotherapy-related adverse effects on 18F-FDG PET/CT imaging - PMC [pmc.ncbi.nlm.nih.gov]
- 19. aacrjournals.org [aacrjournals.org]
- 20. Neuro-Oncology Practice Clinical Debate: FDG PET to differentiate glioblastoma recurrence from treatment-related changes - PMC [pmc.ncbi.nlm.nih.gov]
- 21. PET response criteria in solid tumors - Wikipedia [en.wikipedia.org]
- 22. Practical PERCIST: A Simplified Guide to PET Response Criteria in Solid Tumors 1.0 - PMC [pmc.ncbi.nlm.nih.gov]
- 23. Evaluating tumor response with FDG PET: updates on PERCIST, comparison with EORTC criteria and clues to future developments - PMC [pmc.ncbi.nlm.nih.gov]
- 24. jnm.snmjournals.org [jnm.snmjournals.org]
- 25. cme.lww.com [cme.lww.com]
- To cite this document: BenchChem. [Technical Support Center: Interpreting Post-Treatment 18F-FDG PET/CT Scans]. BenchChem, [2025]. [Online PDF]. Available at: [https://www.benchchem.com/product/b1208095#pitfalls-of-18f-fdg-interpretation-in-post-treatment-scans]

---

### Disclaimer & Data Validity:

The information provided in this document is for Research Use Only (RUO) and is strictly not intended for diagnostic or therapeutic procedures. While BenchChem strives to provide accurate protocols, we make no warranties, express or implied, regarding the fitness of this product for every specific experimental setup.

**Technical Support:** The protocols provided are for reference purposes. Unsure if this reagent suits your experiment? [[Contact our Ph.D. Support Team for a compatibility check](#)]

**Need Industrial/Bulk Grade?** [Request Custom Synthesis Quote](#)

# BenchChem

Our mission is to be the trusted global source of essential and advanced chemicals, empowering scientists and researchers to drive progress in science and industry.

## Contact

Address: 3281 E Guasti Rd

Ontario, CA 91761, United States

Phone: (601) 213-4426

Email: [info@benchchem.com](mailto:info@benchchem.com)