

# Application Notes and Protocols for Studying Cerebral Blood Flow Reserves Using HIPDM

**Author:** BenchChem Technical Support Team. **Date:** December 2025

## Compound of Interest

Compound Name: *Hipdm*

Cat. No.: *B1205660*

[Get Quote](#)

For Researchers, Scientists, and Drug Development Professionals

## Introduction

These application notes provide a comprehensive overview and detailed protocols for utilizing N,N,N'-trimethyl-N'-(2-hydroxy-3-methyl-5-[<sup>123</sup>I]iodobenzyl)-1,3-propanediamine (**HIPDM**), a radiolabeled tracer, in conjunction with Single Photon Emission Computed Tomography (SPECT) to assess cerebral blood flow (CBF) and cerebrovascular reserve (CVR). The evaluation of CVR is a critical tool in the diagnosis and management of patients with chronic cerebrovascular occlusive diseases, providing crucial information on the hemodynamic status of the brain.[1][2][3]

**HIPDM**, also known as <sup>123</sup>I-IMP, is a diffusible indicator with a high extraction fraction (85%-90%) and stable retention in the brain for over two hours, making it a suitable tracer for SPECT imaging.[4] The distribution of **HIPDM** in the brain is proportional to regional cerebral blood flow (rCBF).[4] By challenging the cerebrovascular system with a vasodilatory agent such as acetazolamide, it is possible to unmask areas of compromised blood flow and assess the brain's ability to compensate for reduced perfusion pressure.[2][5][6]

## Principle of the Method

The fundamental principle behind using **HIPDM** SPECT to study cerebrovascular reserve lies in comparing regional cerebral blood flow at a baseline resting state with the blood flow after a vasodilatory challenge. Acetazolamide, a carbonic anhydrase inhibitor, is commonly used for

this purpose.[1][2] It induces cerebral vasodilation by increasing the partial pressure of carbon dioxide (pCO<sub>2</sub>) in the blood, leading to an increase in CBF in healthy brain tissue.[6][7] In regions with compromised vascular reserve due to underlying disease, the blood vessels are already maximally or near-maximally dilated at rest to maintain adequate perfusion. Consequently, the administration of acetazolamide results in a blunted or absent increase in blood flow in these areas.[2]

The workflow for assessing cerebrovascular reserve using **HIPDM SPECT** typically involves two scans: a baseline scan to measure resting CBF and a post-acetazolamide scan to measure CBF under vasodilatory stress. These can be performed on separate days (2-day protocol) or on the same day using a split-dose technique (1-day protocol).[8]

## Key Experimental Protocols

### Patient Preparation

- **Informed Consent:** Obtain informed consent from the patient after explaining the procedure, including the use of a radioactive tracer and the potential side effects of acetazolamide.
- **Medication Review:** Review the patient's current medications. Certain medications may interfere with the study and may need to be withheld, as determined by the supervising physician.
- **Dietary Restrictions:** Typically, no special dietary preparations are required. Patients may eat and take their regular medications unless otherwise instructed.[8]
- **Environment:** For at least 20 minutes prior to and during the radiotracer injection, the patient should rest in a quiet, dimly lit room to minimize cortical activation that could alter cerebral blood flow. The patient should be instructed not to speak or read during this period.[9]
- **IV Access:** Establish intravenous access for the administration of the radiotracer and acetazolamide.[8]

## Two-Day HIPDM SPECT Protocol for Cerebrovascular Reserve

This protocol involves performing the baseline and acetazolamide challenge studies on separate days, which is often preferred to avoid any residual activity from the first injection influencing the second scan.[1]

#### Day 1: Acetazolamide Challenge Study

- Patient Preparation: Prepare the patient as described above.
- Baseline Vitals: Record baseline heart rate and blood pressure.[8]
- Acetazolamide Administration: Administer 1000 mg of acetazolamide intravenously, typically infused slowly over 10 minutes.[8]
- Monitoring: Continue to monitor the patient's vital signs.
- **HIPDM** Injection: 15-20 minutes after the completion of the acetazolamide infusion, administer the recommended dose of <sup>123</sup>I-**HIPDM** intravenously.[8]
- Uptake Period: Allow for a 30-minute uptake period in a quiet, dimly lit environment.[8]
- SPECT Imaging: Acquire SPECT images of the brain. The acquisition should typically be completed within 4 hours of injection.

#### Day 2: Baseline Study

- Patient Preparation: Prepare the patient as described above.
- **HIPDM** Injection: Administer the same dose of <sup>123</sup>I-**HIPDM** as on Day 1 intravenously.[8]
- Uptake Period: Allow for a 30-minute uptake period under the same controlled conditions as the challenge study.[8]
- SPECT Imaging: Acquire SPECT images of the brain using the same imaging parameters as the challenge study.

## One-Day HIPDM SPECT Protocol for Cerebrovascular Reserve

This protocol allows for both baseline and challenge studies to be performed on the same day, which can be more convenient for the patient. It requires a split-dose technique where the second dose of the radiotracer is at least twice the amount of the first dose.[8]

- Baseline Study:
  - Patient Preparation: Prepare the patient as described above.
  - First **HIPDM** Injection: Administer the initial, lower dose of  $^{123}\text{I}$ -**HIPDM**.
  - Uptake and Imaging: After a 30-minute uptake period, acquire the baseline SPECT images.
- Acetazolamide Challenge Study:
  - Patient Repositioning: Keep the patient in the same quiet, dimly lit environment.
  - Baseline Vitals: Record baseline heart rate and blood pressure.
  - Acetazolamide Administration: Administer 1000 mg of acetazolamide intravenously over 10 minutes.
  - Monitoring: Continue to monitor vital signs.
  - Second **HIPDM** Injection: 15-20 minutes after the acetazolamide infusion, administer the second, higher dose of  $^{123}\text{I}$ -**HIPDM** (at least double the first dose).
  - Uptake and Imaging: After a 30-minute uptake period, acquire the second set of SPECT images.

## SPECT Image Acquisition Parameters

- Scanner: A multi-head (preferably triple-headed) rotating gamma camera is recommended for SPECT imaging.
- Collimator: A low-energy, high-resolution collimator is appropriate for Iodine-123.
- Energy Window: A 15-20% energy window centered at the 159 keV photopeak of Iodine-123.

- Matrix: A 128x128 matrix is typically used.
- Acquisition Mode: Step-and-shoot or continuous rotation.
- Projections: 120-128 projections over 360 degrees.
- Acquisition Time: Approximately 20-30 minutes.

## Data Analysis

- Image Reconstruction: Reconstruct the raw projection data into transverse, sagittal, and coronal slices using filtered back-projection or iterative reconstruction algorithms. Attenuation correction should be applied.
- Image Registration: For two-day protocols, co-register the baseline and post-acetazolamide SPECT images to ensure accurate anatomical alignment.
- Region of Interest (ROI) Analysis:
  - Define ROIs on the SPECT images corresponding to major vascular territories (e.g., middle cerebral artery, anterior cerebral artery, posterior cerebral artery) and other relevant brain regions. This can be done manually or using automated anatomical templates.
  - Calculate the mean counts per pixel within each ROI for both the baseline and post-acetazolamide scans.
- Calculation of Cerebrovascular Reserve (CVR):
  - CVR is calculated as the percentage increase in rCBF from baseline to post-acetazolamide challenge.
  - $CVR (\%) = [ (Post\text{-}Acetazolamide\ rCBF - Baseline\ rCBF) / Baseline\ rCBF ] * 100$
  - A normal response to acetazolamide is typically a 30-60% increase in CBF.[2] An abnormal response is often defined as an increase of less than 10% or an absolute change of less than 10 mL/100 g/min .[2]

## Data Presentation

## Quantitative Cerebral Blood Flow Data

Condition	Patient Group	Brain Region	Mean Cerebral Blood Flow (mL/100g/min)	Reference
Baseline	Healthy Volunteers	Cortical Gray Matter	35.7 ± 5.8	[10]
Baseline	Healthy Volunteers	Cerebellum	37.6 ± 6.1	[10]
Baseline	Healthy Volunteers	Gray Matter	~50 ± 15	[11]
Baseline	Healthy Volunteers	White Matter	22 ± 5	[11]
Post-Acetazolamide	Healthy Volunteers	Cortical Gray Matter	51.7 ± 10.3	[10]
Post-Acetazolamide	Healthy Volunteers	Cerebellum	50.9 ± 10.4	[10]
Baseline	Moyamoya Disease (Angiographically Normal Regions)	-	48 ± 11	[12]
Baseline	Moyamoya Disease (Angiographically Abnormal Regions)	-	49 ± 12	[12]

## Cerebrovascular Reserve Data

Patient Group	Brain Region	Cerebrovascular Reserve (% increase in CBF)	Reference
Healthy Volunteers	Global	30% - 60%	[2]
Healthy Volunteers	Middle Cerebral Artery Territory	48.9 ± 6.8% (at 15 min post-acetazolamide)	[13]
Moyamoya Disease (Angiographically Normal Regions)	-	41 ± 26%	[12]
Moyamoya Disease (Angiographically Abnormal Regions)	-	21 ± 38%	[12]

## Comparison of Tracers for Cerebral Blood Flow Imaging

Tracer	Properties and Observations	Reference
<sup>123</sup> I-HIPDM (IMP)	<p>- High extraction fraction (85-90%) and stable retention in the brain for &gt;2 hours.[4]- Blood flow maps are comparable to those achieved with <sup>99m</sup>Tc-HMPAO.[14]- In a study of demented patients, significantly more lesions were seen with IMP than with <sup>99m</sup>Tc-HMPAO.[15]</p>	[4][14][15]
<sup>99m</sup> Tc-HMPAO	<p>- Lipophilic agent that passively crosses the blood-brain barrier and is trapped within neural tissue.[9]- Shows less contrast between high and low activity regions compared to [<sup>18</sup>F]fluoromethane PET.[16]- Regional distribution differs significantly from <sup>99m</sup>Tc-ECD, with higher uptake in the cerebellum, brainstem, and mediotemporal regions.[17]</p>	[9][16][17]
<sup>99m</sup> Tc-ECD	<p>- Lipophilic agent with trapping in neural tissue.[9]- Regional distribution differs from <sup>99m</sup>Tc-HMPAO, with higher uptake in the occipital, supratemporal/inferior parietal, and parietal cortex.[17]</p>	[9][17]

## Visualizations



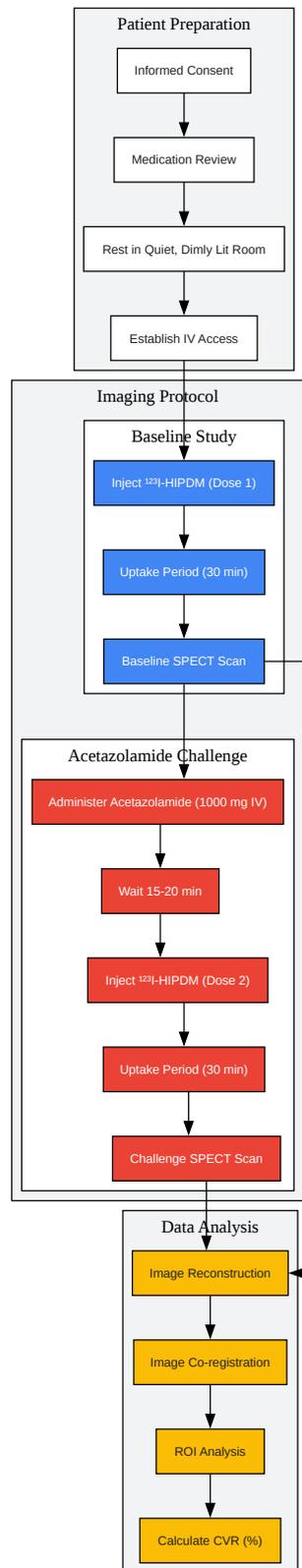

[Click to download full resolution via product page](#)

Caption: Workflow for **HIPDM** SPECT cerebrovascular reserve study.



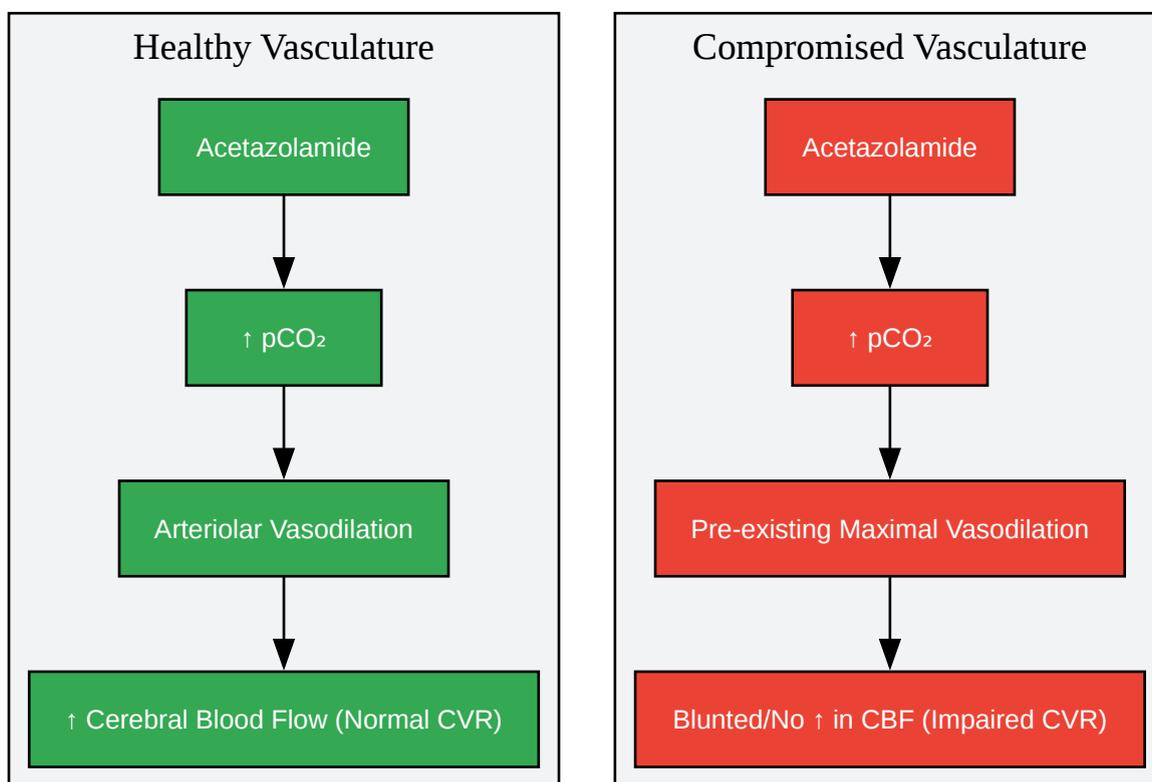

[Click to download full resolution via product page](#)

Caption: Mechanism of acetazolamide in assessing CVR.

### Need Custom Synthesis?

BenchChem offers custom synthesis for rare earth carbides and specific isotopic labeling.

Email: [info@benchchem.com](mailto:info@benchchem.com) or [Request Quote Online](#).

## References

- 1. Quantitative Cerebrovascular Reserve Measured by Acetazolamide-Challenged Dynamic CT Perfusion in Ischemic Adult Moyamoya Disease: Initial Experience with Angiographic Correlation - PMC [[pmc.ncbi.nlm.nih.gov](https://pubmed.ncbi.nlm.nih.gov/)]
- 2. The Acetazolamide Challenge: Techniques and Applications in the Evaluation of Chronic Cerebral Ischemia - PMC [[pmc.ncbi.nlm.nih.gov](https://pubmed.ncbi.nlm.nih.gov/)]

- 3. Parametric Cerebrovascular Reserve Images Using Acetazolamide 99mTc-HMPAO SPECT: A Feasibility Study of Quantitative Assessment - PMC [pmc.ncbi.nlm.nih.gov]
- 4. In vivo quantitation of regional cerebral blood flow in glioma and cerebral infarction: validation of the HIPDM-SPECT method - PMC [pmc.ncbi.nlm.nih.gov]
- 5. Nuclear Medicine Cerebral Perfusion Scan - StatPearls - NCBI Bookshelf [ncbi.nlm.nih.gov]
- 6. mdpi.com [mdpi.com]
- 7. Effect of acetazolamide on cerebral blood flow and cerebral metabolic rate for oxygen - PMC [pmc.ncbi.nlm.nih.gov]
- 8. snmmi.org [snmmi.org]
- 9. RACGP - Cerebral perfusion (SPECT) studies [racgp.org.au]
- 10. Quantitative assessment of rest and acetazolamide CBF using quantitative SPECT reconstruction and sequential administration of 123I-iodoamphetamine: comparison among data acquired at three institutions - PMC [pmc.ncbi.nlm.nih.gov]
- 11. radiopaedia.org [radiopaedia.org]
- 12. Imaging of cerebrovascular reserve and oxygenation in Moyamoya disease - PMC [pmc.ncbi.nlm.nih.gov]
- 13. Changes in cerebral blood flow after acetazolamide: an experimental study comparing near-infrared spectroscopy and SPECT - PMC [pmc.ncbi.nlm.nih.gov]
- 14. Technetium-99m-d, 1-HM-PAO: a new radiopharmaceutical for imaging regional brain perfusion using SPECT--a comparison with iodine-123 HIPDM - PubMed [pubmed.ncbi.nlm.nih.gov]
- 15. A comparison of Tc-99m HM-PAO and I-123 IMP cerebral SPECT images in Alzheimer's disease and multi-infarct dementia - PubMed [pubmed.ncbi.nlm.nih.gov]
- 16. Comparison of [99mTc]HMPAO SPECT with [18F]fluoromethane PET in cerebrovascular disease - PubMed [pubmed.ncbi.nlm.nih.gov]
- 17. Imaging of cerebral blood flow with technetium-99m-HMPAO and technetium-99m-ECD: a comparison - PubMed [pubmed.ncbi.nlm.nih.gov]
- To cite this document: BenchChem. [Application Notes and Protocols for Studying Cerebral Blood Flow Reserves Using HIPDM]. BenchChem, [2025]. [Online PDF]. Available at: [https://www.benchchem.com/product/b1205660#hipdm-as-a-tool-for-studying-cerebral-blood-flow-reserves]

**Disclaimer & Data Validity:**

The information provided in this document is for Research Use Only (RUO) and is strictly not intended for diagnostic or therapeutic procedures. While BenchChem strives to provide accurate protocols, we make no warranties, express or implied, regarding the fitness of this product for every specific experimental setup.

**Technical Support:** The protocols provided are for reference purposes. Unsure if this reagent suits your experiment? [[Contact our Ph.D. Support Team for a compatibility check](#)]

**Need Industrial/Bulk Grade?** [Request Custom Synthesis Quote](#)

## BenchChem

Our mission is to be the trusted global source of essential and advanced chemicals, empowering scientists and researchers to drive progress in science and industry.

### Contact

Address: 3281 E Guasti Rd

Ontario, CA 91761, United States

Phone: (601) 213-4426

Email: [info@benchchem.com](mailto:info@benchchem.com)